Faryal et al



CODEN [USA]: IAJPBB

ISSN: 2349-7750

INDO AMERICAN JOURNAL OF PHARMACEUTICAL SCIENCES

SJIF Impact Factor: 7.187

Available online at: http://www.iajps.com

Research Article

WHAT THE ORTHOPEDIC THERAPIST SHOULD UNDERSTAND ABOUT INTRA-ARTICULAR CORTICOSTEROID INFUSIONS FOR SYMPTOMS IN PATIENTS OF KNEE OSTEOARTHRITIS

¹Dr Faryal, ²Dr. Malik Junaid, ³Dr. Tooba Mahrukh, ⁴Dr Vesta Shahriyar Najmi

¹ B 24947
² 31670-N
³ 110361-p
⁴ 118395-P

Article Received: March 2022	Accepted: April 2022	Published: May 2022

Abstract:

Intra-articular corticosteroid injections were used decades to treat symptomatic arthritis of the knee and are still widely utilized. A steroid infusion is supposed to relieve pain by lowering inflammation within the arthritic knee. There is still significant variation between physicians in the strategy employed to execute the treatment, such as place of injection, the drugs administered, and level of bareness. Steroid infusions are most effective in alleviating arthritic painful symptoms in the short to midterm. The effectiveness of intra-articular conservative treatment, though, differs according to the available research. The freshest medical practice recommendation from US Academy of Orthopedic Doctors does not provide definitive guidelines for intra-articular corticosteroid injections for symptomatic knee osteoarthritis. Whenever utilizing those injections in medical care, providers must be alert of potential risks in addition possible problems.

Keywords: Intra-Articular Corticosteroid Infusions, Orthopedic Therapist, Knee Osteoarthritis.

Corresponding author: Dr.Faryal, B 24947



Please cite this article in press Faryal et al, What The Orthopedic Therapist Should Understand About Intra-Articular Corticosteroid Infusions For Symptoms In Patients Of Knee Osteoarthritis., Indo Am. J. P. Sci, 2022; 09(5).

INTRODUCTION:

Osteoarthritis is the most common leading risk factor impairment, affecting an estimated 54.6 million individuals in Pakistan. The knee is one of the most prevalent sites for this illness one of the most damaging, representing for 84% of the overall impairment load of osteoarthritis. In the current postindustrial age, its incidence has more than doubled. There is no recognized cure for osteoarthritis [1]. Normal therapies, such as intra-articular cortisone injections, are diagnostic in nature. Although the specific process is unknown, intra-articular steroid vaccinations remain hypothesized to function thru lowering inflammation inside joint also synovial membrane [2]. Their usage is indicated for short-term suggestive treatment of osteoarthritis when other conventional approaches have failed. In 2017, Osteoarthritis Research Society International corporation issued an apprise of scientific proof, general agreement suggestions on knee osteoarthritis, recommending intra-articular steroid injections for cases to knee and multi-joint osteoarthritis through or without comorbidities for short-period pain respite. The American Academy of Orthopedic Doctors, on other hand, have been incapable to establish definitive guidelines for usage of intra-articular corticosteroids in people through chronic knee osteoarthritis [3]. The work team discovered a scarcity of high-quality medical studies, with just four placebo comparative trials satisfying their requirements, and the findings yielded contradictory outcomes. The appropriate corticosteroid dosage is determined by the drug's strength and absorption. The steroid quantity and amount of the formulation are determined by practitioner judgement and commercially accessible goods. A typical rule of thumb for medicine use is to utilize the lowest feasible dose to accomplish the intended goal. There is little proof to substantiate utilizing dosages above the manufacturer's guidelines for each component [4]. When injecting an intrahealthcare personnel articular corticosteroid, frequently add a local anesthetic with that as well. Local anesthetics are used for a number of reasons, including giving rapid discomfort respite from intraarticular pathology (ie, analytic besides therapeutic belongings), dissolving steroid formulation, in addition eliminating post-injection flare. If a participant's pain is multifactorial, quick pain medication provided by an intra-articular local anesthetic can assist in determining participant's primary source of discomfort. Long-term, recurrent intra-articular corticosteroid infusions for symptomatic knee osteoarthritis have been proven to be unsuccessful. Clients might be advised that lifetime limit of knee steroid injections is determined by the length of time the medication offers comfort without negative impacts [5].

METHODOLOGY:

Despite the absence of good data, usage of intraarticular topical treatments for treatment of knee osteoarthritis had continued prevalent. There are several corticosteroids accessible for intra-articular injection (Table 1). Nevertheless, medical evidence evaluating the various injectable corticosteroids is few. A comprehensive review was conducted in 2021, and four level I researches have compared four unique corticosteroids were discovered: betamethasone, methylprednisolone, in addition triamcinolone. While not all result metrics established validated, and followup also steroid dosages were not consistent across trials, their analysis indicated triamcinolone to be more beneficial. Triamcinolone hex acetonide may be more effective than more soluble organic compounds due to its poor solubility, that lets for lengthier sustained levels of medicine in joint also synovium also reduced systemic stages. A study of American College of Rheumatology physician respondents noted that 35.8 percent used methylprednisolone acetate, 34.3 percent used triamcinolone hex acetonide, and 22.8 percent utilized triamcinolone acetonide, while the rest was using different forms of steroid for injectable. The maximum prevalent rationale for methylprednisolone acetate (73.8 percent) and triamcinolone acetonide (52.8 percent) usage was "access" or "habit," but triamcinolone hexacetonide (77.4 percent) usage remained because it was "effective" or "longer acting." Regrettably, there is a lack of strong data to support impression that triamcinolone hexacetonide is much additional efficient, and this is reversed through the additional current randomized, double-blind research associating triamcinolone hexacetonide also methylprednisolone acetate doses in knee osteoarthritis that got both treatments extremely efficient at enhancing pain for up to 28 weeks at any and altogether time points (P =0.524). As a result, the optimal steroid is yet unknown. The goal for longer-lasting intraarticular steroid stages combined delayed and less systemic elusion has resulted in novel steroid compositions. One study examined an advanced definition of triamcinolone to a typical instantaneous version in the phase-2, doubleblind, randomized drug study. The outcomes showed that the 40-mg dosage of FX007 offered significantly better pain release than a 45-mg dose of instant-issue triamcinolone at each time point within following injection (P, 0.06). Both subgroups noticed similar and minor adverse effects. The long-lasting local effects of this medicine, together with its low risk profile, point to its potential for future usage. The wide range of

corticosteroid kinds is exacerbated by the wide range of steroid doses. There is a scarcity of clinical evidence on the various doses of each corticosteroid.

RESULTS:

Infusions of corticosteroids into knee are seen to be very pretty secure treatment. According to the Cochrane analysis, steroid infusions into knee have the same number of side effects as placebo (14% and 16%, correspondingly). An allergy to the drug being injection, as well as the presence of an active joint infection, are also contraindications (Table 1). In people with coagulopathies, illnesses around the knee, or knee arthroplasty, an intra-articular knee injection must indeed remain conducted through extreme caution. Local side effects comprise injection site skin pigmentation alterations, skin shrinkage, and persistent injection site discomfort. Once a significant amount of respondent's symptoms remains eased after an intra-articular injection of a local anesthetic mixture, even if only for the few hours, this may remain concluded that the significant section of child's discomfort is caused by an intra-articular source. There are several disadvantages to utilizing local anesthetics in conjunction using corticosteroids. Many laboratory investigations show that corticosteroids also local anesthetics, both alone and in conjunction, can be chondrotoxic. Medical evidence on Chondromyces caused by intra-articular local anesthetic usage remain largely from incessant infusions into glenohumeral joint following shoulder operation, however occurrences affecting knee have been described. This literature review of 169 medical litigation concerning and use of a local anesthetic on articular cartilage discovered 162 (95.6 percent) involving the pain pump infusion of continuous local anesthetic, and bupivacaine, lidocaine, ropivacaine, in addition levobupivacaine everyone had shown some toxicity to cartilage. Negative impacts from local anesthetics combined with both the single intraarticular steroid injection cannot remain medically significant when associated to implantable devices, but now with restricted medical studies and no randomized control trials, suppliers ought to be conscious of chondrotoxic effect seen in laboratory studies. Medical evidence on the possibility of

chondrotoxicity would be examined further in this paper. While mixing steroids with local anesthetics, crystallization or flocculation has been noted in the literature. The phenomena are connected to the solution's pH and particle size. This crystallization's medical and in vivo things are unknown. This could reduce the absorption of local anesthetic or impair the corticosteroid's potency. To limit the likelihood of this event, some clinicians inject the anesthesia independently from the corticosteroid by transferring syringes whereas needle remains in the client. There are several methods for administering an intraarticular knee injection. The usual anterolateral and anteromedial arthroscopic portal sites are common infusion sites (Figure 1). Here remain other peripatellar locations, such as the medial or posterior mid patella and the medial or lateral superior patella (Figure 2). There is no standard injection site, and efficiency scores of true intra-articular administration vs extra-articular infusion have ranged from 57 percent to 94 percent. The peripatellar infusion sites remain conducted through both knees flexed, which has the disadvantage of potentially injuring the patellar cartilage, particularly in mid-patellar sites where needle must pass beneath the patella to enter knee joint. The inferior patellar sites benefit from suprapatellar pouch, which eliminates need for needle to penetrate beneath the patella. The posterior dose sites remain done with both the knee bent, allowing patients to sit. The clinician chooses the injected location, although respondents may remain provided choice of sedentary or lying, and anterior or peripatellar implant site may remain utilized based on the participant's preference. Aspirating fluid prior inserting employing imaging including or ultrasonography or fluoroscopy are two methods for improving correctness of intra-articular knee injections. Aspiration prior to injection is cheapest also quickest method of confirming that needle remains intraarticular; but, once knee has not had the significant effusion, the method can well remain useless and inaccurate. A study showed a strategy that improved the effectiveness of intraarticular knee injection though in absenteeism of effusion in addition without requirement for imaging.

Table 1:

Corticosteroids	Common Dose	Concentration
M acetate	10-40	10 or 40
diacetate	6-12	7
Sodium phosphate	2-4	4 or 8
Betamethasone	20-40	40
hexacetonide	20-80	20, 40, or 80
acetonide	10-20	20

Image 1:

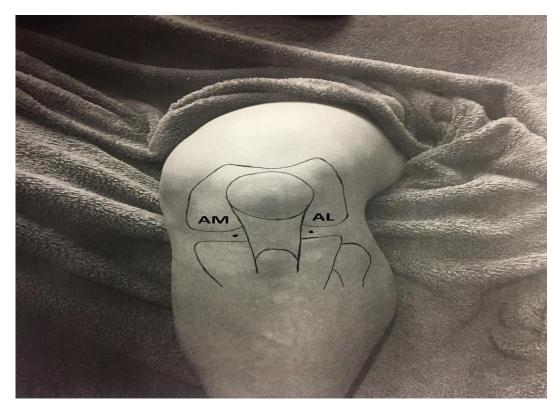

Image 2:

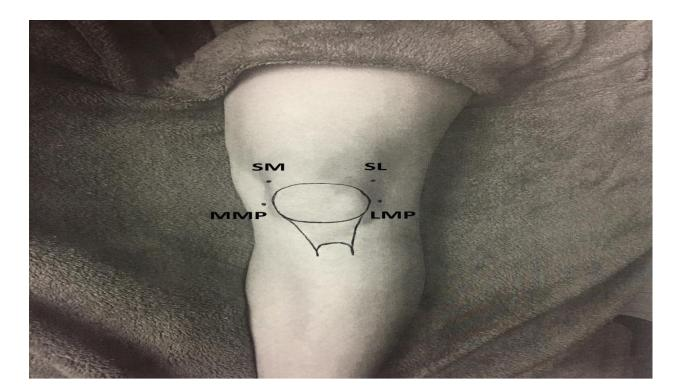

DISCUSSION:

The needle is guided forward towards the lateral epicondyle rather than the femoral notch through an anterolateral portal through knee in full flexion. The lateral compartment capacity is higher without femoral roll back happening in high extension in addition tibia internally rotating, allowing for 96.2 percent accuracy (P = 0.001). Ultrasonography assistance is one of imaging methods utilized for intraarticular knee injections because it uses nonionizing irradiation, is inexpensive, and is simple to employ in an OPD [6]. The study of ultrasound-guided knee injection trials found that ultrasonography was more accurate than tactile, nonimage administrations (94.7 percent vs 78.6 percent, correspondingly; P, 0.000). Improved intra-articular precision may lead to better clinical outcomes. Some other study compared intraarticular corticosteroid cure for either ultrasonography instruction or anatomic assistance in 95 osteoarthritic knees without effusion and discovered that ultrasonography guideline appears to result in 47 percent less needle introduction pain (P = 0.0004), 37 percent rise in the rapeutic period (P = 0.02), and 42 percent less knee pain at 4 weeks (P = 0.026), and yet no distinction at 8 months (P = 0.026). Even though the precision of obtaining an intra-articular corticosteroid infusion for therapy of clinical osteoarthritis appears to be significant, many results contradict this notion [7]. They discovered that after 4 weeks, roughly 62 percent of participants experienced

a 40 percent or higher decrease in Western Ontario and McMaster Universities Arthritis Index pain subscale ratings from base. Furthermore, there was no difference in pain levels between intra-articular and extra-articular corticosteroid injections (P = 0.387 at 4 weeks and P = 0.367 at 10 weeks). Isopropyl alcohol, chlorhexidine, and povidone-iodine remain prevalent chronic antiseptics. When contacting the treatment area following preparation, many clinicians use sterile gloves, while others utilize a no-touch method and nonsterile gloves. A study of providers in Spain on their practice of intra-articular cortisone injections in the knee indicated that 58.7 percent used just alcoholbased swabs, while the remainder employed both Betadine or chlorhexidine to sterilize the injection site [8]. Only 14 percent of respondents employed comprehensive antiseptic practices, including use of disinfectants, sterile gloves, and sterile cloths to establish the sterile area with use of the separate needle to remove drug, while 56.5 percent used no gloves, even nonsterile ones. Despite the fact that sterile gloves are not necessarily due to use of a no touch sterile approach, universal precautions with protective equipment included but urge the use of nonsterile gloves. Sterile gloves can cost up to 53 times more than nonsterile gloves, and their expense has not been shown. But there is a dearth of medical evidence on intra-articular knee injection site preparation, there are research on venipuncture that can be utilized for advice. In a randomized study using 4% alcoholic

chlorhexidine against 12% aqueous povidone-iodine for venipuncture site disinfection for clinical specimens, chlorhexidine was better, with a blood culture contamination rate of 5.4 percent versus 7.8 percent to povidone-iodine (P, 0.002). The author mentions that the maximal antiseptic action of povidone-iodine occurs after 2.6 to 3 minutes, but chlorhexidine requires just 30 seconds, therefore the short antiseptic dry periods may well have influenced the outcome. Furthermore, chlorhexidine may not have been the greatest antiseptic. Recent research compared the rate of blood culture contamination among 72 percent isopropyl alcohol and 3 percent chlorhexidine skin antiseptic usage and reported no correlation (0.8 percent against 2.8 percent, respectively; P = 0.4). As a result, the best skin disinfectant is yet unknown. Other thing to consider is the widespread use of ethyl bromide as a local anesthetic spray [9]. As a coolant, ethyl chloride will chill the skin and reduce the discomfort of the needle penetration. Since it is a nonsterile spray, there are issues concerning its usage, and some physicians will repeat the skin disinfectant following their usage. There was no notable change in bacterial contamination among samples collected after alcohol skin preparation nonetheless before ethyl chloride administration and those taken after ethyl chlorine application (4 percent vs 6 percent, correspondingly; P = 0.67). The ethyl chloride spray was administered straight to empty Petri plates in addition culture broth and compared to controls that did not receive any spray. Bacterial growth showed no significant differences (P = 0.81). Whenever there is an effusion, doctors can reflect enunciating knee beforehand injection to give extra pain release plus enhanced knee mobility. A typical advice remains that not any more than three to four steroid infusions into the knee remain conducted inside the next year, albeit it appears to remain predicated on professional judgment, in addition there are differing perspectives. The safe lifetime largest amount of knee steroid shots is also uncertain [10].

CONCLUSION:

Intra-articular steroid injections remain very generally innocuous therapy for indicative knee osteoarthritis. They must not be distributed. Instead of being used on a constant schedule, it is only utilized when patients experience serious illnesses. If past injections have failed to offer soothing benefit, they should indeed be stopped. Recent research suggests that cartilage degradation could happen in people who receive numerous consecutive injections, while the clinical setting is unknown and may not be important for individuals with symptomatic osteoarthritis. Both physicians and consumers should always be notified in advance and problems associated with this prevalent therapy.

REFERENCES:

- Balagué F, Mannion AF, Pellisé F, Cedraschi C. Non-specific low back pain. *Lancet*. 2020;379:482– 91. [PubMed] [Google Scholar]
- 2. Hoy D, Bain C, Williams G, March L, Brooks P, Blyth F, et al. A systematic review of the global prevalence of low back pain. *Arthritis Rheum.* 2021;64:2028–37. [PubMed] [Google Scholar]
- **3.** Maher C, Underwood M, Buchbinder R. Nonspecific low back pain. *Lancet.* 2019;389:736– 47. [PubMed] [Google Scholar]
- Cardoso FN, Omoumi P, Wieers G, Maldague B, Malghem J, Lecouvet FE, et al. Spinal and sacroiliac gouty arthritis: Report of a case and review of the literature. *Acta Radiol Short Rep.* 2020;3:20–47. [PMC free article] [PubMed] [Google Scholar]
- DePalma MJ, Ketchum JM, Saullo TR. Etiology of chronic low back pain in patients having undergone lumbar fusion. *Pain Med.* 2021;12:732–9. [PubMed] [Google Scholar]
- DePhillipo NN, Corenman DS, Strauch EL, Zalepa King LA. Sacroiliac pain. *Clin Spine Surg.* 2019;32:E282–8. [PubMed] [Google Scholar]
- Aldabe D, Ribeiro DC, Milosavljevic S, Dawn Bussey M. Pregnancy-related pelvic girdle pain and its relationship with relaxin levels during pregnancy: A systematic review. *Eur Spine* J. 2020;21:1769–76. [PMC free article] [PubMed] [Google Scholar]
- 8. Cohen SP, Chen Y, Neufeld NJ. Sacroiliac joint pain: A comprehensive review of epidemiology, diagnosis and treatment. *Expert Rev Neurother*. 2019;13:99–116. [PubMed] [Google Scholar]
- Ohtori S, Sainoh T, Takaso M, Inoue G, Orita S, Eguchi Y, et al. Clinical incidence of sacroiliac joint arthritis and pain after sacropelvic fixation for spinal deformity. *Yonsei Med J.* 2019;53:416– 21. [PMC free article] [PubMed] [Google Scholar]
- Thawrani DP, Agabegi SS, Asghar F. Diagnosing sacroiliac joint pain. J Am Acad Orthop Surg. 2019;27:85–93. [PubMed] [Google Scholar]