

### CODEN [USA]: IAJPBB

ISSN: 2349-7750

# INDO AMERICAN JOURNAL OF PHARMACEUTICAL SCIENCES

SJIF Impact Factor: 7.187

Avalable online at: <u>http://www.iajps.com</u>

**Review** Article

# COMPARISON OF CAROTID DOPPLER ULTRASOUND AND COMPUTERIZED TOMOGRAPHIC ANGIOGRAPHY IN THE EVALUATION OF CAROTID ARTERY STENOSIS: A SYSTEMIC REVIEW AND META-ANALYSIS

Maisa ali altarouti<sup>1</sup>, Marwa ali altarouti<sup>2</sup>, Sara ali altarouti<sup>3</sup>.

<sup>1</sup>Vascular Sonographer Vascular surgery, Prince Sultan Military Medical City, Riyadh, Saudi Arabia. Email: mssmasah@gmail.com.

<sup>2</sup>Consultant Medicine, Department of Medicine, Prince Sultan Military Medical City,

Riyadh, Saudi Arabia.

<sup>3</sup>Resident, Department of Medicine. King Salman Hospital, Riyadh, Saudi Arabia.

Article Received: February 2021	Accepted: February 2021	Published: March 2021

## Abstract:

Introduction: Accurate non-invasive carotid imaging is important for effective secondary stroke prevention. We conducted a systematic review and meta-analysis to compare DUS and CTA accuracy for diagnosing (70-99%) carotid artery stenosis. Methodology: A systematic search was conducted in PubMed and Embase from February, 2021, to March, 2021, to compare diagnostic test accuracy of DUS and CTA. The stated method for determining the degree of stenosis (e.g., NASCET or ECST) Results: In 23 included studies with 3229 participants, the pooled sensitivity for CTA test is 0.79 [0.72, 0.85], and the pooled specificity is 0.93 [0.84, 0.97]. We also found that the pooled sensitivity for DUS test is 0.90 [0.80, 0.95], and the pooled specificity is 0.87 [0.75, 0.94]. Regarding the CTA test, most of the points gathered around the top left of the graph, with the area under the curve of 0.87 [0.84-0.90], indicate the test's good accuracy. For the DUS test, most of the points clustered around the top left of the graph, with area under the curve of 0.95 [0.92-0.95], indicating high accuracy of the test. Conclusion: We found relatively high sensitivity and specificity of both CTA and DUS tests. However, the DUS test's accuracy in diagnosing (70-99%) carotid artery stenosis was greater than CTA.

### **Corresponding Author:** Maisa ali altarouti \*,

Vascular Sonographer Vascular surgery, Prince Sultan Military Medical City, Riyadh, Saudi Arabia. Email: mssmasah@gmail.com.



Please cite this article in press Maisa ali altarouti et al., Comparison Of Carotid Doppler Ultrasound And Computerized Tomographic Angiography In The Evaluation Of Carotid Artery Stenosis: A Systemic Review And Meta-Analysis., Indo Am. J. P. Sci, 2021; 08(03).

#### **INTRODUCTION:**

Extra-cranial carotid atherosclerosis is a known cause of acute ischemic attacks and stroke, resulting in substantial morbidity and mortality in the population. The degree of stenosis in carotid artery disease can be associated with a stroke [1, 2]. The first observation of atherosclerotic stenosis was Fisher's original report in 1951 [3], which demonstrated that atherosclerotic stenosis is a principal cause of cerebral infarction.

The degree of stenosis, measured as the highest percentage reduction in the diameter of the related carotid artery, may be mild (less than 30%), moderate (30-69%), or extreme (more than 70%). (70-99%) [4]. The burden of cardiovascular disease has increased disproportionally in low- and middle-income countries in the past few decades. Nearly 80% of cardiovascular disease death occur now [5, 6], and by 2030 almost 23.6 million people are expected to die from cardiovascular diseases per year [7].

Doppler ultrasound (DUS) is a non-invasive test that uses the doppler effect (high-frequency sound waves) to produce imagining of the movement of blood flow through blood vessels [8]. Since the discovery of DUS in the 1950s, the Spectral Doppler waveform analysis and color doppler imaging have become commonly used in medical diagnosis and imaging [9].

Diagnostic Doppler works by calculating the discrepancy in the frequency of the original incident acoustic sound wave and the returning echoes' frequency. The returning echoes will have a lower Doppler-shifted frequency if the reflector moves away from the acoustic source (sonographic transducer). However, echoes reflecting by flowing blood that moves towards the transducer would have a greater Doppler-shifted frequency than the incident sonographic beam [10].

DUS is the most prevalent imaging study implemented for diagnosing carotid disease. The extra-cranial carotid arteries with their superficial location are indefectible for color and duplex Doppler sonography (CDDS) [11]. Color Doppler sonography permits simultaneous real-time visualization of vascular lesions and related flow abnormalities. It guides cursor location on potential stenosis areas and helps determine critical stenosis and occlusion [12].

Computed tomographic angiography (CTA)is a noninvasive vascular imaging technique in which angiographic images are generated by viewing or reconstructing vessel structure in three dimensions (3D) as portrayed on overlapping helical CT images [13]. In 1984, *Heinz* et al. [14] demonstrated the use of thin-section dynamic CT to enable direct visualization of carotid atheroma and thrombi and 3D reconstructions of the carotid artery. CTA has progressed in tandem with developments in CT hardware and applications. Modern CTA represents carotid disease correctly and consistently and allows for immediate quantification of carotid stenosis in millimeters when done with multidetector high-speed CT hardware and tested with 3D reformatting software [15, 16].

We conducted a systematic review and meta-analysis to detect and compare the accuracy (sensitivity and specificity) of DUS and CTA tests in diagnosing (70-99%) carotid artery stenosis.

#### **METHODOLOGY:**

#### Search strategy

We conducted an electronic systematic search in PubMed and EMBASE from February, 2021, to March, 2021 with a strategy established through initiating appropriate process for diagnostic tests in accordance with the OUADAS-2 quality assessment tool [17]. To validate the quest, we hand-searched core publications from 1990 to 2020 (Radiology, Neuroradiology, Journal American of Neuroradiology, American Journal of Roentgenology, Stroke, and European Journal of Vascular and Endovascular Surgery).

#### Inclusion and exclusion criteria

Two reviewers independently evaluated the papers with predetermined STARD criteria [18]. Disagreements were discussed and resolved through. We were no capable of assessing every non-English language study, because of a lack of resources for translation. We excluded all studies except those that: included patients with carotid artery stenosis or minor stroke; using DUS or CTA as a diagnostic test; stated that patients had received the reference test; included data for true positives and negatives, false positives and negatives; stated that the index (i.e., noninvasive) test had been assessed blind to the reference test; stated the method for determining the degree of stenosis (e.g., NASCET or ECST); included at least 70 images; stated that the index (i.e., non-invasive) test had been assessed blind to the reference test; stated that the index. We took special care not to use data from redundant publications. We excluded studies articles of carotid imaging in trauma, tumours, healthy volunteers, infants, animals, or test phantoms (plastic tubes with pulsatile flow generators that simulate stenosed vessels) and instead looked at technological advances.

#### Statistical analysis

Some studies used the number of patients correctly diagnosed as a sample, while others used the number of arteries correctly diagnosed (i.e., two arteries per patient), and even others combined the interpretations of many experts, inflating the sample size as compared to the real number of patients. To obtain the number of patients and arteries per sample, we modified the raw values of true and false positives and negatives as needed. The main research was done on a patient-by-patient basis.

For the primary meta-analysis, we used a random effects model [18] to get an overview estimation of sensitivity and specificity with 95% confidence intervals for each non-invasive imaging technique relative to IAA by stenosis band. We used Review Manager 5.3 (Cochrane Collaboration, Copenhagen, Denmark) for data extraction and STATA 16 software for conducting the diagnostic test accuracy meta-analysis, and creating the forest plots and summary receiver-operator characteristic (SROC) plots for each test. Deek's funnel plots were used to detect publication bias where a p-value < 0.05 was considered significant.

#### **RESULTS:**

#### Search results

A total of 497 study articles were retrieved from the systematic search, with additional 18 articles identified from other sources. 133 duplicate records were identified and removed. After title and abstract screening, 198 articles were excluded. 139 records were excluded after full-text assessment. Eventually, 23 eligible study articles were included in this metaanalysis. The summary of the study selection process is illustrated in PRISMA chart **Figure (1)**. The summary of the study characteristics of the included studies is shown in **Table (1)**. A total of 3229 participants were included in this meta-analysis. Of the 23 included studies, one study was conducted is in Finland [17], 4 studies are in Germany [18, 21, 25, 31], one study in Boston and Israel [19], 2 studies in Netherlands [20, 34], 2 studies in the USA [22, 20], 2 studies in Spain [23, 28], 3 studies in France [24, 29, 32], 4 studies in Italy [27, 30, 37, 39], 1 study in Japan, 2 studies in Canada [35, 38] and 1 study in North Carolina.

# Pooled diagnostic accuracy for CTA and DUS tests

Summary of performance estimates among studies with CTA diagnostic test for carotid artery stenosis (70-99%) is shown in **Figure (2).** The pooled sensitivity for CTA test is 0.79 [0.72, 0.85], while the pooled specificity is 0.93 [0.84, 0.97]. Summary of performance estimates among studies with DUS diagnostic test for carotid artery stenosis (70-99%) is shown in **Figure (3).** We found that the pooled sensitivity for DUS test is 0.90 [0.80, 0.95], and the pooled specificity is 0.87 [0.75, 0.94].

# Illustrated diagnostic accuracy for CTA and DUS tests

A graphical display of the previous results, with sensitivity on the vertical axis and specificity on the horizontal axis, is indicated in **Figure (4) and figure (5).** The graphical results of the CTA test's sensitivity and specificity are illustrated in the summary receiver operating characteristic (SROC) plot in **Figure (4).** Most of the points gathered around the top left of the graph, with the area under the curve of 0.87 [0.84-0.90], indicate the test's good accuracy. The graphical results of the DUS test's sensitivity and specificity are illustrated in the SROC plot in **Figure (5).** Most of the points clustered around the top left of the graph, with the area under the curve of 0.95 [0.92-0.95], indicating the test's high accuracy.

#### **Publication bias**

Deeks' funnel plot was demonstrated to estimate the publication bias. There was no publication bias detected for the CTA test (P=0.13) (Figure 6). However, we detected publication bias for DUS tests (P=0.05) (Figure 7).

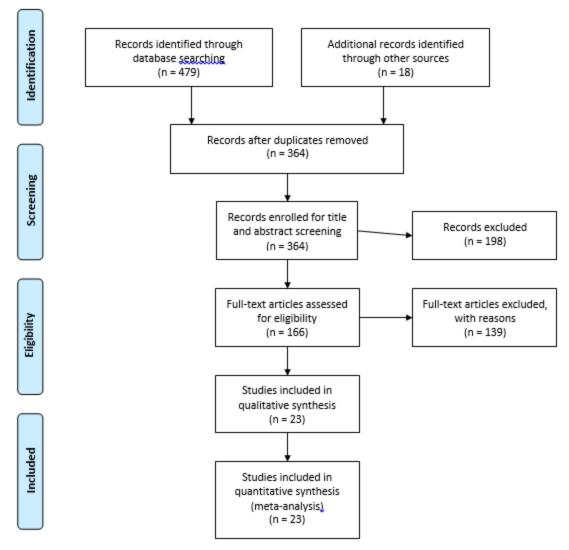

Figure (1). PRISMA flow chart shows the summary of the study selection.

Study (Author, year) [Ref]	Mean age (range)	Number of patients (arteries)	Country	Type of non- invasive imaging	Disease spectrum	Cut-off at 70 NASCET
Vanninen R, 1995 [21]	59 (34–72)	45 (90)	Finland	MRA, DUS	0-100%	Yes
Sitzer M, 1993 [22]	Median 60 (39–80)	56 (111)	Germany	MRA	$\geq$ 70% by DUS	Yes
Patel MR, 1995 [23]	70 (48–87)	88 (167)	Boston and Israel	DUS, MRA	0-100%	Yes
Nederkoorn PJ, 2002 [24]	67 (39–88)	313 (313)	Netherlan ds	MRA, DUS	0-100%	Yes
Link J, 1997 [25]	63 (46–77)	28 (56)	Germany	CTA, DUS	0-100%	Yes
Knudsen L, 2002 [26]	-	65 (129)	USA	DUS	0-100%	Yes
de la Cruz	66±13	228	Spain	DUS	0-100%	Yes

Cosme, 2019						
[27]						
Chappell FM, 2009				DUC MDA		
[28]	67 (26–91)	1456	France	DUS, MRA, CTA	0-100%	Yes
Borisch I,	67·4 (41–	1450	Trance		0-10070	105
2003 [29]	80)	39 (71)	Germany	MRA, DUS	0-100%	Yes
Bönig L, 2000	66.3 (40–					
[30]	80)	79 (158)	USA	CTA, DUS	0-100%	Yes
Simeone A,						
1997 [31]	(35–75)	40 (80)	Italy	СТА	0-100%	Yes
Santos AL,	Median 68					
2001 [32]	(14-83)	428	Spain	СТА	0-100%	Yes
Randoux B,	Median 70		-		0.1000/	
2001 [33]	(59-83)	22 (44)	France	CTA, MRA	0-100%	Yes
Magarelli N,	65	20 (40)	Italy		0-100%	Yes
1998 [34] Link J, 1996	03	20 (40)	Italy	MRA, CTA	0-100%	res
[35]	63 (42–80)	64 (92)	Germany	СТА	0-100%	Yes
Leclerc X,	Median 61					
1999 [36]	(42–84)	22 (44)	France	СТА	0-100%	Yes
Hirai T, 2001						
[37],	68 (52-82)	21 (42)	Japan	CTA, DSA	0-100%	Yes
Dillon EH,	62.5 (37–		Netherlan			
1993 [38]	79)	27 (50)	ds	СТА	Screened by DUS	Yes
Cumming MJ, 1994 [39]	75 (51–85)	35 (70)	Canada	СТА	0-100%	Yes
Castillo M,	70 (01 00)	22 (13)	North		0 10070	1.05
1993 [40]	(40-76)	20 (40)	Carolina	СТА	0-100%	Yes
Bozzao A,						
1998 [41]				Angio-spiral		
	-	53 (106)	Italy	СТА	0-100%	Yes
Anderson		10 (0.0)	a .			
GB, 2000 [42]	(44-83)	40 (80)	Canada	СТА	$\geq$ 50% by DUS	Yes
Alvarez-	<i>c</i> 1 <i>c</i> (10					
Linera J,	61·5 (42–	40 (80)	Italy		>700/ by DUS	Vac
2003 [43]	80)	40 (80)	Italy	MRA, CTA	$\geq$ 70% by DUS	Yes

Table (1): shows the study characteristics of the included studies.

## Maisa ali altarouti et al

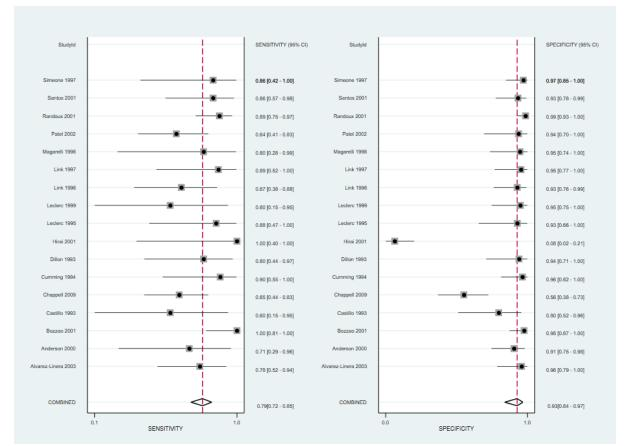

Figure (2): Forest plot of sensitivity and specificity of studies used CTA in the diagnosis of carotid artery stenosis (70-99%).

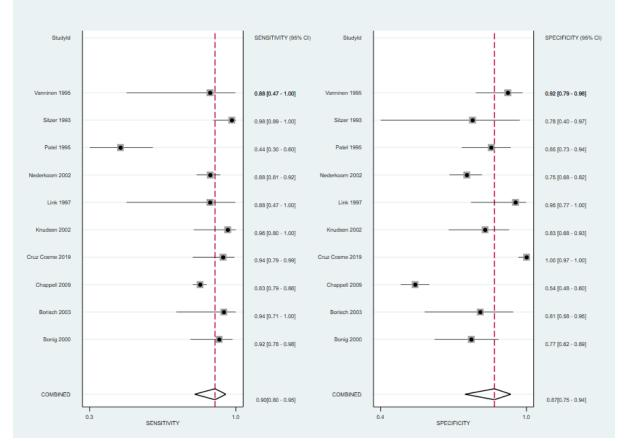

Figure (3): Forest plot of sensitivity and specificity of studies used DUS in the diagnosis of carotid artery stenosis (70-99%).

(7 <b>0-99%</b> )	СТА	DUS
stenosis		
Sensitivity	0.79 [0.72-0.85]	0.90 [0.80-0.95]
(95% CI)		
Specificity	0.93 [0.84-0.97]	0.87 [0.75-0.94]
(95% CI)		
Positive	10.9 [4.6-25.8]	6.8 [3.3-13.8]
Likelihoo		
d Ratio		
Negative	0.22 [0.16-0.31]	0.12 [0.06-0.24]
Likelihoo		
d Ratio		
Diagnosti	49 [16-148]	58 [17-197]
c Odds		
Ratio		

Table (2): Meta-analysis of sensitivity and specificity of carotid artery stenosis (70-99%) and imaging techniques.

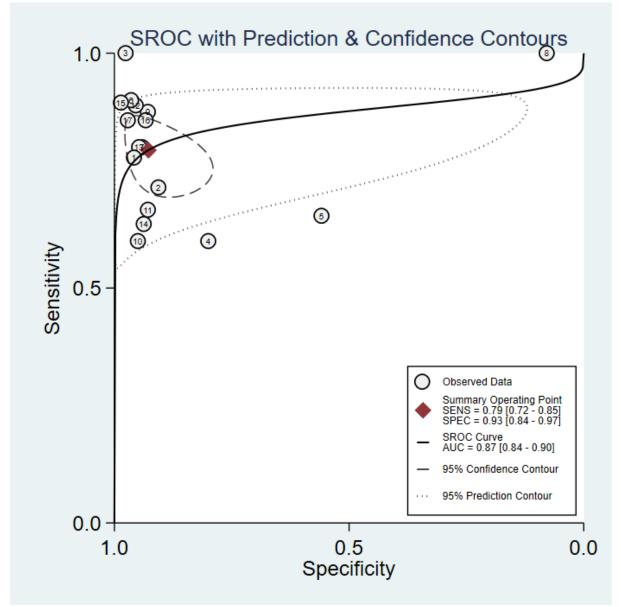

Figure (4): SROC plot of sensitivity and specificity of CTA in carotid arterial stenosis diagnosis (70-99%).

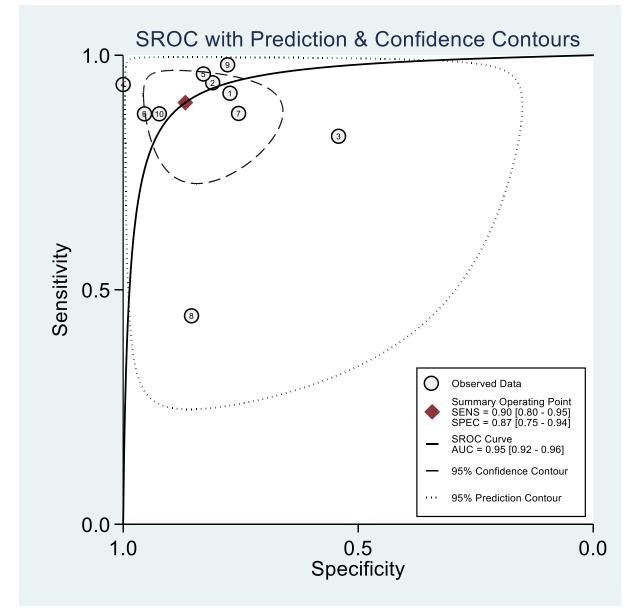

Figure (5): SROC plot of sensitivity and specificity of DUS in the diagnosis of carotid arterial stenosis (70-99%).

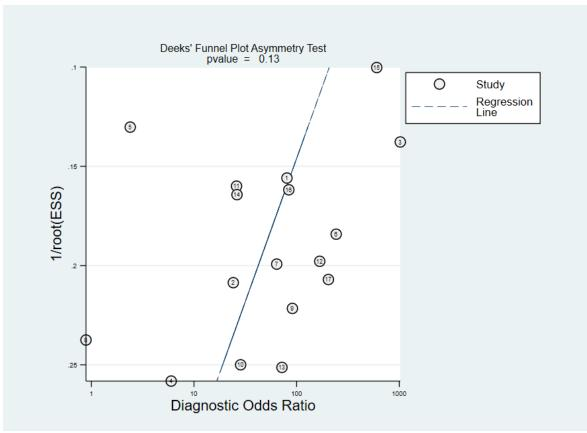

Figure (6): Deeks' funnel plot for publication bias of CTA diagnostic odds ratio.

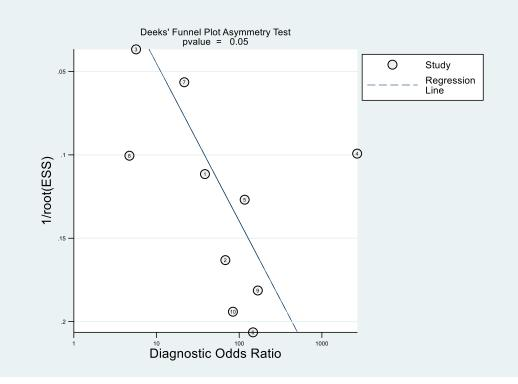



#### **DISCUSSION:**

Proper management and diagnosis of carotid artery stenosis require a multifaceted approach [44]. This systematic review and meta-analysis were conducted to compare the accuracy (sensitivity and specificity) of CTA and DUS tests in diagnosing (70-99%) carotid artery stenosis.

This study found that the pooled sensitivity CTA test was 0.79 [0.72-0.85], and the pooled specificity is 0.93 [0.84-0.97]. We found that the pooled accuracy of the CTA test was 0.87 [0.84-0.90], indicating good accuracy of the test. A meta-analysis conducted by *Wardlaw* et al. [45] also reported similar results to ours with a sensitivity of 0.77 [0.68-0.84] and specificity of 0.95 [0.91-0.97].

Our records were more conservative than a similar meta-analysis that estimated the accuracy of CTA and reported a pooled sensitivity of 91.6% and a pooled specificity of 97.4% for diagnosing (70-99%) stenosis [46]. This difference could be explained as they included many studies to evaluate different posttechniques more than once. A processing retrospective review compared CTA and ultrasonography (US) for the stented carotid artery found that CTA provided better image quality than the US [47].

DUS is usually the only diagnostic method utilized to determine the degree of stenosis [48]. Our results reported that the pooled sensitivity for DUS test is 0.90 [0.80, 0.95], and the pooled specificity is 0.87 [0.75, 0.94]. We also found that the DUS test's pooled accuracy was 0.95 [0.92-0.95], indicating the test's high accuracy. *Wardlaw* et al. [45] also reported similar results to ours with a sensitivity of 0.89 (0.85–0.92) and specificity of 0.84 (0.77–0.89).

Another meta-analysis conducted by *Chappell* et al. [28], based on literature and reported that the sensitivity of DUS in diagnosing (70-99%) carotid stenosis 0.89 [0.85-92]and specificity of 0.84 [0.77-0.89].

Moreover, only Doppler US had higher audit proportions than the other modalities, which may be one explanation for the disparity in diagnostic precision between contrast-enhanced MR angiography and Doppler US, despite Doppler US performing as well as CT angiography and MR angiography. MR angiography precision is considered to differ with the proportion of diseased arteries, at least in theory [49]. *Sameshima* et al. [50] compared CTA MIP images with DSA in the largest sequence to date (128 arteries). They discovered a 0.987 correlation overall. For full occlusions, they had absolute consensus, and for 70% –99% stenoses, they had sensitivity, reliability, and consistency of 93%, 100%, and 98%, respectively. They discovered as we did that CTA was less accurate in identifying intermediate degrees of stenosis.

While researchers have reported that the average doppler velocity increases in direct proportion to the degree of stenosis as determined by angiography [51], the ranges of Doppler values across those measures are extremely broad, making it difficult to classify lesions into gradations as narrow as 10% [51, 52]. Also, when assessing the capacity of DUS to help measure the degree of stenosis by using more extended strata (e.g., 50%, 50%–69%, and 70% stenosis), the results have been frustrating. When lesions are categorized as being above or below a single stage, such as 60% stenosis or 70% stenosis, US is most reliable [51].

#### Limitations

Locating and collecting data sets was timeconsuming and resource-intensive compared to a detailed analysis of published data. The absence of data sets that aren't visible may be a source of prejudice. A lack of evidence plagued some studies. We were also unable to make firm recommendations on which test should be used, as this would be contingent on availability, expense, and other factors. The nature of this research did not allow for a total cost-effectiveness review.

#### **CONCLUSION:**

This systematic review and meta-analysis reported relatively high sensitivity and specificity of both CTA and DUS tests. However, the DUS test's accuracy in diagnosing (70-99%) carotid artery stenosis was greater than CTA.

#### **REFERENCES:**

- European Carotid Surgery Trialists' Collaborative Group. MRC European Carotid Surgery Trial: interim results for symptomatic patients with severe (70-99%) or with mild (0-29%) carotid stenosis. Lancet. 1991 May 5;337(8752):1235-43.
- Wessels T, Harrer JU, Stetter S, Mull M, Klötzsch C. Three-dimensional assessment of extra-cranial Doppler sonography in carotid artery stenosis compared with digital subtraction angiography. Stroke. 2004 Aug 1;35(8):1847-51.
- Estol CJ. Dr C. Miller Fisher and the history of carotid artery disease. Stroke. 1996 Mar;27(3):559-66.

- 4. Dyken ML. Carotid endarterectomy studies: a glimmering of science. Stroke. 1986 May;17(3):355-8.
- 5. Beaglehole R, Yach D. Globalisation and the prevention and control of non-communicable disease: the neglected chronic diseases of adults. The Lancet. 2003 Sep 13;362(9387):903-8.
- 6. WHO. Global status report on noncommunicable diseases 2010: description of the global burden of NCDs, their risk factors and determinants. WHO. 2011 Apr.
- WHO. About cardiovascular diseases. Geneva: World Health Organization. Online. Available at: <u>https://www.who.int/cardiovascular\_diseases/ab</u> <u>out\_cvd/en/</u> [Accessed 20<sup>th</sup> March 2021].
- 8. Franceschi C. L'investigation vasculaire par ultrasonographie Doppler. Masson; 1977.
- 9. DuBose TJ, Baker AL. Acoustic Doppler shifts in medicine. Applied acoustics. 2007 Mar 1;68(3):240-4.
- DuBose TJ, Baker AL. Confusion and direction in diagnostic Doppler sonography. Journal of Diagnostic Medical Sonography. 2009 May;25(3):173-7.
- Steinke W, Kloetzsch C, Hennerici M. Carotid artery disease assessed by color Doppler flow imaging: correlation with standard Doppler sonography and angiography. AJR. American journal of roentgenology. 1990 May;154(5):1061-8.
- Middleton WD, Foley WD, Lawson TL. Colorflow Doppler imaging of carotid artery abnormalities. American Journal of Roentgenology. 1988 Feb 1;150(2):419-25.
- 13. Dillon EH, Van Leeuwen MS, Fernandez MA, Eikelboom BC, Mali WP. CT angiography: application to the evaluation of carotid artery stenosis. Radiology. 1993 Oct;189(1):211-9.
- Heinz ER, Pizer SM, Fuchs H, Fram EK, Burger P, Drayer BP, Osborne DR. Examination of the extra-cranial carotid bifurcation by thin-section dynamic CT: direct visualization of intimal atheroma in man (Part 1). American journal of neuroradiology. 1984 Jul 1;5(4):355-9.
- 15. Chen CJ, Lee TH, Hsu HL, Tseng YC, Lin SK, Wang LJ, Wong YC. Multi-slice CT angiography in diagnosing total versus near occlusions of the internal carotid artery: comparison with catheter angiography. Stroke. 2004 Jan 1;35(1):83-5.
- Porsche C, Walker L, Mendelow D, Birchall D. Evaluation of cross-sectional luminal morphology in carotid atherosclerotic disease by use of spiral CT angiography. Stroke. 2001 Nov 1;32(11):2511-5.

- Whiting, Penny F, Anne W. S Rutjes, Marie E Westwood, Susan Mallett, Jonathan J Deeks, Johannes B Reitsma, Mariska M. G Leeflang, Jonathan A. C Sterne, and Patrick M. M Bossuyt. "QUADAS-2: a Revised Tool for the Quality Assessment of Diagnostic Accuracy Studies." Annals of internal medicine 155, no. 8 (2011): 529–536.
- 18. Bossuyt PM Reitsma JB Bruns DE et al. Towards complete and accurate reporting of studies of diagnostic accuracy: the STARD initiative.
- Clin Radiol. 2003; 58: 575-580Haynes RB, Wilczynski NL. Optimal search strategies for retrieving scientifically strong studies of diagnosis from Medline: analytical survey. Bmj. 2004 Apr 29;328(7447):1040.
- Fleiss JL, Levin B, Paik MC. The comparison of proportions from several independent samples. Statistical methods for rates and proportions. 1981;9:138-59.
- Vanninen R, Manninen H, Soimakallio S. Imaging of carotid artery stenosis: clinical efficacy and cost-effectiveness. American journal of neuroradiology. 1995 Oct 1;16(9):1875-83.
- 22. Sitzer M, Fürst G, Fischer H, Siebler M, Fehlings T, Kleinschmidt A, Kahn T, Steinmetz H. Between-method correlation in quantifying internal carotid stenosis. Stroke. 1993 Oct;24(10):1513-8.
- 23. Patel MR, Kuntz KM, Klufas RA, Kim D, Kramer J, Polak JF, Skillman JJ, Whittemore AD, Edelman RR, Kent KC. Preoperative assessment of the carotid bifurcation: can magnetic resonance angiography and duplex ultrasonography replace contrast arteriography?. Stroke. 1995 Oct;26(10):1753-8.
- 24. Nederkoorn PJ, Mali WP, Eikelboom BC, Elgersma OE, Buskens E, Hunink MM, Kappelle LJ, Buijs PC, Wüst AF, van der Lugt A, van der Graaf Y. Preoperative diagnosis of carotid artery stenosis: accuracy of noninvasive testing. Stroke. 2002 Aug 1;33(8):2003-8.
- 25. Link J, Brossmann J, Penselin V, Glüer CC, Heller M. Common carotid artery bifurcation: preliminary results of CT angiography and colorcoded duplex sonography compared with digital subtraction angiography. AJR. American journal of roentgenology. 1997 Feb;168(2):361-5.
- 26. Knudsen L, Johansen A, Justesen P, Jùrgensen HB. Accuracy of duplex scan of internal carotid arteries. parameters. 2002 Jul 1;3:4.
- 27. de la Cruz Cosme C, Milner MD, Burgos GO, Tur AG, Martínez MM, Segura T. Validation of a basic neurosonology laboratory for detecting

cervical carotid artery stenosis. Neurología (English Edition). 2019 Jul 1;34(6):367-75.

- 28. Chappell FM, Wardlaw JM, Young GR, Gillard JH, Roditi GH, Yip B, Pell JP, Rothwell PM, Brown MM, Gough MJ, Randall MS. Carotid artery stenosis: accuracy of non-invasive tests individual patient data meta-analysis. Radiology. 2009 May;251(2):493-502.
- 29. Borisch I, Horn M, Butz B, Zorger N, Draganski B, Hoelscher T, Bogdahn U, Link J. Preoperative evaluation of carotid artery stenosis: comparison of contrast-enhanced MR angiography and duplex sonography with digital subtraction angiography. American journal of neuroradiology. 2003 Jun 1;24(6):1117-22.
- 30. Bönig L, Weder B, Schött D, Keel A, Nguyen T, Zaunbauer W. Prediction of angiographic carotid artery stenosis indexes by colour Dopplerassisted duplex imaging. A critical appraisal of the parameters used. European journal of neurology. 2000 Mar;7(2):183-90.
- Simeone A, Carriero A, Armillotta M, Scarabino T, Nardella M, Ceddia A, Magarelli N, Salvolini U, Bonomo L. Spiral CT angiography in the study of the carotid stenoses. Journal of Neuroradiology= Journal de Neuroradiologie. 1997 Jun 1;24(1):18-22.
- 32. Santos AL, Ramos M, Delgado F, Cano A, Bravo F. Computed tomography angiography in the evaluation of carotid artery bifurcation stenosis: comparison with intraarterial digital subtraction angiography; Angio-TC en la evaluacion de estenosis de la bifurcacion arterial carotidea: comparacion con arteriografia por sustraccion digital intraarterial. Radiologia (Madrid). 2001 Jul 1;43.
- 33. Randoux B, Marro B, Koskas F, Duyme M, Sahel M, Zouaoui A, Marsault C. Carotid artery stenosis: prospective comparison of CT, threedimensional gadolinium-enhanced MR, and conventional angiography. Radiology. 2001 Jul;220(1):179-85.
- Magarelli N, Scarabino T, Simeone AL, Florio F, Carriero A, Salvolini U, Bonomo L. Carotid stenosis: a comparison between MR and spiral CT angiography. Neuroradiology. 1998 Jun;40(6):367-73.
- 35. Link J, Brossmann J, Grabener M, Mueller-Huelsbeck S, Steffens JC, Brinkmann G, Heller M. Spiral CT angiography and selective digital subtraction angiography of internal carotid artery stenosis. American journal of neuroradiology. 1996 Jan 1;17(1):89-94.
- 36. Leclerc X, Godefroy O, Lucas C, Benhaim JF, Michel TS, Leys D, Pruvo JP. Internal carotid

arterial stenosis: CT angiography with volume rendering. Radiology. 1999 Mar;210(3):673-82.

- 37. Hirai T, Korogi Y, Ono K, Murata Y, Takahashi M, Suginohara K, Uemura S. Maximum stenosis of extra-cranial internal carotid artery: effect of luminal morphology on stenosis measurement by using CT angiography and conventional DSA. Radiology. 2001 Dec;221(3):802-9.
- 38. Dillon EH, Van Leeuwen MS, Fernandez MA, Eikelboom BC, Mali WP. CT angiography: application to the evaluation of carotid artery stenosis. Radiology. 1993 Oct;189(1):211-9.
- Cumming MJ, Morrow IM. Carotid artery stenosis: a prospective comparison of CT angiography and conventional angiography. AJR. American journal of roentgenology. 1994 Sep;163(3):517-23.
- Castillo M, Wilson JD. CT angiography of the common carotid artery bifurcation: comparison between two techniques and conventional angiography. Neuroradiology. 1994 Nov 1;36(8):602-4. Bozzao 2001
- 41. Bozzao A, Floris R, Villani A, Varrucciu V, Baviera ME, Simonetti G. An evaluation of the carotid bifurcation and of the intracranial circle by angio-spiral computed tomography. La Radiologia Medica. 1998 Jun 1;95(6):577-82.
- 42. Anderson GB, Ashforth R, Steinke DE, Ferdinandy R, Findlay JM. CT angiography for the detection and characterization of carotid artery bifurcation disease. Stroke. 2000 Sep;31(9):2168-74.
- 43. Alvarez-Linera J, Benito-León J, Escribano J, Campollo J, Gesto R. Prospective evaluation of carotid artery stenosis: elliptic centric contrastenhanced MR angiography and spiral CT angiography compared with digital subtraction angiography. American journal of neuroradiology. 2003 May 1;24(5):1012-9.
- 44. Bartlett ES, Walters TD, Symons SP, Fox AJ. Diagnosing carotid stenosis near-occlusion by using CT angiography. American Journal of Neuroradiology. 2006 Mar 1;27(3):632-7.
- 45. Wardlaw JM, Chappell FM, Best JJ, Wartolowska K, Berry E. Non-invasive imaging compared with intra-arterial angiography in the diagnosis of symptomatic carotid stenosis: a meta-analysis. The Lancet. 2006 May 6;367(9521):1503-12.
- 46. Hollingworth W, Nathens AB, Kanne JP, Crandall ML, Crummy TA, Hallam DK, Wang MC, Jarvik JG. The diagnostic accuracy of computed tomography angiography for traumatic or atherosclerotic lesions of the carotid and vertebral arteries: a systematic review. Eur J Radiol. 2003; 48: 88–102.

- 47. Kwon BJ, Jung C, Sheen SH, Cho JH, Han MH. CT angiography of stented carotid arteries: comparison with Doppler ultrasonography. Journal of Endovascular Therapy. 2007 Aug;14(4):489-97.
- 48. Schaller B. Extracranial-intracranial bypass to reduce the risk of ischemic stroke in intracranial aneurysms of the anterior cerebral circulation: a systematic review. Journal of Stroke and Cerebrovascular Diseases. 2008 Sep 1;17(5):287-98.
- 49. Layton KF, Huston 3rd J, Cloft HJ, Kaufmann TJ, Krecke KN, Kallmes DF. Specificity of MR angiography as a confirmatory test for carotid artery stenosis: is it valid?. American Journal of Roentgenology. 2007 Apr;188(4):1114-6.
- 50. Sameshima T, Futami S, Morita Y, Yokogami K, Miyahara S, Sameshima Y, Goya T, Wakisaka S. Clinical usefulness of and problems with threedimensional CT angiography for the evaluation of arteriosclerotic stenosis of the carotid artery: comparison with conventional angiography, MRA, and ultrasound sonography. Surgical neurology. 1999 Mar 1;51(3):300-9.
- 51. Grant EG, Duerinckx AJ, El Saden SM, Melany ML, Hathout GM, Zimmerman PT, Marumoto AK, Cohen SN, Baker JD. Ability to use duplex US to quantify internal carotid arterial stenoses: fact or fiction?. Radiology. 2000 Jan;214(1):247-52.
- 52. Zwiebel WJ, Austin CW, Sackett JF, Strother CM. Correlation of high-resolution, B-mode and continuous-wave Doppler sonography with arteriography in the diagnosis of carotid stenosis. Radiology. 1983 Nov;149(2):523-32.