

CODEN [USA]: IAJPBB ISSN: 2349-7750

# INDO AMERICAN JOURNAL OF PHARMACEUTICAL SCIENCES

Available online at: http://www.iajps.com

Research Article

# THE ESTIMATION OF ASSOCIATION BETWEEN CK-19 ENERGY ALONG WITH DEPRIVED CONJECTURE IN VITAMIN. E-CADHERIN AND HCC

<sup>1</sup>Dr Muhammad Rizwan Rasool, <sup>2</sup>Dr Muhammad Rizwan Rasool, <sup>3</sup>Dr Asad Iqbal Khan <sup>1</sup>Medical Officer BHU 32/2R Okara, <sup>2</sup>Rashid Latif Medical College Lahore, <sup>3</sup>Medical Officer, Government Kashfi Dispensory Chack Qazian Shakargarh.

Article Received: June 2019 Accepted: July 2019 Published: August 2019

#### **Abstract:**

**Objective:** We meant to research the connection between the CK19 energy with a poor forecast in HCC and E-cadherin and vimentin as the EMT pointer proteins. Hepatocellular carcinomas are one of the main sources of death all through the world with a high repeat rate and metastatic potential. As of late, EMT has been demonstrated to be a significant instrument adding to malignant growth attack and metastasis in epithelial-determined diseases, including Hepatocellular carcinoma. The connection between the anticipation and immune expression of cytokeratin 19 has been appeared in hepatocellular carcinomas.

Place and Time of study: The examination was completed between January 2016 and October 2018 at Jinnah hospital, Lahore.

*Materials and Methods:* Through immune histochemical recoloring, the cytokeratin-19, vimentin and E-cadherin articulation of 41 HCC tissue tests was analyzed.

**Results:** As compared to CK19 positivity (p<0.05), vimentin expression was positive and E-cadherin expression was negative.

Conclusion: The tumors began from begetter cells may have higher EMT; this might be connected with the carcinogenesis of this HCC subtype. In our investigation the relationship between the CK19 energy and EMT may recommend that those tumors are started structure forebear cells. Past investigations involved that both the CK19 positive HCCs and the HCCs having decreased articulation of E-miscreant and addition vimentin articulation have poor forecast with expanded danger of repeat and metastasis.

Keywords: Ck-19 Energy, Deprived Conjecture, Vitamin, E-Cadherin, Hcc, Estimation, Association.

# **Corresponding author:**

**Dr. Muhammad Rizwan Rasool,** *Medical Officer BHU 32/2R Okara.* 



Please cite this article in press Muhammad Rizwan Rasool et al., The Estimation Of Association Between Ck-19 Energy Along With Deprived Conjecture In Vitamin, E-Cadherin And Hcc., Indo Am. J. P. Sci, 2019; 06(08).

#### **INTRODUCTION:**

HCC is a poor prognostic tumor. In spite of the fact that it is a main source of death, the traditional foundational treatment techniques are incapable and following careful resection very repeat. E-cadherin is a calcium-subordinate cell grip atom that has a place with a group of trans-membrane glycoproteins, is regularly communicated at follower intersections between epithelial cells [1]. As of late, modified articulation and down-guideline of Ecadherin was accounted for. It is related with event, improvement, and guess of different cancers [2, 3]. A sign of epithelial-mesenchymal change (EMT) is loss of Elowlife. It is viewed as an epithelial separation marker in EMT studies [4]. Down regulation of epithelial separation markers E-cadherin (E-cad) [5, 6] and the upregulation of mesenchymal markers, for example, vimentin (VIM) [7,8] are the trademark changes that happen during EMT. As of late, EMT has been demonstrated to be a significant component adding to disease intrusion and metastasis in epithelial-inferred cancers [5, 9-11]. It additionally incorporates carcinoma (HCC) [12-15] which is poor prognostical tumor. One of the key atomic pathways is epidermal development factor receptor (EGFR) in HCC improvement. EGF expanded the capacities of cell development and obtrusive properties of HCC cell lines, demonstrating an obtaining of increasingly harmful potential and representing the poor anticipation of the patients [16, 17]. The initiation of the EGF-EGFR flagging pathway by means of phosphorylation of JNK/SAPK might be intently connected with the histogenesis of CK19-positive HCC. To research the connection between the CK19 inspiration with a poor forecast in HCC and these EMT marker proteins is the goal of this investigation.

#### **METHODS:**

**Patients and Tissue Specimens:** 

The examination was completed between January 2016 and October 2018 at Jinnah hospital, Lahore. The examples were gotten from forty-one patients. They had experienced liver resection for hepatocellular carcinoma and liver transplantation for hepatocellular carcinoma. Ordinary tissue examples were removed in excess of 20 mm from the hepatocellular carcinoma. It affirmed as "ordinary" by histopathologic investigation. All patients gave composed educated agree to partake in the investigation. For histological analysis and for immunohistochemistry, Sections (4 µm thick) were set up for hematoxylin and eosin (HE) recoloring. Each tissue test was quickly fixed in 10% cradled formalin and implanted in paraffin.

# Immunohistochemistry:

For immunohistochemistry in full programmed framework Ventana Benchmark XT (Arizona, USA), Streptoavidin-biotin technique was made. Essential neutralizer E-cadherin (clone: SPM471, Ready to utilize, Neomarkers), vimentin (clone: CK19 (clone: A53-B/A2.26, Ready to utilize, Neomarkers), areas were hatched for 40 minutes at 24°C. At that point segments brooded streptoavidin conjugated to Horseradishperoxsidase (IView DAB Delection Kit, Ventana, USA) for 8 minutes and biotinlated auxiliary immune response (İView DAB Delection Kit, Ventana, USA) for 4 minutes. All segments were recolored hematoxylin II (Ventana, USA) for 12 minutes. In the wake of washing with faucet water, areas were dried out through an evaluated ethanol arrangement, cleared in xylene, and mounted with installing operator Consul-Mount (Thermo Scientific, UK). All slides were assessed by customary light microscopy (Olympus BX51, Olympus America Inc., USA). Subsequent to brooding, Diaminobenzidine (DAB, İView DAB Delection Kit, Ventana, USA) for 8 minutes applying Copper (İView DAB Delection Kit, Ventana, USA) for mordanting.

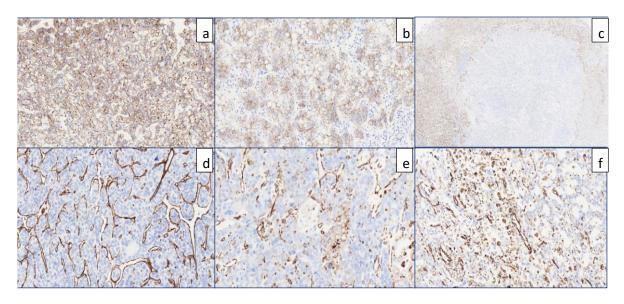

**Figure 1:** Ecadherin (a,b,c) and vimentin (d,e,f) expressions in HCCs were demonstrated as fellows: (a): strong pattern: E-cadherin staining pattern is almost all tumor cells (>95 %); (b): weak and homogenous pattern: all tumor cells are uniformly stained but more weakly expressed than in normal hepatocytes; (c): heterogenous pattern: there is complete loss of Ecadherin in tumor, other tumoral areas where weakly stained; (d): vimentin is negative in tumor cells; (e): vimetin is positive in only few tumor cells; (f): prominent vimentin expression in tumor cells.

## **Statistical Analysis:**

All tests were two sided P-values <0.05 were considered factually critical. Persistent information was communicated as the mean+SD. Every single factual investigation was performed utilizing SPSS 21 programming (SPSS, Chicago, IL).

## **RESULTS:**

None of the HCCs that showed solid recoloring example of E-cadherin were CK19 positive. E-cadherin was found in solid example in 8/41 (20%) HCCs, feeble and homogenous example in 10/41 (24%) tumors, in 17/41 (41%) cases heterogeneous example was recognized, and 6/41 (15%) HCCs were not recolored with E-cadherin. E-cadherin was found

in solid example in 8/41 (20%) HCCs, feeble and homogenous example in 10/41 (24%) tumors, in 17/41 (41%) cases heterogeneous example was identified, and 6/41 (15%) HCCs were not recolored with Ecadherin. In 14/41 (34%) hepatocellular carcinomas showed vimentin articulation, in 27/41 (66%) tumors didn't. The E-cadherin articulation was adversely and vimentin articulation emphatically correlated with CK19 inspiration (p < 0.05). Twelve of the 14 vimentin showing HCCs were CK19 positive, 7 of the CK19 tumors were vimentin negative (Table 2) (Figure 1). At the point when hepatocellular carcinomas were assembled by CK19 articulation; 20 (49%) of them were CK19 positive and 21 (51%) were CK19 negative.

**Table 1** e-cadherin expression in CK19 positive HCCs.

| Table 1 e eacherni expression in extra positive frees. |                   |
|--|-------------------|
| e-cadherin   | CK19 positive HCC |
| Strong   | 0/8 (0%)          |
| Homogeous  | 1/10 (10%)        |
| Heterogeous  | 13/17 (76.5%)     |
| Negative   | 6/6 (100%)        |

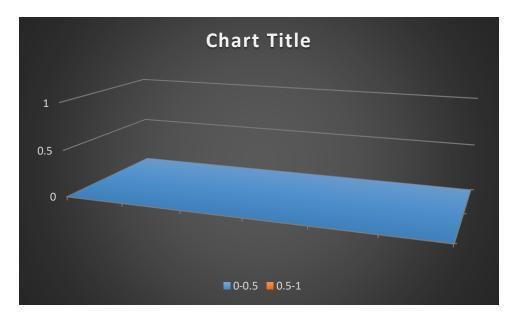

**Table 2:** vimentin expression in CK19 positive HCCs.

| Vimetin  | CK19 positive HCC |
|----------|-------------------|
| Positive | 12/14 (88.7%)     |
| Negative | 7/27 (25.9%)      |

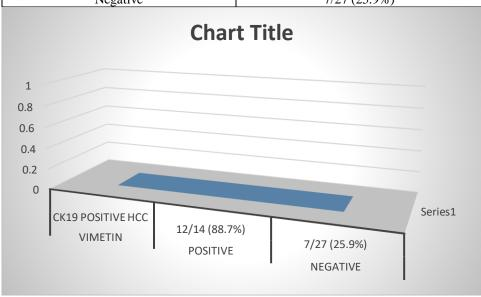

#### **DISCUSSION:**

Hepatocellular carcinoma (HCC) is a poor prognostical tumor. It is the third driving reason for malignant growth mortality around the world. The regular foundational treatment procedures are inadequate and following careful resection exceedingly repeat. Ongoing examinations show that, the actuation of the EGF-EGFR flagging pathway by instigating CK19 articulation, is related with the

advancement of CK19-positive HCC and the EGF-prompted increment in proliferative capacities and obtrusive properties of HCC may represent the poor anticipation of the patients [16, 17, 21]. The epithelial-determined tumor cells change their phenotype to an increasingly crude mesenchymal phenotype and ensnared EMT in disease movement and the loss of E-miscreant articulation and the nearness of vimentin are significant factors in EMT [5,9-14]. A few

investigations have exhibited positive immunoexpression of cytokeratin (CK) 19 in HCC, and CK19-positive HCC has a high metastatic potential, which is additionally connected with a poor prognosis [18,19,20]. Ongoing reports were proposed EMT, the misfortune articulation of E-lowlife and addition of vimentin, is a basic factor, by assuming a key job in the movement of tumor intrusion and metastasis, occurrence in early repeat after medical procedure in a few dangerous carcinomas, including HCC [11, 15, 22-24]. In our examination the connection between the CK19 energy and EMT may propose that those tumors are started structure ancestor cells. Past examinations involved that both the CK19 positive HCCs and the HCCs having diminished articulation of E-creep and addition vimentin articulation have poor guess with expanded danger of repeat and metastasis. In typical human liver, hepatocytes express CK8 and CK18, while biliary epithelial cells express CK7 and CK19 (25). Our investigation recommended that EMT might be connected with the inception of the HCCs. The tumors began from begetter cells may have higher EMT; this might be connected with the carcinogenesis of this HCC subtype. Hepatic begetter cells, then again, express markers explicit for both hepatocytes and biliary epithelial cells. Some HCC can express CK19, the marker explicit for biliary epithelial cells [18, 19, 26-27]. These predictable discoveries proposed that some HCC may begin from hepatic ancestor cells, rather than hepatocytes straightforwardly, however hepatic forebear cells which express CK19 [14, 25, 27]. As the traditional foundational treatment techniques are ineffectual in HCC, late investigations are attempting to discover new prescriptions. Despite the fact that HCC remains a promising focus for hostile to EGFR treatments, determination criteria's are vague. Late investigations show that the initiation of the EGF-EGFR flagging pathway is related with the advancement of CK19-positive HCC, and the EGFprompted increment in development capacities of HCC may represent the poor forecast of the patients [28]. Further examinations about the carcinogenesis, in chose gathering of HCCs most likely began from ancestor cells, EGFR rivals in treatment might be a promising decision. E-cadherin is observed to be both prognostic and prescient of erlotinib treatment results and a marker that recognized a subset of patients not the same as the individuals who have expanded EGFR protein articulation and EGFR duplicate number.

## **REFRENCES:**

Libbrecht L, Desmet V, Van Damme B, Roskams
 Epithelial to Mesenchymal Transition is

- Associated with Shorter Disease-Free Survival in Hepatocellular Carcinoma. The immunohistochemical phenotype of dysplastic foci in human liver: correlation with putative progenitor cells. *J Hepatol.* 2000; 11: 76-84.
- Yamamoto T, Uenishi T, Ogawa M, Ichikawa T, Hai S, Sakabe K, Tanaka S, Kato H, Mikami S, Ikebe T, Tanaka H, Ito S, Kaneda K, Hirohashi K, Kubo S. Immunohistologic attempt to find carcinogenesis from hepatic progenitor cell in hepatocellular carcinoma. *Dig Surg.* 2005; 11: 364-370.
- 3. Lee CW, Kuo WL, Yu MC, Chen TC, Tsai CN, Lee WC, Chen MF. The expression of cytokeratin 19 in lymph nodes was a poor prognostic factor for hepatocellular carcinoma after hepatic resection. *World J Surg Oncol*. 2013; 11: 136.
- Yoneda N, Sato K, Kitao A, Ikeda H, Sawada-Kitamura S, Miyakos M, Harada K, Sasaki M, Matsui O, Nakanuma Y. Epidermal growth factor induces cytokeratin 19 expression accompanied by increased growth abilities in human hepatocellular carcinoma. *Lab Invest* 2011; 91: 262-272
- 5. Wang G, et al. comparison of Twist and E-cadherin protein expression in primary non-small-cell lung carcinoma and corresponding metastases. *Eur J Cardiothorac Surg.* 2011; 39(6): 1028-32.
- 6. Kim DY, Joo JK, Park YK, et al. E-cadherin Expression in early gastric carcinoma and correlation with lymph node metastasis. *J Surg Oncol*. 2007; 96: 429-435.
- 7. Van Oort IM, Tomita K, van Bokhoven A, et al. The prognostic value of E-cadherin and the cadherin-associated molecules alpha-, beta-, gammacatenin and P120ctn in prostate cancer specific survival: A long-term follow-up study. *Prostate*. 2007; 67: 1432–1438.
- 8. Zheng G, et al. Disruption of E-cadherin by matrix metalloproteinase directly mediates epithelial-mesenchymal transition downstream of transforming growth factor-beta1 in renal tubular epithelial cells. *Am J Pathol*. 2009; 175(2): 580-91
- 9. Soini Y, et al. Transcription factors zeb1, twist and snai1 in breast carcinoma. *BMC Cancer*. 2011; 11: 73.
- 10. Behrens J, et al. Dissecting tumor cell invasion: epithelial cells acquire invasive properties after the loss of uvomorulin-mediated cell–cell adhesion. *J Cell Biol.* 1989; 108(6): 2435-47.

- 11. Thiery JP, et al. Epithelial-mesenchymal transitions in development and disease. *Cell*. 2009; 139(5): 871-90.
- 12. Myong NH. Loss of E-cadherin and acquisition of vimentin in epithelial-mesenchymal transition are noble indicators of uterine cervix cancer progression. *Korean J Pathol*. 2012; 46(4): 341-8
- 13. Li LP, et al. Subcellular proteomics revealed the epithelial-mesenchymal transition phenotype in lung cancer. *Proteomics*. 2011; 11(3): 429-39.
- 14. Soltermann A, et al. Prognostic significance of epithelial-mesenchymal and mesenchymal-epithelial transition protein expression in non-small cell lung cancer. *Clin Cancer Res.* 2008; 14(22): 7430-7.
- Yang Fei, MSc, Xu-Shun Liu, MSc, Feng Wang, MSc, Wei Wang, MSc, Sheng-Li Liu, MSc. Ecadherin Expression in Normal and Abnormal Tissue Specimens From Patients With Pancreatic Carcinoma. *Science*. 2010 August; 41(8): 473-77.
- 16. van Zijl F, et al. A human model of epithelial to mesenchymal transition to monitor drug efficacy in hepatocellular carcinoma progression. *Mol Cancer Ther.* 2011; 10(5): 850–60.
- 17. Yi ZY, et al. Vascular endothelial growth factor receptor-1 activation mediates epithelial to mesenchymal transition in hepatocellular carcinoma cells. *J Invest Surg.* 2011; 24(2): 67-76.
- 18. Kim J, et al. Epithelial-mesenchymal transition gene signature to predict clinical outcome of hepatocellular carcinoma. *Cancer Sci.* 2010; 101(6): 1521-8.
- 19. Xiaolu Z, Huijun Z, Wei W, Shu Z, Yixin Z, Guoxin M. Abnormal expression of EMT-related proteins, S100A4, vimentin and E-cadherin, is correlated with clinicopathological features and prognosis in HCC. *Med Oncol* 2014; 31: 970.
- Yoneda N, Sato Y, Kitao A, Ikeda H, Sawada-Kitamura S, Miyakoshi M, Harada K, Sasaki M, Matsui O, Nakanuma Y. 4,448.indd 2360 2014/8/20 20: 28: 46 Epidermal growth factor induces cytokeratin 19 expression accompanied by increased growth abilities in human hepatocellular carcinoma. *Laboratory Investigation* 2011; 91: 262-272.

- 21. Berasain C, Latasa MU, Urtasun R, Goñi S, Elizalde M, Garcia- Irigoyen O, Azcona M, Prieto J, Ávila MA. Epidermal growth factor receptor (EGFR) crosstalks in liver cancer. *Cancers* 2011; 3: 2444-2461.
- Uenishi T, Kubo S, Yamamoto T, Shuto T, Ogawa M, Tanaka H, Tanaka S, Kaneda K, Hirohashi K. Cytokeratin 19 expression in hepatocellular carcinoma predicts early postoperative recurrence. *Cancer Sci* 2003; 94: 851-857.
- 23. Wu PC, Fang JW, Lau VK, Lai CL, Lo CK, Lau JY. Classification of hepatocellular carcinoma according to hepatocellular and biliary differentiation markers. *Clinical and biological implications AmPathol* 1996; 149: 1167-1175.
- 24. Ding SJ, Li Y, Tan YX, Jiang MR, Tian B, Liu YK, Shao XX, Ye SL, Wu JR, Zeng R, Wang HY, Tang ZY, Xia QC. From proteomic analysis to clinical significance: overexpression of cytokeratin 19 correlates with hepatocellular carcinoma metastasis. *Mol Cell Proteomics* 2004; 3: 73-81.
- 25. Roayaie S, Minguez B, Sole M, Battiston C, van Laarhoven S, Fiel MI, Di Feo A, Hoshida Y, Yea Y, Toffanin S, Ramos A, Martignetti JA, Mazzaferro V, Bruix J, Waxman S, Schwartz M, Meyerson M, Friedman SL, Llovet JM. Pivotal role of mTOR signaling in hepatocellular carcinoma. *Gastroenterology* 2008; 135: 1972-1983.
- 26. Onder TT, Gupta PB, Mani SA, Yang J, Lander ES, Weinberg RA. Loss of E-cadherin promotes metastasis via multiple downstream transcriptional pathways. *Cancer Res.* 2008; 68(10): 3645-54.
- 27. Nakagawaa H, Hikibac Y, Hirataa Y, Font-Burgadab J, Sakamotoc K, Hayakawaa Y, Taniguchib K, Umemurab A, Kinoshitaa H, Sakitania K, Nishikawad Y, Hiranoa K, Ikenouee T, Ijichia H, Dharb D, Shibataf W, Akanumac M, Koikea K, Karinb M, Maedaf S. Loss of liver E-cadherin induces sclerosing cholangitis and promotes carcinogenesis. *Proc Natl Acad Sci USA* 2014; 111(3); 1090–1095.
- 28. Yamada S, Okumura N, Wei L, Fuchs BC, Fujii T, Sugimoto H, Nomoto S, Takeda S, Tanabe KK, Kodera Y. *Ann Surg Oncol* 2014; 21: 3882-3890.