

CODEN [USA]: IAJPBB ISSN: 2349-7750

INDO AMERICAN JOURNAL OF PHARMACEUTICAL SCIENCES

Available online at: http://www.iajps.com

Research Article

THE USE OF TITANIUM MESH IN GUIDED BONE REGENERATION

¹Dr Sidra Khurshid, ²Dr Mehak Ayesha, ³Dr Amina Naz, ⁴Dr Romana Afridi, ⁵Dr Nabeel Naeem Baig

^{1,2,4,5}Ameen Medical and Dental Centre Karachi, ³Karachi Medical and Dental College.

Article Received: March 2019 **Accepted:** April 2019 **Published:** May 2019

Abstract:

A number of strategies are already recommended for the bone regeneration in clientele with atrophic ridges. Presently, GBR symbolizes the paragon, as well as it provides acquiring adequate bone quantities for just about any proper implant-prosthetic rehabilitation. The basic object of this study is to execute a specialized investigation about the Titanium Meshes utilization in in GBR, as well as relating to the function we inclined fifty-three patients of Ameen Medical and Dental Centre Karachi., in an effort to examine the stability in the treatment, the regrowth acquired, along with some outages.

Moreover, we intend to examine the achievements and also rate of survival belonging to the implanted augmentations as mentioned above fifty-three patients. The basic concern of the patients is perpendicular or even crosswise re-formation with all the alveolar ridge operating the grids of titanium, in affiliation or perhaps not through biomaterials, prior to concurrently with the placement of implant. This analysis contains comprehensive fifty-three patients, males were thirty-four and females were nineteen. Titanium grids in collaboration through autogenous bone had been applied as part of two instances, five in combination through a combination of autogenous bone and bone replacements. As a whole rate of success and survival of implants have been 98.3% and 85.25%, respectively. As per conclusion the study reveals exactly how the utilization of Titanium Mesh exemplified a foreseeable technique towards the reclamation of complicated atrophic places.

Keywords: Bone augmentation, Bone resorption, Dental implants, Guided bone regeneration, Titanium mesh.

Corresponding author:

Dr Nabeel Naeem Baig,

Ameen Medical and Dental Centre Karachi.



Please cite this article in press Nabeel Naeem Baig et al., **The Use Of Titanium Mesh In Guided Bone Regeneration.**, Indo Am. J. P. Sci, 2019; 06(05).

INTRODUCTION:

The first condition to achieve achievement in implant treatment therapy is insert features into suitable bone tissue amounts: in reality, the current presence of inadequate bone tissue quantities adversely has an effect on prognosis that is long-term enhancement emergency. Today, directed bone tissue regeneration presents the standard that is gold bone tissue regeneration for implant position and is also the quintessential recorded approach in books. The biological angles by which this system relies are derived from GTR of periodontal structures, expressed when it comes down to time that is first Nyman in 1980. A mechanized safeguard in the clog is carried out simply by using a shield membrane layer permitting the movement and growth of osteoprogenitor tissues in order to protect against tissue that is soft of the problem.

Membranes must have some faculties for example biocompatibility. tissues integration, selectivity, and perhaps, room ability that is making reported generally from inside the books. The shield walls include separated into two kinds: nonrestorable and absorbable. The non-restorable walls include PTFE (widened or density that is high and titanium interlock. Titanium meshes can be used for her effect that is space-making and from the usage of grafting materials. Plus, the coverage speed of titanium meshes is leaner than compared to PTFE walls, of course, if the coverage does occur, it is far from important to pull right away the interlock because the pore build permits proper supply that is vascular the root structures without interfering making use of the circulation of blood, and moreover, the possibility of awesome problems was bad.

Titanium meshes were first introduced for restoring large osseous maxillofacial defects and were secondarily proposed for osseous restoration of deficient edentulous maxillary ridges. The use of Titanium meshes was re-encouraged by von Arx et al. (1996), who presented 'the TIME technique', characterized by the use of micro titanium augmentation mesh specifically designed for augmentation of ridge defects. Von Arx et al. presented positive results for localized alveolar ridge

augmentation prior and simultaneously to implant placement. The purpose of this study is to perform a research about the use of titanium meshes in Ameen Medical and Dental Centre Karachi on 53 patients, during bone regeneration techniques in order to evaluate the success rate of the procedure, survival and success rate of implant, and the predictability of this surgical technique.

MATERIAL AND METHODS:

It's a descriptive longitudinal study in which we included a total of 53 patients for alveolar ridge reconstruction treatment for implant placement purposes. A total of 53 dental implants were included in the study. Patients were healthy, non-smoking, with no systemic or local contraindication to intraoral surgery and implant placement. Included were patients that had maxillary or mandibular atrophy secondary to tooth loss, periodontal disease or trauma. All the patients were treated with the same surgical and prosthetic protocol.

- Patients ages are between 25 to 35 years.
- Both genders (males and females) are also included.
- Case sets customers have come included
- Patients with intense smoking history (>10 sig/day) or customers using past leading systemic disorders (for example cyst or congenital malformation) comprise excluded.
- The minimal follow through time is 6 months.
- The regrowth with bone tissue block was omitted.
- Merely patient titanium that is using were integrated, removing all the other kinds of membranes (resorbable or non-resorbable)

Initial Therapy:

Before surgery, partly edentulous customers were given the proper dental health information and hygiene treatment that is oral. The patients demonstrated proper plaque control at the end of the initial therapy, before starting the surgical procedures. All patients underwent radiographic exams prior to surgery, for example as one of the radiographs of the patient mentioned in Figure 1 and 2 below:

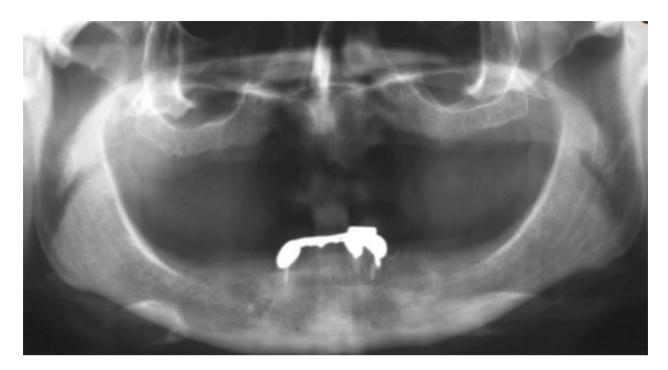

Figure 1

Procedure of Surgery:

The medical treatments happened to be sang under regional anaesthesia, like a pre-operative rinsing in the cavity that is oral a 0.2% Chlorhexidine antiseptic option, and perioral facial skin disinfection with benzalkonium chloride. a therapy that is antibiotic 60 minutes before surgical procedure was actually sang, with 2g of amoxicillin-clavulanate. Regional infiltration anaesthesia was applied with mepivacaine chlorhydrias. Next 4 milligrams of dexamethasone were actually inserted in to the muscle groups all over site that is surgical lower post-operative puffiness.

A mid-crestal horizontal incision was made, with oblique publishing cuts where demanded, so that you can mobilize a flap that is full-thickness. The flap was actually very carefully increased through the palatal/lingual and buccal facet of the ridge that is alveolar separating the neurovascular package so that you can conserve these vessels. Most of the granulation tissues was actually taken out of the bone that is cortical. In every cover, intra-surgical examination affirmed a narrow alveolar ridge with inadequate crest distance and top for best implant placement that is dental. Perforations in to the marrow room comprise sang making use of round that is small burs to improve vascularization in the graft and mobile colonization through the bone tissue marrow. The bone that is autologous was actually

collected from intraoral parts, for instance the tuber maxillae, the symphysis, the mandibular muscles, in addition to retromolar pad area, making use of trephine burs and safe-scrapers.

The autologous bone graft was actually collected from intraoral parts, for instance the tuber maxillae, the symphysis, the body that is mandibular and the retromolar pad area, making use of trephine burs and safe-scrapers. A 0.2 mm-thick Titanium mesh was actually cut and modified with the medical problem to have a bone contour that is proper. The Titanium interlock was actually designed keeping away from razor- sharp borders so that you can protect against tissue that is soft or coverage. The minimal distance through the periodontium in the teeth that are neighbouring 1.5 mm so that you can protect against feasible infiltrations by using the gingival sulcus. The disorders comprise filled up with autogenous bonechips blended with DBBM wearing a 1:1 proportion, in order the inadequacies comprise entirely brimming, recreating just the right quantity of bone tissue for following placement that is implant. The Ti-mesh ended up being positioned on top of the graft and solved with the palatal/lingual and buccal walls that are bony cortical screws on every area avoiding any micro-movement as previously mentioned in below.

Periosteal horizontal releasing cuts followed closely by higher grip comprise sang if required, to mobilize the buccal flap and acquire the passive closing important to protect against dehiscence and exposure that is ti-mesh. a layer that is double was actually used with horizontal bed mattress and unmarried stitches choosing a 3-0 Vicryl suture along with a 2-0 and 4-0 cotton suture, to secure the overlapping periosteal portion in the palatal/lingual and buccal flaps.

Medicines given for post-operative need of the client provided 1 grams of Augmentin twice daily for 6 periods along with a 0.2% Chlorhexidine mouthwash that is digluconate option 1min 3 x a-day for the very same period, beginning a single day following the surgical procedure. An orthopantomography was actually following the surgical procedure. The sutures happened to be got rid of after 12 period. A couple weeks after, short-term prostheses comprise sent applications for the period that is healing.

Implant Placement and Prosthetic Procedure:

After a 6-month healing period, each client underwent the next step that is surgical get rid of the Titanium mesh and set implants that are dental a prosthetically directed situation because of the recently established bone tissue. No complications occurred during the 6-month healing period from a clinical and radiological point of view. A horizontal incision was performed and a full-thickness flap was reflected to uncover and remove the under local anaesthesia obtained with mepivacaine chlorhydria injections Titanium mesh. During surgical procedure, no medical signs and symptoms of inflammatory reaction all over Ti-mesh comprise located, in addition to grid was actually completely connected to the recently established bone tissue beneath. Brandnew bone tissue creation was actually seen answering the space that is entire the Ti-mesh, as well as over the Ti-mesh in some areas. The enhancement internet comprises cooked according to research by the maker's information, in addition to accessories comprise positioned, reaching the proper stability that is primary.

implant i lacement and i rostnetic i roce

_	_	_			
п	Γ_{α}	ւե	. 1	_	
	12	ш) I	е.	

Evaluation of vertical and horizontal bone regeneration with Ti-mesh											
Pt. gender	Number of patients	Average age of patient	Type of augmentation	Type of bone graft	Avg. bone loss	Follow up	Mean Success percentage				
Male	34 (64.8%)	32 yrs	Vertical and horizontal	Autogenous	0.7 mm	6 months (initial)	96%				
Female	19 (35.2%)	29 yrs			0.9 mm		94%				

All implants achieved successful integration after a healing period of 6 months. Medical examination confirmed no signs and symptoms of difficulties in addition to radiographs that are panoramic no proof peri-implant radiolucency. a thickness that is partial was actually sang to locate the implants in addition to treatment abutments comprise positioned as

previously mentioned in Figure 8. In partly edentulous customers, short-term crowns comprise positioned after having a healing that is 3-week and comprise leftover in situ for a few months so that you can adjust and position comfortable tissues shape and profile. All covers comprise revived through a restoration that is fixed change the missing out on

teeth. showed in Figure 2 and 3.

Figure 2

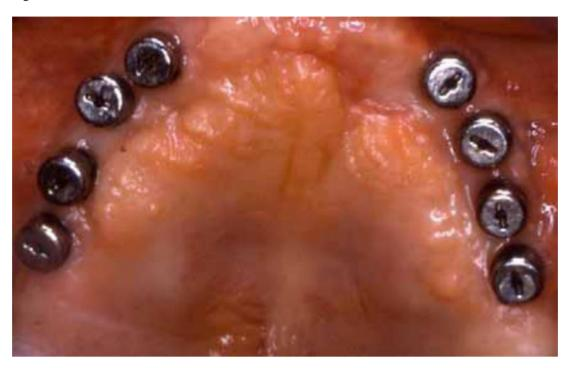

Figure 3

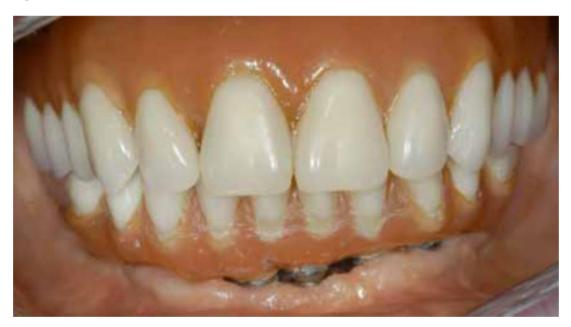

RESULTS:

A total of 53 patients, 34 males, and 19 females, underwent in Ameen Medical and Dental Centre Karachi, maxillary or mandibular alveolar ridge

regeneration by means of Titanium mesh and particulate bone graft that is autogenous. disorders varied coming from a at least a person to at the most four teeth. The healing that is postoperative

uneventful in 48 customers, with neither biggest difficulties nor dropouts. In 5 patients, very early Titanium coverage after 4 several months' treatment was actually maintained with chlorhexidine mouthwash wash for just two several months. Closing in the tissue that is soft taken place following the medication.

The Titanium appeared to be surrounded by a dense connective tissue without any clinical signs of inflammation at the re-entry procedure. The tools seemed to comply with the recently established structures, and, after their particular reduction, a whitish tissue that is soft current below; this tissues was actually very carefully got rid of through a curette, and it also was actually seen that the room according to the grids was actually entirely brimming by tissues together with the macroscopic attributes of recently established bone tissue.

The grafts came out really preserved and included in the bone that is native. No residual bony defects were observed and a significant increase of the alveolar width and height was found in all patients, allowing the placement of submerged dental implants from a clinical point of view. The time that is mean the reconstructive methods in addition to re-entry surgical procedure was actually a few months. The bone grafting process was actually 100% and, undoubtedly, re-grafting was actually never ever expected. The quantity and placement in the dental care implants relied throughout the account of regenerated bone tissue in addition to further restoration that is prosthetic. From inside the mandibular bone tissue, nothing in the places with decreased bone tissue weight comprise regarded for implant position to be able to protect against feasible cracks as a result of implant site preparation that is dental.

The retrospective evaluations as previously mentioned in Table 1, a mean peri-implant bone tissue reduction in 1.743 mm (expectations Deviation [S.D.] 0.567) throughout the mesial area and 1.913 mm (S.D. 0.710) throughout the distal area, received computing the exact distance amongst the top of implant mind in addition to basic bone-implant contact that is visible. The emergency and rate of success at most follow-up that is recent 100%.

DISCUSSION:

A sufficient volume and quality of alveolar bone ought to be current at possible enhancement individual internet, to be able to verify a foreseeable outcome that is long-term regards to visual appeals and features. In the past age, numerous method have been designed to replace a bone that is adequate whenever alveolar ridges commonly appropriate the keeping of dental care implants. A few procedures that are reconstructive accessible to build both peak and distance. Grafting resources readily available integrate both block-graft and particulate paperwork. In bone tissue enlargement, it really is suitable for bone-grafting resources to get resorbed at a speed that is same bone tissue creation, to be changed of the bone tissue. But, it is sometimes complicated in order to maintain a bone that is ideal whenever bone-grafting resources include resorbed more quickly as compared to speed of bone tissue creation.

Autologous only bone tissue grafts have-been trusted and expressed; but, whenever a load that is external used, these grafts are said to perform into considerable resorption. Greater outcomes become found whenever a bone that was autogenous is blended with DBBM. Boyne et al., contrasting autogenous iliac bone tissue through a 1:1 autograft and DBBM mix, receive significantly less bone tissue top decline in the graft that is mixed.

Simion et al. wearing a medical and study that is histological that DBBM goes through most sluggish resorption and replacement with brand-new bone tissue, giving support to the usage of DBBM wearing a 1:1 mixing with autogenous bone tissue potato chips to be composite graft for straight ridge enlargement of atrophic ridges making use of GBR method. Directed bone tissue regeneration is now used in the treating of localized ridge enlargement, according to the notion of the membrane layer to be barrier that is physical to attenuate resorption in the grafted bone. This is exactly made use of avoiding the attack of fighting for non-osteogenic tissue that is soft through the mucosa in order to secure the autografts against resorption during treatment.

There have been two forms of the membrane layer: non-resorbable and resorbable. Resorbable membranes keep bone-grafting resources constantly in place which will help prevent tissue invasion that is soft. Buser et al. combined the membrane layer techniques and bone tissue grafts and reported significantly less bone tissue resorption, most likely because of its effect that is protective during.

Antoun et al. compared to two bone tissue enlargement methods envisaging a best graft possibly alone or connected with a membrane layer and determined that the membrane layer people practiced notably less resorption as compared to group that is

graft-alone.

CONCLUSION:

This conclusion has been preliminarily confirmed in a recent study by Cordaro *et al.*, which revealed an over 40% decrease in vertical augmentation between bone implant and grafting installation, a few months after, whenever grafted internet are not covered. This indicates affordable to guard the graft from getting around and turn encapsulated in stringy tissues. Taking into consideration the risk that is low of mucosal dehiscence, resorbable walls include outstanding with respect to control; but, some difficulties have-been expressed from inside the medical applying of the directed bone tissue regeneration techniques:

- 1) Soft tissue dehiscence with subsequent membrane exposure;
- 2) Membrane displacement during wound closure;
- 3) Lack of stiffness causing membrane collapse during healing and therefore reducing the space needed for bone regeneration;
- 4) Complete blockage of the periosteal blood supply by ingrowth of the angiogenic cells, resulting in slow healing.

The possibility of early coverage of widened membranes is just a downside and, in truth, very early membrane layer reduction was connected with a more compact earn in bone tissue levels. The predictability of directed bone tissue regrowth was somewhat jeopardized by problems of membrane layer internet, in addition to storage in the profile shouldn't be predicted. A directed bone regrowth technique should be used in preferably issues wherein the prognosis could possibly be boosted by, but wouldn't be influenced by, using a membrane layer. The medical means of alveolar ridge enlargement for enhancement position has become customized together with the introduction in the membrane that is non-resorbable in order to prevent membrane layer failure while increasing auto-generating capabilities in the bone tissue in non-space-making issues, thus enhancing the medication end result predictability in the therapy.

REFERENCES:

- Simion M, Trisi P, Piattelli A. Vertical ridge augmentation using a membrane technique associated with osseointegrat-ed implants. Int J Periodontics Restorative Dent. 1994;14: 497– 511.
- 2. Mish CE. Contemporary implant dentistry. St Louis Mosby-Year Book. 1993:427–31.
- 3. Engelke WG, Diederichs CG, Jacobs HG. Alveolar recon-struction with splitting

- osteotomy and microfixation of im-plants. Int J Oral Maxillofac Implants. 1997;12: 310–6
- Jensen OT, Cockrell R, Kuhike L, Reed C. Anterior maxil-lary alveolar distraction osteogenesis a prospective 5-year clinical study. Int J Oral Maxillofac Implants. 2002;17: 52–68
- Uckan S, Dolanmaz D, Kalayci A. Distraction osteogenesis of basal mandibular bone for reconstruction of the alveolar ridge. Br J Oral Maxillofac Surg. 2002;40: 393–9.
- 6. Brocard D, Duffort JF, Jacquet E, et al. Bioabsorbable mate-rials for guided bone regeneration prior to implant placement and 7-year follow-up Report of 14 cases. J Periodontol. 2001;72: 257–64
- 7. Jovanovic SA, Tinti C, Benfenati SP. Longterm evaluation of osseointegrated implants inserted at the time or after vertical ridge augmentation. A retrospective study on 123 implants with 1-5 year follow-up. Clin Oral Implants Res. 2001;12: 35–45
- 8. Buser D, Dula K, Hirt HP. Lateral ridge augmentation using autografts and barrier membranes a clinical study with 40 partially edentulous patients. J Oral Maxillofac Surg. 1996;54: 203–9
- 9. Schwartz-Arad D, Levin L. Intraoral autogenous block onlay bone grafting for extensive reconstruction of atrophic maxil-lary alveolar ridges. J Periodontol. 2005;76: 636–41
- 10. Hurley L, Stinchfield F, Bassett A, Lyon W. The role of soft tissues in osteogenesis. An experimental study of canine spine fusions. J Bone Joint Surg Am. 1959;41A:1243
- 11. Simion M, Dahlin C, Trisi P, Piattelli A. Qualitative and quantitative comparative study on different filling materials used in bone tissue regeneration a controlled clinical study. Int J Periodont Restor Dent. 1994;4:198–215
- 12. Hurzeler MB, Einsele F, Leupolz M, Schmitz HJ, Strub Jr. Bone augmentation using a synthetic bone graft in dogs. J Oral Rehabilitat. 1994;21: 373–82.