

CODEN [USA]: IAJPBB ISSN: 2349-7750

INDO AMERICAN JOURNAL OF PHARMACEUTICAL SCIENCES

Available online at: http://www.iajps.com Research Article

THE RELATIONSHIP OF VOMIITING WITH INTRACRANIAL TRAUMA IN MILD CASES OF HEAD INJURY

¹Dr. Nadeem Malik, ²Dr. Ayesha Muneer, ³Dr. Asma Majid

¹SMO, Holy Family Hospital, Rwp ²Punjab Medical College, Faisalabad ³WMO, THQ Hospital Gojra

Abstract:

Objective: "To determine the relationship between intracranial pathology and post-traumatic vomiting in patients with mild brain injury".

Study design: A descriptive cross-sectional study.

Location and duration: In the Emergency and Neurosurgery Outpatient Department of Services Hospital Lahore for one year duration from March 2017 to March 2018.

Methodology: The data were analyzed in relation to 206 consecutive patients who were admitted to the emergency and neurosurgery outpatient department of Services Hospital Lahore. The data were collected through non-probability suitability sampling. The features examined were brain findings with computed tomography and severity and presence vomiting post-traumatically.

Results: A total of 206 patients with mild head injury were included in our study. A total of 127 (61.7%) patients presented with vomiting after head trauma and 79 (38.3%) patients with no vomiting. 49 (23.8%) vomited once, and 78 (37.9%) showed vomiting multiple times. Vomiting was significantly more common in patients who have abnormal computed tomography. Abnormal computed tomography showed a rate of 66.7% and 51.5% of patients with normal computed tomography. Conversely, in patients with post-traumatic vomiting, 72.4% had abnormal computed tomography scans as compared to 58.2% had abnormal CT scans, and no vomiting was observed. The relationship between intracranial lesion and vomiting in CT was statistically significant; p = 0.035; OR = 1.886, 95% CI = 1.042-3.411.

Conclusion: Computed tomography has a significantly higher incidence of intracranial lesions in patients with post-traumatic vomiting. These results support the inclusion of the study in defective guidelines for the application of minor injuries to the head.

Key words: *mild head injuries, vomiting, computerized tomography of the brain.*

Corresponding author:

Dr. Nadeem Malik,

SMO, Holy Family Hospital,

Rwp



Please cite this article in press Nadeem Malik et al., **The Relationship of Vomiiting with Intracranial Trauma in Mild Cases of Head Injury.**, Indo Am. J. P. Sci, 2018; 05(12).

INTRODUCTION:

In the UK, the average emergency department receives approximately 5000 patients who have a head injury each year. In the first evaluation, mild injuries were classified in eight out of 10 with Glasgow coma scale score 13 or above. CT is the preferred tool for the detection of a hematoma. In the United Kingdom, this is usually used in patients with focal neurological signs, depressive consciousness or fractures of the skull. That's why the skull Radiography remains the primary screening tool in which hospitalization of patients should be done for an observation or advised a CT scan. All mild head trauma patients do not done with skull x-ray. Patient inclusion criteria is rely on guidelines given by the panel of neurosurgery department and mostly by the UK emergency services. Posttraumatic vomiting has been proved to be a feature of intracranial hematoma, but there is no obvious proof that this is an independent etiology and risk factor. Some studies are contemplating associating vomiting as a possible cause of intracranial injury and associating it with headache as an indicator of long-term acceptance and observation. Others have concluded that vomiting does not pose an additional risk to patients with normal consciousness. The aim of this study was to know whether the severity or presence of posttraumatic vomiting in patients with mild brain injury could predict the risk of intracranial injury.

MATERIALS AND METHODS:

This descriptive cross-sectional study was held in the Emergency and Neurosurgery Outpatient Department of Services Hospital Lahore for one year duration from March 2017 to March 2018.

The data were collected through non-probability suitability sampling. Patients of all ages and both

sexes, patients with traumatic brain injury, patients with GCS between 13 and 15 years, and patients with and without vomiting were included. Parents and their assistants were excluded from patients who did not consent to participate in the study, who had moderate or severe head trauma and had polymorphism.

After obtaining permission from the ethics committee of the hospital, all patients who met the criteria were included in the study. Informed consent was obtained in writing from relatives. During the first 24 hours of traumatic brain injury, all patients with GCS between 13 and 15 years of age were referred to the radiology department for a CT scan and were informed by the radiologist. All patients applied for evaluation and treatment in closed spaces. Family members were asked about vomiting, the presence and frequency of prophylaxis. Data were entered and analyzed using SPSS18. Descriptive statistics were used to calculate the mean, the standard deviation for age, the number of vomiting, and the GCS score.

Categorical variables included presence and vomiting intensity, the intracranial lesion on CT and anatomical findings, age group and gender. To this data Chi-square statistics were applied. Statistically, p <0.05 was accepted.

RESULTS:

A total of 206 patients with mild head trauma were included in our study. Computed tomography was performed in all patients without contrast and was abnormal in most patients. In 127 (61.7%) patients, vomiting after head trauma and 79 (38.3%) patients did not show vomiting. 49 (23.8%) vomited once, and 78 (37.9%) showed vomiting multiple times.

Table 1: GCS Score and number of vomiting episodes cross tabulation

Score	None	Single	Multiple	Total
GCS 13	16	18	26	60
GCS 14	8	0	6	14
GCS 15	55	31	46	132
Total	79	49	78	206

Although patients with lower GCS scores were prone to recurrent vomiting, this difference was not statistically significant; p = 0.061. (Figure 2, Table 1, 2)

Table 2: Chi-Square Tests

	Value	df	Asymp. Sig.(2 sided)
PearsonChi-quare	8.996(a)	4	.061
Likelihood Ratio	12.311	4	.015
N of Valid Cases	206		

A. 1 cells (11.1%) have expected count less than 5. The minimum expected count is 3.33.

Vomiting was significantly more common in patients who underwent abnormal computed tomography.

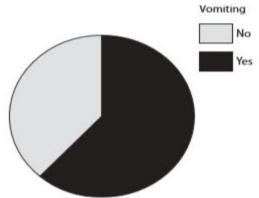

Figure 1: Pie graph showing post traumatic vomiting among the study group with head injury

The relationship between post-pneumatic vomiting and intracranial lesion detected on computed tomography was statistically significant; p = 0.035. (Table 3)

Table 3: Association of post traumatic vomiting and CT scan findings (Vomiting / CT scan findings Crosstabulation)

		CT scan findings						
	Abno	Abnormal CT		ormal CT	Total			
Vomiting								
Yes	92		35	5	127			
No	46	33		79				
Total	138	68		206				
Chi-Square Tests								
		Value	df	Asymp.Sig. (2-sided)	Exact Sig. (2-sided)	Exact Sig. (1-sided)		
Pearson Chi-Square		4.449(b)	1	.035				
Continuity Correction(a) 3.3		3.830	1	.050				
Likelihood Ratio		4.402	1	.036				
Fisher's Exact Test					.047	.026		
N of Valid Cases		206						

A. Computed only for a 2x2 table

Patients with abnormal computed tomography had a tendency to vomit repeatedly. Of 138 patients with abnormal computed tomography, 46 (33.3%) had vomiting, 38 (27.5%) had vomiting and 54 (39.1%) had recurrent vomiting. Of the 68 patients with normal computed tomography, 33 (48.5%) had vomiting, 11 (16.2%) had vomiting once, and

24 (35.3%) had recurrent vomiting. However, this difference did not reach statistical significance; p = 0.067. (Figure 3)

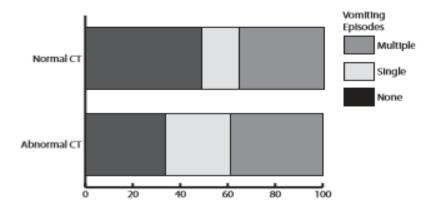

Figure 3: Stacked Bar graph showing association of severity of vomiting and CT findings

Patients with an abnormal CT scan had a risk of vomiting 1,886 times higher than those with a normal CT scan. (Table 3)

DISCUSSION

Cranial trauma is a common cause of medical evaluation in the ED (ED). Most of the patients with head trauma seen in the emergency departments due to minor head trauma and recover a negative result. Due to the absence of clear determinants of intracranial hemorrhage there are large differences in the medical application pattern for the examination and treatment of these patients. Vomiting is a common complaint in patients after head trauma, and many studies have arguments about the etiology of this symptom, a possible intracranial injury can be characteristic of the sign and is still a marker of lack of evidence independent of intracranial injury.

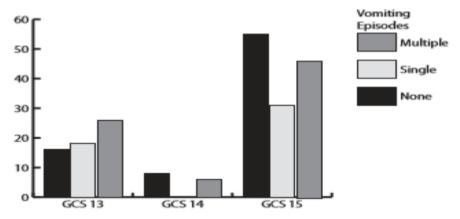

Figure 2: Clustered bar graph showing severity of post traumatic vomiting and GCS score of the study group (n-206)

We have done this research to evaluate vomiting as an indicator of intracranial injury after mild head trauma. Between moderate and severe head injuries, imaging requires a weaker level of awareness, but in cases of mild head injury we need other predictors that can help us decide the brain CT. In our study, vomiting was seen in 61.7% of the patients and 38.3% of the patients did not experience vomiting. Once vomiting was 23.8% and once 37.9%. Although patients with lower GCS scores were prone to recurrent vomiting, this difference was not statistically significant. Vomiting was significantly

more frequent in patients with abnormal computed tomography scans: 66.7% of patients with normal computed tomography and 51.5% of patients with normal computed tomography; p = 0.035; OR = 1295, 95%, C1 = 0.999-1.678. Our results complete previous observations that vomiting was a common symptom after cranial trauma in approximately 1 patient in 6 patients. This symptom was more common in children with intracranial lesions, but the opposite was not true; Most children (99%) had no anatomical abnormalities. However, a recent metaanalysis on the predictive effect of various clinical signs and symptoms concluded that vomiting was not an independent predictor of intracranial injury. Despite these findings, the history of post-traumatic vomiting is the basis for computed tomography screening, usually in patients admitted to the emergency department after head trauma. The exact mechanism of post-traumatic vomiting is not known, but it is suggested that the forces apply to the head as a result of trauma as a result of the trauma that can cause stress to the cutting and compression in the brainstem, causing the stimulation of the vomiting center is the region of activation of the adjacent chemo receptor of the reticular formation and postrema region of the lateral marrow. Historically, options for evaluation include a skull x-ray, computed tomography, and observation in the emergency room or hospital. CT is the imaging choice in patients with minor head trauma, although magnetic resonance (MR) is more sensitive to detect thin lesions. The question of how patients with head trauma should undergo screening has been controversial since the introduction of computed tomography (CT) in the early seventies. Two studies, based on clinical findings, have not indicated the required clinical findings of CT use in 96 percent of patients with abnormal CT, and none of the patients with abnormal CTDs detect none of the neurosurgery. Studies are required to develop guidelines based on clinical features after mild head trauma predicted that the likelihood of intracranial injury is high.

CONCLUSION:

Vomiting in Posttraumatic patients has significantly higher frequency of intracranial injury in the computerized tomography of the brain. These results support the inclusion of research in vomiting in guidelines for the treatment of small head injuries.

REFERENCES:

 Purkayastha, Abhishek, Neelam Sharma, Madakasira Sitaram Sridhar, and Dwivedi Abhishek. "Intramedullary glioblastoma

- multiforme of spine with intracranial supratentorial metastasis: Progressive disease with a multifocal picture." *Asian Journal of Neurosurgery* 13, no. 4 (2018): 1209.
- Nakano, Yukiko, Kohei Nakata, Sanae Shibata, Yasuhiro Heishima, Hidetaka Nishida, Hiroki Sakai, Hirohito Yano, and Hiroaki Kamishina. "Fluorescein sodium-guided resection of intracranial lesions in 22 dogs." *Veterinary Surgery* 47, no. 2 (2018): 302-309.
- 3. Nakano, Yukiko, Kohei Nakata, Sanae Shibata, Yasuhiro Heishima, Hidetaka Nishida, Hiroki Sakai, Hirohito Yano, and Hiroaki Kamishina. "Fluorescein sodium-guided resection of intracranial lesions in 22 dogs." *Veterinary Surgery* 47, no. 2 (2018): 302-309.
- Lee, Hyung-Joo, Youn-Jung Kim, Dong-Woo Seo, Chang Hwan Sohn, Seung Mok Ryoo, Shin Ahn, Yoon-Seon Lee, Won Young Kim, and Kyoung Soo Lim. "Incidence of intracranial injury in orbital wall fracture patients not classified as traumatic brain injury." *Injury* 49, no. 5 (2018): 963-968.
- 5. Ibañez Pérez De La Blanca, Ma Angustias, Enrique Fernández Mondéjar, Francisco Javier Gómez Jimènez, Jóse María Alonso Morales, Ma Dolores Quijano Lombardo, and Juan Luis Viso Rodriguez. "Risk factors for intracranial lesions and mortality in older patients with mild traumatic brain injuries." *Brain injury* 32, no. 1 (2018): 99-104.
- Porcelli, Tommaso, Francesca Sessa, Angela Caputo, and Domenico Salvatore. "Teriparatide replacement therapy for hypoparathyroidism during treatment with Lenvatinib for advanced thyroid cancer: a case report." Frontiers in endocrinology 9 (2018): 244.
- Arsalan, Nazeem, Leslie Morrison, Asad Ikram, Atif Zafar, Helen Kim, Jeffrey Nelson, and Blaine L. Hart. "Intracranial Hemorrhage in Familial Cerebral Cavernous Malformation: Clinical presentation vs. incidental MRI findings in the follow-up Imaging (P1. 237)." (2018): P1-237.
- 8. Li, Z., Zhou, C., Chen, G. and Bao, Y., 2018. Intracranial Rosai-Dorfman Disease Involving the Cavernous Sinus: A Case Report and Review of the Literature. *World neurosurgery*, 119, pp.249-255.
- 9. Singh, Sweta, Ashis Patnaik, Rabi N. Sahu, Sritam S. Jena, Sudipta Mohakud, and Suvendu Purkait. "Rare case of meningeal tuberculoma mimicking meningioma in term pregnancy and its management." *Surgical neurology international* 9 (2018): 178-178.

- Chen, Mingyu, Danqi Chen, Jian Xu, Ming Xu, and Ping Zhong. "Management of Solitary Intracranial Metastases of Differentiated Thyroid Carcinoma: 11 Pathologically Confirmed Cases and Systematic Literature Review." World neurosurgery111 (2018): e888-e894.
- 11. Jan, Kalimullah, Eraj Khursheed Khan, and Inamullah Khan. "An unusual biconvex epidural lesion: acutely presenting extraosseous intracranial Ewing's sarcoma." *Chinese Neurosurgical Journal* 4, no. 1 (2018): 31.
- 12. Hayashi, Satoru, Koji Hosoda, Yo Nishimoto, Motonobu Nonaka, Shinya Higuchi, Toshifumi Miki, and Masatoshi Negishi. "Unexpected intraabdominal hemorrhage due to segmental arterial mediolysis following subarachnoid hemorrhage: A case of ruptured intracranial and intraabdominal aneurysms." Surgical neurology international 9 (2018).
- Yang, Michael J., Ros Whelan, Jennifer Madden, Jean M. Mulcahy Levy, B. K. Kleinschmidt-DeMasters, Todd C. Hankinson, Nicholas K. Foreman, and Michael H. Handler. "Intracranial Ewing sarcoma: four pediatric examples." *Child's Nervous System* 34, no. 3 (2018): 441-448.
- 14. Mishra, Ajit, A. R. Prabhuraj, Dhananjay Bhat, B. N. Nandeesh, and Radhika Mhatre. "Intracranial Actinomycosis Presenting As A Parenchymal Mass Lesion: A Case Report And Review Of Literature." World neurosurgery (2018).
- Hammond, W.J., Lalazar, G., Saltsman, J.A., Farber, B.A., Danzer, E., Sherpa, T.C., Banda, C.D., Andolina, J.R., Karimi, S., Brennan, C.W. and Torbenson, M.S., 2018. Intracranial metastasis in fibrolamellar hepatocellular carcinoma. *Pediatric blood & cancer*, 65(4), p.e26919.