

PLATE LXIX. (*d*).

Colles' fracture, twenty-eight years ago; patient aged seventy. Fracture of ulnar styloid process; radius healed; deformity permanent.

PLATE LXIX.—TO ILLUSTRATE MR. J. LYNN THOMAS'S PAPER ON COLLES' FRACTURE.



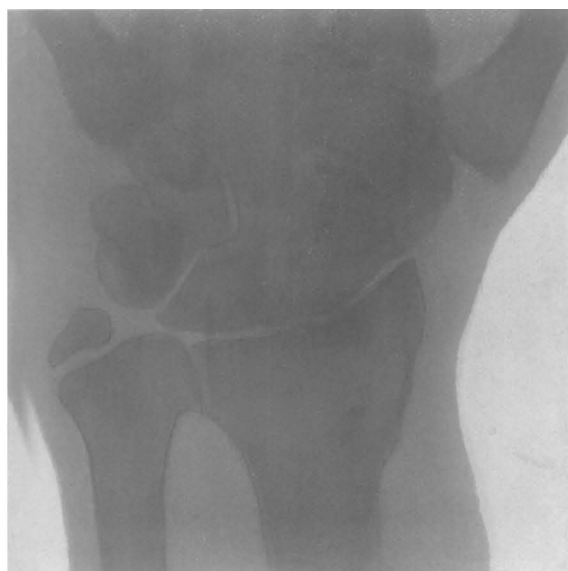

FRACTURE OF RADIUS AND ULNAR STYLOID.

*Radiographed by J. LYNN THOMAS, F.R.C.S.*

PLATE LXIX. (*d*).

(*“ Archives of the Roentgen Ray.”—Copyright.*)