he had had the scientific erudition and experience subject.

While empirical methods are sufficient in certain cases, many can only be touched by methods based on the special pathology of the disease. But whether or not empirical methods are efficient, it is the aim and object of scientific if one imagines what would be the result to medimedicine to investigate the laws of disease and the principles underlying empirical procedures, to the end that the art of treatment may have a rational foundation.

In advocating the introduction of psychopathology into the curriculum of medical schools I ought to state somewhat specifically the field which is intended to be covered. Without attempting to give a definite program, I would suggest the following as a tentative plan. classification is not strictly accurate but will serve

the purpose.)

Mental physiology. — Mechanism of memory, including physiological (unconscious) memories (spinal cord and ganglia). Meaning of the unconscious. Formation and conservation of unconscious complexes. Meaning of the subconscious and co-conscious. Integrative action of the nervous system. Habit formation. Emotion. Influence of psychical processes on the functions of the viscera (digestive, vasomotor, secretory, respiratory systems, etc.). Cenesthesia. Hypnosis (theory and phenomena). Suggestion. complexes.

Dissociations of the mind. — Anesthesia. Paralysis. Amnesia. Abstraction: Hypnoidal states. Sleep. Trance states. Fatigue. Subconscious ideas and their activity. Unconscious processes.

Abulia.

Syntheses. — Sensory automatisms (visual and auditory hallucinations). Paraesthesiae. Pain. Motor automatisms (spasms, contractures). Recurrent mental states. Obsessions. Impulsions. Fixed ideas. Unconscious mental Delusions. complexes and their influences. Dreams.

Special pathology. — Neurasthenia. Hysteria. Psychasthenia. Hypochondriasis. Phobias. Habit psychoses and neuroses. Mimiery. Psycholeptic attacks. Recurrent sensorimotor attacks. Amnesic states. Dissociated personality. Fugues. Tics.

Methods of examinations besides the ordinary clinical methods. — Psycho-analysis. Abstrac-Hypnoidization. Automatic Hypnosis. Writing. Psychogal-Artificial hallucinations. vanic tests. Word reaction tests.

Principles of psychotherapeutics based on psycho-

It has been decided to introduce such a course in Tufts College Medical School this year. This, I believe, will be the first attempt to give systematic instruction in this subject in a medical school. I regret that it will not be possible to

efficacy of suggestion (persuasion) in hypnosis if ogy, we should have the resources of a hospital at our disposal. Unlike other large cities, there is of clinicians like Forel and was master of his not a hospital in Boston which provides beds for even a neurological service (if we except the two (!) beds at the Massachusetts General Hospital and the Long Island Hospital). The difficulty of teaching psychopathology without the material which only a hospital afford will be appreciated cal education if our teachers of internal medicine and surgery were deprived of their hospital services. However, we propose to take the initiative, relying upon such opportunities for clinical material as may offer, and hoping that either the powers which determine the policies of our hospitals or some good philanthropist will soon provide wards or hospitals in the interest of patients and of medical science.

## Clinical Department.

CONGENITAL VARICES OF THE RIGHT LEG AND EXTERNAL GENITAL ORGANS.

BY HARRY W. GOODALL, M.D., BOSTON.

THE following case is of interest on account of its extreme rarity and the slight inconvenience caused by such a marked varicose condition.

Patient: Russian, twenty years old, laborer. Father, mother, two sisters and three brothers living and well. Father states that at birth the physician in attendance said the right arm was around the head. Instrumental delivery after considerable difficulty.

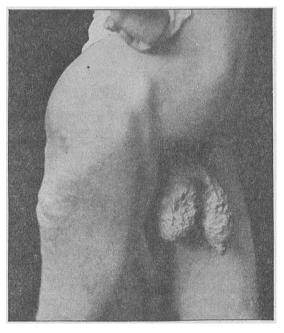

Fig. 1.

At time of birth the whole right side seemed paracarry out in full even such an incomplete program as I have outlined. This is owing to the lack of psychopathic wards to supply the clinical was unable to walk at the fourth year. At this time, and the was unable to walk at the fourth year. At this time, and the clinical was unable to walk at the fourth year. At this time, and the clinical was unable to walk at the fourth year. At this time, and the clinical was unable to walk at the fourth year. At this time, and the clinical was unable to walk at the fourth year. material. To adequately teach psychopathol-lafter taking the child to several clinics in Russia and

Germany, systematic massage was begun and the strength gradually increased, but the right side has never been as strong as the left. He walked with a

limp for a long time.

The extensive varicose condition described below was present at birth. The external genitals were very large. The father was told at the various clinics that the condition was so extensive operative treat-ment was inadvisable. When ten years old began to have pain in the right knee and was unable to walk. He was put to bed with the leg suspended for three months. Since then he has had no serious illness and no particular difficulty with the right side.

The patient came to the Boston Dispensary in

July, 1908, complaining of slight pain in the left hypochondrium. This was entirely relieved in five days. The varicose condition was discovered in the

course of the routine examination.

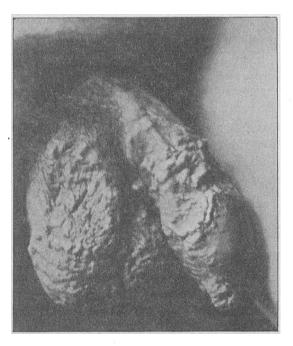

Fig. 2.

His own story is as follows: The external genitals have been as large, the varices as extensive and nearly as pronounced as long as he can remember. There is comparatively little discomfort from the condition. The whole right side is somewhat weaker than the left. Five years ago he worked as a messenger boy, and after walking all day the right side would feel tired. Could ride a bicycle all day without discomfort.

There has been a slight increase in the discomfort during the past two years. If he stands all day or gets very tired the right side drags somewhat and feels heavy. Any change in weather causes the vessels to enlarge considerably, accompanied by a heavy sensation and slight dragging pains. He has never been

obliged to wear a suspensory.

Physical examination: Well developed, muscular. Strength of arms and legs practically equal. Heart and lungs negative. Abdomen negative except in the region of the right iliac artery just above Poupart's ligament there appears to be a little more thickening of the tissues than on the left. No hemorrhoids. Rectal examination negative. Urine negative.

There is an extensive varicosity of the superficial

veins on the posterior surface of the thigh extending from the lower border of the gluteus maximus half way to the popliteal space, forming a venous tumor seven inches long and five inches wide, shown in outline in Fig. 1. From the lower portion of this mass a large varicose vein extends down the posterior surface of the leg, turning around the external mallcolus where it forms a second venous tumor practically covering the dorsum of the foot. A similar condition is present in the superficial veins of the external genitals, but is limited to the right half except at the very tip of the foreskin, where it entirely surrounds it. This condition is illustrated in Fig. 2 There is no varicocele.

The penis with foreskin measures eight inches in

length along the dorsum; the circumference just behind the glans is five inches. The scrotum is corre-

spondingly large.

The veins involved are the external saphenous of the leg, branches of the superficial hypogastric and obturator veins supplying the external genitals.

It is apparent that the pathological lesion must be local, as obstruction of a larger vein, such as the femoral, would show a more diffuse enlargement unless there is some anomaly present.

Holmes 1 reports a congenital varix of the genitals, but the case is not nearly as extensive as the one just described.

## ACUTE POLIOMYELITIS FOLLOWING TONSILLITIS.

BY KENDALL EMERSON, M.D., WORCESTER, MASS., Orthopedic Surgeon to the Memorial Hospital.

The following case of acute anterior poliomyelitis occurred so soon after a sharp attack of tonsillitis as to suggest the possibility of a common etiology.

R. K., a strong, healthy boy of eight, attended an allday picnic on May 30, 1908, getting very tired and later thoroughly wet in a shower. The following day he felt badly and went to bed early with a high fever and sore throat. He was slightly delirious during the night. June 1, his temperature was 104, pulse 120, tonsils swollen and showing bright red spots but no membrane, and cervical glands enlarged and tender. A culture of the throat showed a mixed infection with no diphtheria bacilli present. Further study was unfortunately not made of the culture. The boy showed rather extreme toxic symptoms for an ordinary tonsillitis. Under catharsis and a febrifuge he recovered promptly, however, and the next day was up, showing a normal temperature, practically no sore throat and, save that he tired easily and was cross and irritable, appeared about in his usual health.

June 5, five days after his tonsillitis, he complained in the evening of a curious tingling in his left hand. He slept well and there was no evidence of fever, though he was not seen by a physician.

June 6, he complained again about the tingling in his left hand and forearm and toward evening his head ached. He played hard during the day and there was no evidence of paralysis or weakness in the left arm.

June 7, the left shoulder ached and the headache became severe and extended down into the posterior cervical region. During the afternoon his head became retracted and he appeared feverish. Pain in the left arm was severe and the parents decided he had rheu-matism and sent for me. The boy was lying on his

<sup>1</sup> Tr. Path. Soc., 1864, vol. xv./p. 95.