

Available Online at http://www.bjbmr.org

BRITISH JOURNAL OF BIO-MEDICAL RESEARCH

Cross Ref DOI: <u>https://doi.org/10.24942/bjbmr.2017.165</u> Volu

Volume 01, Issue 04, Sept-October 2017

Review Article

Thrombotic Microangiopathic Haemolytic Anaemia: A Pathologic Abnormality Associated with Diverse Clinical Syndromes

Bhawna Gondwal

MSc Clinical Research, Dept. of Clinical Research, Amity Medical School, Amity University, Gurgaon.

ARTICLE INFO

Article History:

Received on 07th Sept 2017 Peer Reviewed on 21st Sept 2017 Revised on 16th October 2017 Published on 29th October 2017

Keywords: Bone marrow infiltration, Microangiopathic Anemia, Thrombotic microangiopathy, Thrombotic Thrombocytopenic Purpura.

ABSTRACT

A pathological process of microvascular thrombosis, microangiopathic hemolytic anemia and thrombocytopenia, with ischemia and infraction, affecting particularly kidney and brain is Thrombotic microangiopathy (TMA). Disseminated intravascular coagulation (DIC) is caused by severe infectious systemic inflammatory syndrome (SIRS). disease and Thrombotic microangiopathy (TMA) a rare but devastating disease, also known as microangiopathic hemolytic anemia (MAHA) in combination with thrombocytopenia and signs of organ damage. These pathological features are included in different clinical syndromes, such as hemolytic uremic syndrome (HUS), thrombotic thrombocytopenic purpura (TTP), and HELLP syndrome in pregnancy. Now comes to secondary TMA which can be triggered by many factors such as various drug, bone marrow transplantation, infections and malignant diseases.

Br J Bio Med Res Copyright©2017, **Bhawna Gondwal** et al. This is an Open Access article distributed under the terms of the Creative Commons Attribution 4.0 International License (http://creativecommons.org/licenses/by/4.0/), allowing third parties to copy and redistribute the material in any medium or format and to remix, transform, and build upon the material for any purpose, even commercially, provided the original work is properly cited and states its license.

INTRODUCTION:

A microangiopathic hemolytic anemia with elevation of lactate dehydrogenate and negative direct Comb's test thrombotic occlusion of the microvasculature leading to fragmentation of red blood cells and profound thrombocytopenia, are the results from which cause thrombotic microangiopathy results from and. Due to one disease entity, the constellation of clinical and laboratory cannot be find; rather, it represents a variety of underlying diagnoses¹⁻³. Diseases like Kasbah-Merritt phenomenon and stem cell transplantation which can be congenital or acquired, bacterial infections, medications, vascular or endothelial pathology are the major disease entities of TTP/HUS. Some of the thrombotic major causes of microangiopathy (TMA) is a term that describes pathological findings of microangiopathic hemolytic anemia

thrombocytopenia (MAHA), and thrombi. Formation microvascular of fibrin- and platelet-rich thrombi in microcirculation results in the beginning of TMA process. Due to optical treatment TMA, be identified quickly. Ischemia in caused due to brain is systemic microvascular aggregation of platelets⁴⁻⁵. Platelet -fibrin thrombi predominately include renal circulation in hemolytic uremic syndrome(HUS). Adult with major central neurological involvement are labeled as TTP. HUS and TTP, their essential diagnostic criteria are same. Autoimmune disease characterized bv vascular thrombosis. pregnancy both due complications .or to antiphospholipid antibodies is antiphospholipid syndrome(APS) disease. Protein that interact with phospholipids in APS is due to pathogenic autoantibodies⁶.

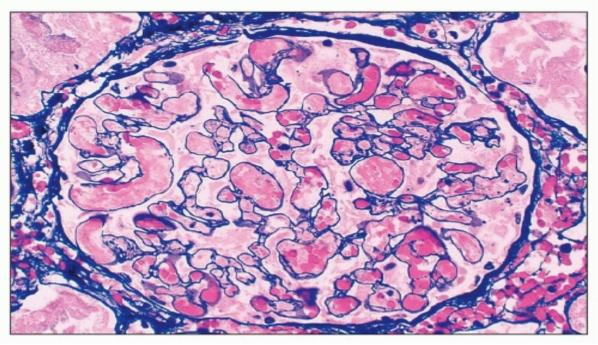

Source: https://abdominalkey.com/thrombotic-microangiopathies-2/

THROMBOTIC THROMBOCYTOPENIC PURPURA

The pentad of microangiopathic thrombocytopenia, hemolytic anemia, fever, renal compromise and neurological is known as Thrombotic thrombocytopenic purpura (TTP)⁷⁻⁸. The prevalence and

diversity of the disease has been increased due to diagnosis of thrombocytopenia and microangiopathic anemia, with or without ischemic organ damage, and not attributable to an alternate recognizable cause. Some entities like vacuities, infection, pregnancy, mediation or development of post-stem cell transplant take place in the term TTP (or secondary TTP) has also been used to refer to microangiopathic hemolytic anemia⁹. **HEMOLYTIC UREMIC SYNDROME** The most common subtype of HUS is Diarrhea-associated HUS (D+HUS). Most commonly caused by infection with Shigatoxin producing Escherichia coli O157

(STEC) and usually caused in children. The mean incidence of HUS in children under 18 years of age ranges from 0.28 to 0.71 cases per 100,000 persons. The disease has been reported between 0.85 and 1.87 cases per 100,000 children that is more common in those <5 years of age¹⁰⁻¹¹. Common cause of acute renal failure in children in the USA is due to D+HUS. Mortality ranges with the highest mortality in those >60 years of age from 1 to 33%.

Microangiopathic hemolytic anemia and thrombocytopenia characterized with Hemolytic uremic syndrome (HUS) with accompanying renal impairment. There is three subtypes division: first is congenital HUS (which has also been referred to as atypical) and pneumococcal (also known as atypical or diarrhea negative) HUS and then diarrhea-associated HUS (D+HUS), these three entities share clinical features, pathogenesis and the underlying epidemiology, and treatment are markedly different.¹² Spectrum of thrombotic microangiopathy referred to term HUS caused by medications or associated with pregnancy or other clinical conditions.

TRANSPLANT-ASSOCIATED MAHA:

Approximately 14% with the majority of patients having no systemic the manifestation of TMA was observed with renal transplants with an incidence. If diseased person is treated and get Living Donor Liver Transplant (LDLT) they will have developed TMA with an incidence of approximately 5% and at a median interval of 18 days following transplant. Drugs used for Graft Versus Host Disease (GVHD), mainly FK506 and cyclosporine or with other GVHD prophylaxis are another major

factor in the development of TMA. Highdose chemotherapy for antilogous stem cell transplant (ASCT), conditioning regimen for allergenic stem cell transplant, total body irradiation, and use of immune suppressive therapy are the factors that can contribute to this condition¹³. Complication of bone marrow transplantation, both antilogous and allergenic with variable incidence rates ranging from 0 to 74% depending on the diagnostic criteria used to make the diagnosis can be described as Microangiopathic hemolytic anemia (MAHA). also called post-transplant thrombotic microangiopathy (TA-TMA)It also a well-known complication is following solid organ transplants, such as kidney transplants, with a variable time from transplant to diagnosis and could be due to viral infections, arise de novo, or be related to the use of calcineurin inhibitors, mainly the micro emulsion form of cyclosporine¹⁴⁻¹⁵.

PREGNANCY-ASSOCIATED MAHA

Pregnancy-associated microangiopathy has been reported in the first trimester of pregnancy typically occur during late pregnancy, with continuous plasma therapy throughout the pregnancy in which case the patient was managed very intensely. Without any complications both mother and fetus survived. In many cases, we did not find any gender or race predilection that was associated with pregnancy-associated microangiopathy, as well as with hematopoietic stem cell tragus.Pregnancyassociated thrombotic microangiopathy a serious disorder cause due to the deposition of fibrin and platelet thrombi in the microcirculation of the placenta that is associated with significant maternal and perinatal morbidity and mortality,. It has been reported to occur in 1:25,000-1:100,000 pregnancies. Pregnancy can exacerbate the recurrence of an existent condition or can precipitate the disease for the first time¹⁶.

PATHOGENESIS

Malignancy associated TMA may be triggered by chemotherapeutic agents

(mitomycin C and gemcitabine). However, the occurrence of HUS/TTP in the absence of these agents suggests that some cases result from a paraneoplastic phenomenon. Radiation exposure and opportunistic infections such cytomegalovirus as infection contribute to the difficulty of assigning a cause. The pathogenesis of malignancy associated TMA is multifactorial. ADAMTS13 levels in malignancy range from undetectable to normal¹⁷. Microvascular tumor emboli, monocyte procoagulants, tumor procoagulants and impaired fibrinolysis may also be implicated.

TREATMENT:

In this review the mortality rate of the of patients treated with subset plasmapheresis or plasma exchange was 31.9%, compared with 44.4% in a group not treated with plasmapheresis or plasma exchange. The most frequent choices of therapy are Plasma exchanges, prednisone, and cyclophosphamide¹⁸⁻¹⁹. There is no established guideline for the treatment of SLE-TMA.It is not as effective as in TTP, while plasmapheresis may reduce the mortality rate in SLE-TMA where the mortality rate in treated patients is <10%. There is no standard of care because of the limited number of reported cases of APLS- TMA^{20} .

CONCLUSION:

Several conditions that are associated with TMA are Hemolytic uremic syndrome (HUS), thrombotic thrombocytopenic purpura (TTP). Distinguishing HUS from TTP is not always possible unless there are specific causes, such as Shiga toxin, Streptococcus pneumoniae, or a specific molecular defect such as factor H or ADAMTS13 deficiency. The discovery of association of the ADAMTS13 enzyme's level, one of the newer advancements in the management of this disorder and activity with TTP that has led to earlier and improved detection rate which was translated to better survival. This review describes the forms of HUS/TTP that are not related to Shiga toxin, pneumococcal

infection, genetic causes, or ADAMTS13 deficiency. Conditions include HUS/TTP associated with autoimmune disorders, human immunodeficiency virus (HIV) infection, transplantation, malignancy, and medications.

No specific therapy can be claimed to cure this group of disorders; however, few interventions have been proven to be helpful (and even lifesaving) in some disorders such as the use of plasma infusion and plasma exchange in the management of TTP.

REFERENCES:

- 1) G. W. Hall, "Kasabach-Merritt syndrome: pathogenesis and management," British Journal of Haematology, vol. 112, no. 4, pp. 851– 862, 2001.
- 2) M. Sarkar, J. B. Mulliken, H. P. W. Kozakewich, R. L. Robertson, and P. E. Burrows, "Thrombocytopenic coagulopathy (Kasabach-Merritt Phenomenon) is associated with Kaposiform hemangioendothelioma and not with common infantile hemangioma," Plastic and Reconstructive Surgery, vol. 100, no. 6, pp. 1377–1386, 1997.
- O. Enjolras, M. Wassef, E. Mazoyer et al., "Infants with Kasabach-Merritt syndrome do not have "true" hemangiomas," Journal of Pediatrics, vol. 130, no. 4, pp. 631–640, 1997.
- 4) M. El-Dessouky, A. F. Azmy, P. A. M. Raine, and D. G. Young, "Kasabach-Merritt syndrome," Journal of Pediatric Surgery, vol. 23, no. 2, pp. 109–111, 1988.
- 5) C. Haisley-Royster, O. Enjolras, I. J. Frieden et al., "Kasabach-Merritt phenomenon: a retrospective study of treatment with vincristine," Journal of Pediatric Hematology/Oncology, vol. 24, no. 6, pp. 459–462, 2002.

- F. Fahrtash, E. McCahon, and S. Arbuckle, "Successful treatment of kaposiform hemangioendothelioma and tufted angioma with vincristine," Journal of Pediatric Hematology/Oncology, vol. 32, no. 6, pp. 506–510, 2010.
- J. Hauer, U. Graubner, N. Konstantopoulos, S. Schmidt, T. Pfluger, and I. Schmid, "Effective treatment of kaposiform hemangioendotheliomas associated with Kasabach-Merritt phenomenon using four-drug regimen," Pediatric Blood and Cancer, vol. 49, no. 6, pp. 852–854, 2007.
- V. LÓpez, N. MartÍ, C. Pereda et al., "Successful management of kaposiform hemangioendothelioma with kasabachmerritt phenomenon using vincristine and ticlopidine," Pediatric Dermatology, vol. 26, no. 3, pp. 365–366, 2009. View at Publisher
- 9) S. Q. Wolfe, H. Farhat, M. S. Elhammady, R. Moftakhar, and M. A. Aziz-Sultan, "Transarterial embolization of a scalp hemangioma presenting with Kasabach-Merritt syndrome: case report," Journal of Neurosurgery, vol. 4, no. 5, pp. 453–457, 2009.
- C. Ryan, V. Price, P. John et al., "Kasabach-Merritt phenomenon: a single centre experience," European Journal of Haematology, vol. 84, no. 2, pp. 97–104, 2010.
- M. Galbusera, M. Noris, and G. Remuzzi, "Inherited thrombotic thrombocytopenic purpura," Haematologica, vol. 94, no. 2, pp. 166–170, 2009
- 12) F. Peyvandi, S. Lavoretano, R. Palla et al., "ADAMTS13 and anti-ADAMTS13 antibodies as markers for recurrence of acquired thrombotic thrombocytopenic purpura during remission," Haematologica, vol. 93, no. 2, pp. 232–239, 2008.

- 13) L. Copelovitch and B. S. Kaplan, "The thrombotic microangiopathies," Pediatric Nephrology, vol. 23, no. 10, pp. 1761–1767, 2008.
- 14) C. Loirat, J. P. Girma, C. Desconclois, P. Coppo, and A. Veyradier, "Thrombotic thrombocytopenic purpura related to severe ADAMTS13 deficiency in children," Pediatric Nephrology, vol. 24, no. 1, pp. 19–29, 2009.
- 15) H. M. Tsai and E. C. Y. Lian, "Antibodies to von Willebrand factor-cleaving protease in acute thrombotic thrombocytopenic purpura," The New England Journal of Medicine, vol. 339, no. 22, pp. 1585–1594, 1998.
- 16) M. Furlan, R. Robles, M. Galbusera et al., "Von Willebrand factor-cleaving protease in thrombotic thrombocytopenic purpura and the hemolytic-uremic syndrome," The New England Journal of Medicine, vol. 339, no. 22, pp. 1578– 1584, 1998.
- 17) M. Franchini and P. M. Mannucci, "Advantages and limits of ADAMTS13 testing in thrombotic thrombocytopenic purpura," Blood Transfusion, vol. 6, no. 3, pp. 127–135, 2008.
- 18) X. Long Zheng, H. M. Wu, D. Shang et al., "Multiple domains of ADAMTS13 are targeted by autoantibodies against ADAMTS13 in patients with acquired idiopathic thrombotic thrombocytopenic purpura," Haematologica, vol. 95, no. 9, pp. 1555–1562, 2010.
- 19) J. A. K. Hovinga, S. K. Vesely, D. R. Terrell, B. Lämmle, and J. N. George, "Survival and relapse in patients with thrombotic thrombocytopenic purpura," Blood, vol. 115, no. 8, pp. 1500–1511, 2010.
- 20) S. Ferrari, F. Scheiflinger, M. Rieger et al., "Prognostic value of anti-ADAMTS13 antibody features (Ig

221

isotype, titer, and inhibitory effect) in a cohort of 35 adult French patients undergoing a first episode of thrombotic microangiopathy with undetectable ADAMTS13 activity," Blood, vol. 109, no. 7, pp. 2815–2822, 2007.

How to cite this article: **Bhawna Gondwal**. *Thrombotic Microangiopathic Haemolytic Anaemia: A Pathologic Abnormality Associated with Diverse Clinical Syndromes*. Br J Bio Med Res , Vol.01, Issue 04, Pg.217-222, September-October 2017. ISSN:2456-9739 Cross Ref DOI : https://doi.org/10.24942/bjbmr.2017.165

Source of Support: Nil

Conflict of Interest: None declared.

Your next submission with <u>British BioMedicine Publishers</u> will reach you the below assets

- Quality Editorial service
- Swift Peer Review
- E-prints Service
- Manuscript Podcast for convenient understanding
- Global attainment for your research
- Manuscript accessibility in different formats (Pdf, E-pub, Full Text)
- Unceasing customer service

Track the below URL for one-step submission

http://www.britishbiomedicine.com/manuscript-submission.aspx