THE MORPHOLOGICAL ASPECTS OF THE BRAIN MENINGIOMA

Amonova Gulafzal Uzbekboevna

Senior teacher, (PhD) of the Department Pathological Anatomy of Samarkand State
Medical University

Indrajectsingh Meharbansingh Pothiwal

2nd year student of the International faculty, Samarkand State Medical University, Samarkand, Uzbekistan

E-mail: pothiwalindrajeetsingh@gmail.com

Key words: meningioma, radiation, meninges, pathomorphology, neurofibromatosis, tumor, MRI.

Abstract: This studies article goals to delve into the intricacies of brain meningioma, a neurological situation characterized by using the abnormal growth of neoplasms inside the meninges. By undertaking an in-depth evaluation, we are seeking to explore the etiology, pathomorphology, diagnostic techniques, remedy options, and advancements in coping with this situation. This observe now not best ambitions to beautify knowledge however also make contributions to the ever-evolving discipline of neurology.

Brain meningioma has been a topic of interest for clinical experts and researchers due to its ability impact on cognitive capabilities and usual satisfactory of lifestyles. This complete research article pursuits to bring together present knowledge and present an updated review of brain meningioma, shedding mild on numerous factors that are important for a multi-disciplinary expertise of this circumstance.

- 1. Reason and Risk Factors: Understanding the underlying causes and hazard elements associated with mind meningioma has tremendous implications for prevention and early detection. This article examines a variety of factors, inclusive of genetic predisposition, radiation publicity, hormonal affects, and capacity connection to other sicknesses, consisting of neurofibromatosis.
- 2. Pathomorphology: By reading the pathomorphology of brain meningioma, we purpose to unravel the cellular and molecular mechanisms that make contributions to neoplasm formation and growth, morphological characteristics of neoplasms, their

macroscopical and microscopical manifestations. Exploration of genetic mutations, signaling pathways, and micro- and multi-environmental factors will resource in figuring out potential healing targets for personalized remedy procedures.

- 3. Diagnostic Techniques: Accurate and timely diagnosis of mind meningioma is vital for effective treatment making plans. This phase presents a comprehensive evaluate of diverse diagnostic modalities, which includes imaging strategies together with MRI, CT scan, and PET test, in addition to pathological analysis, molecular markers, and rising technologies like liquid biopsies and genomic profiling.
- 4. Treatment Options: Brain meningioma remedy choices depend on numerous elements, consisting of tumor length, grade, and patient-specific issues. This section presents a detailed examination of available remedy modalities, including surgical intervention, radiation remedy, chemotherapy, centered therapy, and rising approaches like immunotherapy and gene therapy.
- 5. Advancements and Challenges: The field of mind meningioma studies has witnessed enormous advancements in current years. This segment highlights latest breakthroughs, including precision medicinal drug, novel healing objectives, and non-invasive treatment strategies. It explores the demanding situations related to modern-day treatment techniques, such as recurrence fees, long-time period aspect effects, and the importance of lengthy-time period comply with-up care.

The remedy of brain meningiomas normally includes a combination of surgery, radiation therapy, and now and again chemotherapy. In a few cases, tablets can be used to goal unique molecular pathways worried in the increase of neoplasms. One elegance of drugs that has been studied for meningiomas is tyrosine kinase inhibitors (TKIs). These pills paintings by using blocking the activity of tyrosine kinases, enzymes that play a key position in cell signaling and boom. Some TKIs have proven promise in inhibiting the increase of meningioma cells in laboratory studies and early scientific trials.

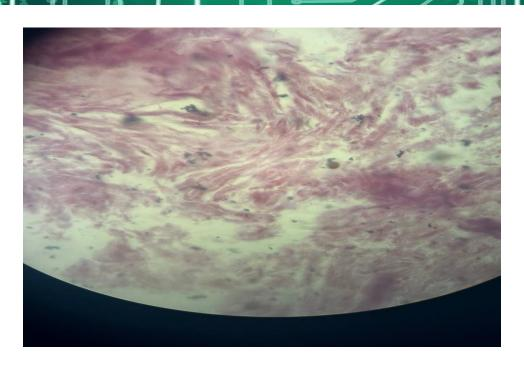

1-Picture. Microscopical manifestation of brain meningioma. Stained by hematoxilineosin method, 40 ob. x 10 oc.

By microscope we can verify – whorl formations, psammoma bodies, nuclear holes, and nuclear pseudoinclusions. The cells of the meningioma have abundant pink cytoplasm. Meningiomas are a diverse group of new formations that exhibit a wide range of morphologies and clinical behavior. They are generally accepted to originate from arachnoid cap cells within the leptomeninges. In general macroscopic features there are two main macroscopic forms easily recognized in imaging studies: globose – rounded, well defined dural mases, likened to the appearance of a fried egg seen in profile (the most common presentation) en plague – extensive regions og dural thickening.

Another magnificence of medication that can be used in the treatment of meningiomas is hormonal treatments. Meningiomas frequently express hormone receptors, specially progesterone receptors, and a few research have cautioned that hormone remedies may also help gradual the boom of those neoplasms. In a few cases, chemotherapy capsules may be used in the treatment of competitive or recurrent meningiomas. Chemotherapy works via focused on rapidly dividing cells, which includes most cancers cells. However, the effectiveness of chemotherapy in treating meningiomas is still being studied, and its use is usually confined to precise conditions.

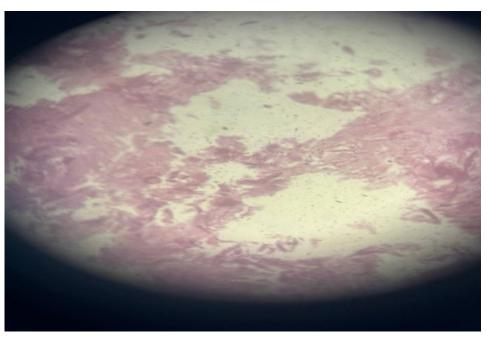

2-Picture. Microscopical manifestation of brain meningioma. Stained by hematoxilineosin method, 40 ob. x 10 oc.

In microscopical investigation of meningioma we can see – growth patterns, and histologic subtypes. Most are rubbery, well circumscribed, spherical, and firmly attached to the inner surface of the dura mater. Atypical meningioma is an intermeidate grade tumor between benign and malignant forms. Its diagnosis is based on increased mitotic activity, brain invasion or at least 3 of the 5 histologic features (increased cellularity, small cell change, sheeting, prominent nucleoli and foci of spontaneous necrobiosis, necrosis).

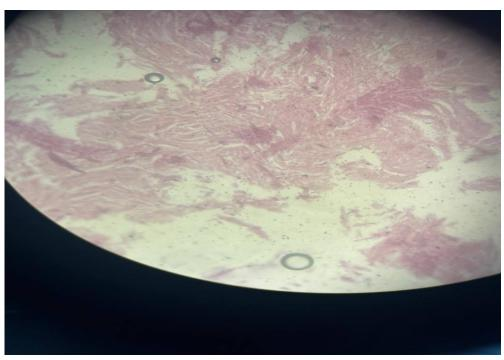

3-Picture. Microscopical manifestation of brain meningioma. Stained by hematoxilineosin method, 40 ob. x 10 oc.

In latest years, researchers have been exploring novel targeted healing procedures for the remedy of mind meningiomas. One such technique involves the usage of immunotherapy, which harnesses the power of the immune machine to target and damage atypical cancer cells. Immunotherapy pills, which include checkpoint inhibitors, have shown promise within the remedy of various kinds of most cancers by unleashing the immune system to attack neoplasm cells. Another emerging region of studies is the development of drugs that focus on unique genetic mutations or signaling pathways that force the increase of meningiomas. For example, inhibitors of the mammalian goal of rapamycin (mTOR) pathway were investigated as capability treatments for meningiomas with mutations in genes such as NF2.

In addition to these centered treatment options, researchers are also exploring the usage of aggregate treatments for brain meningiomas. By combining exclusive drugs with complementary mechanisms of action, researchers wish to improve remedy outcomes and overcome resistance to unmarried-agent treatments. While tons progress has been made in knowledge the biology of mind meningiomas and developing new remedy options, there is still lots to learn about these neoplasms. Clinical trials are ongoing to evaluate the protection

and efficacy of recent pills and treatment combinations for meningiomas, with the closing aim of improving effects and best of life for patients with these neoplasms.

Conclusion – Brain meningioma stays an fascinating and hard circumstance with some distance-attaining implications. This research article targets to provide a complete evaluation of the etiology, pathomorphology, diagnostic strategies, treatment alternatives and current advancements in managing this disease. By improving our understanding, we are hoping to make contributions to advanced patient consequences and keep to push the limits of neurology studies.

LITERATURE:

- 1. Ostrom Q.T., Gittleman H., Xu J., et al. CBTRUS Statistical Report: Primary Brain and Central Nervous System Tumors Diagnosed within the United States in 2009-2013. Neuro Oncol. 2016;18 Suppl 5(Suppl_5):v1-v75. Doi:10.1093/neuonc/now207
- 2. Rogers L., Barani I., Chamberlain M., et al. Meningiomas: understanding base, treatment outcomes, and uncertainties. A RANO review. J Neurosurg. 2015;122(1):four-23. Doi:10.3171/2014.7.JNS131644
- 3. Louis D.N., Perry A., Reifenberger G., et al. The 2016 World Health Organization Classification of Tumors of the Central Nervous System: a precis. Acta Neuropathol. 2016;131(6):803-820. Doi:10.1007/s00401-016
- 4. Kumari N., Kapoor A., Sinha S., Kumar S., Sharma B.S. The mystery of meningioma: standards and controversies. Indian J Neurosurg. 2019;eight(3):one hundred seventy five-181. Doi:10.1055/s-0040-1709424
- 5. Van Alkemade H., de Leau M., Dieleman E.M.T., et al. Impaired survival and long-term neurological problems in benign meningioma. Neuro Oncol. 2012;14(five):658-666. Doi:10.1093/neuonc/nos013
- 6. NCCN Clinical Practice Guidelines in Oncology (NCCN Guidelines®) for Central Nervous System Cancers. Version 2.2021. Accessed September 22, 2021. Https://www.Nccn.Org/specialists/physician_gls/pdf/cns.Pdf
- 7. Simpson D. The recurrence of intracranial meningiomas after surgical treatment. J Neurol Neurosurg Psychiatry. 1957;20(1):22-39. Doi:10.1136/jnnp.20.1.22
- 8. Duffau H., Capelle L. Preferential brain places of low-grade gliomas. Cancer. 2004; a hundred (12): 2622-2626. Doi:10.1002/cncr.20329

- 9. Rutka J.T., Mc Dermott M.W., Dunn I.F., Smith E.R. Meningiomas: Biology, pathology, and remedy. Springer; 2010. ISBN: 9780387766100
- 10. Амонова, Г. У., & Исмоилов, Ж. М. (2017). РЕОРГАНИЗАЦИЯ ЦИТОАРХИТЕКТОНИКИ ЭПИТЕЛИАЛЬНОГО ПЛАСТА БРОНХОВ У КРОЛИКОВ С ХРОНИЧЕСКИМ ЭКСПЕРИМЕНТАЛЬНЫМ ЛАРИНГИТОМ. In *Молодежь и медицинская наука в XXI веке* (pp. 51-51).
- 11. Хамидов, З. З., Амонова, Г. У., & Исаев, Х. Ж. (2019). Некоторые аспекты патоморфологии неспецифических язвенных колитов. In *Молодежь и медицинская наука в XXI веке* (pp. 76-76).
- 12. Jumanov, Z., Amonova, G., & Ortikov, B. (2023). THE MORPHOLOGICAL FEATURES OF THE STRUCTURE OF THE BRAIN OF NEWBORN, BORN AND DEAD AT DIFFERENT PERIODS OF PREGNANCY IN THE ATELECTATIC FORM OF PNEUMOPATHY. *Oriental renaissance: Innovative, educational, natural and social sciences*, *3*(11), 189-193.
- 13. Hamidova, F. M., & Amonova, G. U. (2022). CHARACTERISTICS OF PATHOMORPHOLOGICAL CHANGES IN THE LUNGS OF CHILDREN BORN WITH ESOPHAGUS ATRESION. *Conferencea*, 105-109.
- 14. Amanova, G. U., Eshkabilov, T. Z., Khamidova, F. M., & Abdullayev, B. S. (2020). The Early Diagnosis Of Precancer Of The Cervix. *The American Journal of Applied sciences*, 2(09), 51-53.