

CODEN [USA]: IAJPBB ISSN: 2349-7750

INDO AMERICAN JOURNAL OF

PHARMACEUTICAL SCIENCES

SJIF Impact Factor: 7.187

Available online at: http://www.iajps.com
Research Article

SACROCOCCYGEAL MATURE CYSTIC TERATOMA IN A 35-YEAR-OLD FEMALE

Sarosh Khan Jadoon¹, Raja Muhammad Ijaz Khan², Ayesha Ijaz Raja³, Jahanzeb Ahmed⁴, Sohail Ahmed⁵, Maham Tariq⁶, Muhammad Amir⁷, Sabahat Tasneem⁸, Amna Akbar⁹

¹Resident Surgeon, Combined Military Hospital, Muzaffarabad, AJK,

Pakistan, saroshkhanjadoon@outlook.com, https://orcid.org/0000-0002-1728-2599, ²Professor of Surgery AJK Medical College, Muzaffarabad, AJK, Consultant Surgeon, CMH/SKBZ, AJK, Muzaffarabad, Pakistan, Email: dr.m.ejaz@proton.me,https://orcid.org/0009-0000-6594-5652, ³House Officer, Combined Military Hospital, Muzaffarabad, AJK, ayeshanexus786@gmail.com, ⁴Trainee General Surgery, Department of Gastrointestinal Surgery, Second Affiliated Hospital of Wenzhou Medical University, Wenzhou, Zhejiang, Chinajahanzebahmed@163.com, ⁵Post Graduate Student, Yangtze University, Hubei province ,Jingzhou, China, sohail2050@proton.me, ⁶House officer, Gujranwala, Teaching Hospital, Gujranwala, dr.mahamtariq2000@gmail.com, https://orcid.org/0009-0000-9659-3573, ⁷Medical Officer, Midland Doctors Medical Institute, Muzaffarabad, Pakistan, AJK, m.amir2050@outlook.com, ⁸Public Health Professional [MSPH], Health Services Academy, Islamabad, Pakistan,

tasneem.saba30@gmail.com, https://orcid.org/0009-0004-4947-8213, 9Medical Officer, District Headquarter Hospital Jhelum Valley, AJK, Pakistan, amna.akbar1324@gmail.com, https://orcid.org/0009-0009-6560-5493

Article Received: August 2023 Accepted: September 2023 Published: October 2023

Abstract:

Sacrococcygeal cystic teratoma [SCT] is a rare congenital tumor of the base of the spine that affects neonates and infants. This abstract provides a concise overview of SCT and summarizes its clinical presentation, diagnostic modalities, management strategies, and outcomes. SCT is a tumor of a diverse nature. It may have variable histological components, including all three germ cell layers. It is diagnosed using prenatal ultrasound. It may present as a life-threatening condition, such as a mass effect, hemorrhage, or malignant transformation. A prenatal diagnosis plays a key role in SCT management. A multidisciplinary approach is required to treat SCT. Complete surgical excision is the primary treatment goal. The surgical approach is meticulously crafted according to tumor size, location, and adjacent structure involvement. Most SCT have favorable prognosis. Certain risk factors such as size, malignant potential and premature birth can influence outcomes.

Keywords: Sacrococcygeal cystic teratoma, sacrococcygeal neoplasm, congenital tumor

Corresponding author:

Amna Akbar,

Medical Officer, District Headquarter Hospital, Jhelum Valley, AJK, Pakistan. amna.akbar1324@gmail.com



Please cite this article in press **Amna Akbar** et al, **Sacrococcygeal Mature Cystic Teratoma In A 35-Year-Old Female**, Indo Am. J. P. Sci, 2023; 10 [10].

INTRODUCTION:

[SCT] arise Sacrococcygeal teratomas pluripotent embryonic germ cell layers in the fetal coccyx [1]. Malignant germ cell tumors account for approximately 3-4% of all neoplasms occurring in individuals under the age of 15 years. These tumors can arise in various locations, including the ovaries, testes, lower back, chest, brain, and abdomen [2]. These tumors typically present as palpable masses in the sacral region during infancy, and are sometimes accompanied by neural tube defects. SCT exhibits a higher occurrence among females, with malignant variants being more frequently observed in males [3]. In adults, this condition is highly infrequent, with fewer than hundred documented cases in the literature, and is even more rarely observed in males [4]. It occurs in approximately one in every 35,000 to 4,000 newborns, and its course relies on appropriate management [5]. The majority of these tumors are benign, with a malignancy rate of only 1%. However, the risk of malignancy increases with age [6].

Case Presentation:

A 35-year-old female presented with a gross mass in the sacrococcygeal region that prompted medical evaluation. On clinical examination, a palpable mass was identified in the sacrococcygeal region. Radiographic studies revealed a mass consisting of two fragments, with a larger piece measuring approximately 80x60x2.0 cm and a smaller fragment

measuring 10x2.0x10 cm. The larger fragment was stained green, and serial slicing revealed a fibro fatty cut surface. The patient underwent surgical removal of the sacrococcygeal mass and the specimen was completely resected and sent for histopathological examination.

Microscopic examination of the tissue sections revealed an admixture of haphazardly arranged mature tissues originating from different germ layers. Streaks and islands of dermal tissue, with small pools of keratin and adnexal elements, were observed. Pools of keratin and stratified squamous epithelium were observed in other regions. The specimen also contained mature glial tissue, adipose tissue, cuboidal and mucinous elements, and blood vessels. Importantly, no immature components were identified and there was no evidence of granulomatous or neoplastic processes. Based on the histological findings, the diagnosis was established as "Sacrococcygeal Mass Mature Cystic Teratoma." This case highlights the occurrence of a mature cystic teratoma in the sacrococcygeal region in a 35-year-old female. Early diagnosis and surgical intervention are crucial for successful management of such tumors. Histopathological examination plays a pivotal role in confirming the benign nature of the lesion, guiding appropriate treatment, and ensuring a favorable prognosis.

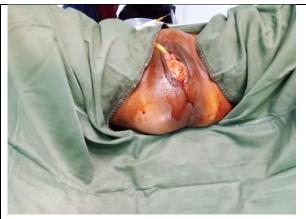



DISCUSSION:

The initial description of a teratoma case dates back to 1863, when Virchow documented it [7]. Although sacrococcygeal teratomas [SCT] are uncommon tumor [8], they are most frequently encountered in newborns. The size of the SCTs ranges up to 11 cm [9]. Generally, cystic teratomas tend to manifest with no symptoms, and as a result, the diagnosis is frequently incidental

and discovered during radiographic examinations [10]. SCT should be included in the list of potential differential diagnoses for pelvic masses [11] and presacral masses in adults [12]. The presence of prolonged perianal swelling in adults should trigger the suspicion of sacrococcygeal teratoma [13]. The occurrence of a solitary vaginal paraganglioma [14], intraspinal extension in SCT [15], ocular structures

within an ovarian mature cystic teratoma [16], anal canal duplications associated with sacrococcygeal teratoma of Altman's Type IV [17], and heterotopic brain tissue in the sacrococcygeal region [18] are rare. The scarcity of such cases results in a paucity of available evidence in the literature concerning their management [19]. There are four types of SCT, the majority of which are benign, with only a small percentage [approximately 1-2%] undergoing malignant transformation, giving rise to squamous cell carcinoma, adenocarcinoma, sarcoma, and other malignancies. The most common sacrococcygeal malignancies include immature and mature teratomas [20].

Ultrasound is the optimal method for prenatal screening and detection of fetal sacrococcygeal teratomas. MRI can also be used as a supplementary diagnostic tool [21]. Obstetric ultrasound plays a pivotal role in both the diagnosis and management of these tumors during pregnancy [22]. CT can be performed after birth [23]. The patient's serum tumor postsurgical pathological and immunohistological findings can also be used to predict metastasis [16].

The presence of squamous, respiratory, and prostatic epithelia confirmed the diagnosis of sacrococcygeal teratoma through histological examination [19]. Most sacrococcygeal teratoma [SCT] cases exhibit a benign histological nature and show excellent outcomes when diagnosed and treated early, effectively reducing morbidity and mortality. Late presentation and presence of malignant changes remain significant negative prognostic factors [24]. When cells exhibit positive immunohistochemical staining for glial acidic fibrillary protein, the diagnosis oligodendroglioma within the mature sacrococcygeal teratoma is confirmed [25]. Solid and hyper vascularized teratomas, whether detected prenatally or in the neonatal period, carry a high risk of complications [26]. Immature sacrococcygeal teratomas accompanied by inguinal lymph node metastasis are of aggressive nature [27].

Treatment: Complete excision is the preferred approach. The posterior perianal approach has proven to be highly beneficial for excising teratomas, particularly when they have extracorporeal extensions [28]. Thorough evaluation is essential for all cases of sacral masses, and it is crucial to promptly differentiate between benign and malignant entities when managing these lesions [29]. Notably, adenocarcinoma can develop from a previously benign adult SCT, emphasizing the importance of vigilance in

monitoring these cases [29]. SCT originates from germ cells with the potential to develop into gonads; however, in some cases, these cells remain in the sacrum, coccyx, and ovary, necessitating coccyx removal to prevent recurrence [16]. Pathologists, gynecologic oncologists, and surgical oncologists should exercise caution when dealing with locally aggressive teratomas, meticulously search for malignant components, and conduct short-term follow-up [30].

Survivors of SCT may encounter long-term anorectal, urological, and sexual complications, necessitating thorough evaluation and care [25]. Achieving complete excision of SCT without complications is challenging because of the complex anatomy of the sacrum. Preoperative 3-dimensional reconstruction and mixed reality [MR] technology based on computed tomography can provide visualization, enabling surgeons to assess teratomas from various angles [31]. The selection of the surgical approach and resection method depends on factors such as tumor size, location, and composition, which can be determined using preoperative CT and MRI assessments. Most adult SCTs are benign, and favorable surgical outcomes have been observed in patients with malignant SCTs following complete resection. Even in individuals with recurrent malignant SCTs, positive surgical outcomes have been achieved after re-resection [20].

REFERENCES:

- 1. Mindaye ET, Kassahun M, Prager S, Tufa TH. Adult case of giant sacrococcygeal teratoma: case report. BMC Surg [Internet]. 2020;20[1]:295. Available from: https://doi.org/10.1186/s12893-020-00962-x
- 2. Brillantino C, Errico ME, Minelli R, Gaglione G, Pirisi P, Rossi A, et al. Giant malignant sacrococcygeal germ cell tumor in a newborn: A rare case report. Radiol Case Reports [Internet]. 2022:17[7]:2416-23.https://www.sciencedirect.com/science/article
 - /pii/S1930043322002795
- Wattamwar GK, Dhok A, Phatak S, Mitra K, Dhawan S, Jadhav SS. An Aberrant Case of Sacrococcygeal Teratoma in a Female Infant Born of Twin Pregnancy. Cureus. 2023;15[4]:4-9.
- 4. Phi JH. Sacrococcygeal Teratoma: A Tumor at the Center of Embryogenesis. ikns [Internet]. 2021 Apr 29;64[3]:406–13. Available from: http://dx.doi.org/10.3340/jkns.2021.0015
- 5. O'Guinn M, GarzaSerna U. Type sacrococcygeal teratoma presenting complete urinary obstruction. J Pediatr Surg Case

- Reports [Internet]. 2022;83:102326. Available from:
- https://www.sciencedirect.com/science/article/pii/S2213576622001531
- 6. Girwalkar-Bagle A, Thatte WS, Gulia P. Sacrococcygeal teratoma: A case report and review of literature. Anaesthesia, Pain Intensive Care. 2014;18[4]:449–51.
- Saffar H, Khorsand A, Faghih Jouibari M, Tavangar SM. Mature Cystic Teratoma of Spinal Cord in a 16-Year-Old Male: A Case Report. Vol. 15, Iranian journal of pathology. Iran; 2020. p. 45–7.
- Goyal A, Rathod PS, Reddihalli P V, Krishnappa S, Rajshekar SK, Kansal Y, et al. A Rare Case of Sacrococcygeal Teratoma in Adult. Indian J Surg Oncol [Internet]. 2020;11[1]:102–4. Available from: https://doi.org/10.1007/s13193-020-01047-0
- Dahal A, Bista N, Lageju N, Jaiswal LS, Osti JM, Panthi S, et al. Surgical management of neonatal Sacrococcygeal teratoma in a tertiary care center of Eastern Nepal: An observational crosssectional study in a resource-limited setting. Interdiscip Neurosurg [Internet]. 2023;32:101735. Available from: https://www.sciencedirect.com/science/article/pii /S221475192300018X
- 10. Baikady SS, Singaram NK. Adult Onset Sacrococcygeal Teratoma. Cureus. 2023;15[9]:10–4.
- 11. Mahankali P, Trimble L, Panciera D, Li H, Obaid T. Extragonadal Perirectal Mature Cystic Teratoma in the Adult Male. Vol. 9, CRSLS: MIS case reports from SLS. United States; 2022.
- 12. Akhtar A, Ruiz-Vega KM, Apostolides GY. A case report of large adult sacrococcygeal teratoma with literature review. Int Surg J. 2022;9[8]:1475.
- 13. Gajula B, Srikanth K, Huda F, Sandhu H, Basu S. A Giant Sacrococcygeal Teratoma in an Adult Male: A Case Report. Cureus. 2021;13[3].
- Wang Z, Fan H, Fan J, Seery S, Wang W, Zhang Y. Solitary vaginal paraganglioma with mature sacrococcygeal teratoma: a rare case report. BMC Endocr Disord [Internet]. 2021;21[1]:145. Available from: https://doi.org/10.1186/s12902-021-00806-6
- 15. Seilern und Aspang J, Burnand KM, Ong H, Cross K, Thompson D, Giuliani S. Sacrococcygeal teratoma with intraspinal extension: A case series and review of literature. J Pediatr Surg [Internet]. 2020;55[10]:2022–5. Available from: https://www.sciencedirect.com/science/article/pii/S0022346820301020

- 16. Zhou P, Liu S, Yang H, Jiang Y, Liu X, Liu D. Signet ring cell carcinoma arising from sacrococcygeal teratoma: a case report and review of the literature. J Int Med Res [Internet]. 2019 Mar 5;47[5]:2234–9. Available from: https://doi.org/10.1177/0300060519831574
- 17. Gupta R, Saini G, Gupta A. Sacrococcygeal teratoma Type IV presenting as anal canal duplication: Lessons learned. Formos J Surg [Internet]. 2022;55[2]. Available from: https://journals.lww.com/fjs/fulltext/2022/55020/sacrococcygeal_teratoma_type_iv_presenting_as anal.6.aspx
- 18. Saadaat R, Abdul-Ghafar J, Nasir A, Rahmani S, Hamidi H. Brain ectopic tissue in sacrococcygeal region of a child, clinically mimicking sacrococcygeal teratoma: a case report. Surg Exp Pathol [Internet]. 2019;2[1]:24. Available from: https://doi.org/10.1186/s42047-019-0049-4
- Mourad AP, De Robles MS, O'Toole S, Paver E, Winn RD. A case of an asymptomatic sacrococcygeal teratoma diagnosed in adulthood.
 J Surg Case Reports [Internet]. 2020 Nov 1;2020[11]:rjaa462. Available from: https://doi.org/10.1093/jscr/rjaa462
- 20. Xu X-M, Zhao F, Cheng X-F, Zhong W-X, Liu J-P, Jiang W-Q, et al. Adult sacrococcygeal teratoma: a retrospective study over eight years at a single institution. J Zhejiang Univ Sci B. 2019;20[8]:670–8.
- Hu Q, Yan Y, Liao H, Liu H, Yu H, Zhao F. Sacrococcygeal teratoma in one twin: a case report and literature review. BMC Pregnancy Childbirth [Internet]. 2020;20[1]:751. Available from: https://doi.org/10.1186/s12884-020-03454-1
- 22. Radha Reddy Syamala, C V S Lakshmi, Praman Kushwah. A rare case of sacroccocygeal teratoma type II with malignant yolk sac component. Indian J Child Health. 2023;10[2]:22–5.
- Savitri QM, Prihartono S, Harahap A. Giant sacrococcygeal teratoma in newborn: A rare case.
 J Pediatr Surg Case Reports [Internet].
 2019;47:101223. Available from: https://www.sciencedirect.com/science/article/pii/S2213576619301174
- M P, K PS, A MSS, A R, S H, J A. Childhood Sacrococcygeal Teratoma: A Histopathological Study. Saudi J Med Pharm Sci. 2022;8[12]:809– 12
- 25. Jeong MH, Jeong SH, Hwang CS, Cho Y-H, Byun S-Y, Lee N. A Rare Case of Oligodendroglioma in Sacrococcygeal Mature Teratoma Diagnosed in Preterm Infant. nm [Internet]. 2022 Aug 31;29[3]:105–11. Available from:

- http://dx.doi.org/10.5385/nm.2022.29.3.105
- 26. Barry MM, O N, FN M, B K, MA T, M F, et al. Sacrococcygeal teratoma seen and treated late: About a case and review of literature. Pediatr Urol Case Reports. 2021; [January 2022].
- 27. Masahata K, Ichikawa C, Higuchi K, Makino K, Abe T, Kim K, et al. A Rare Case of Immature Sacrococcygeal Teratoma With Lymph Node Metastasis in a Neonate. J Pediatr Hematol Oncol [Internet]. 2021;43[8]. Available from: https://journals.lww.com/jpho-online/fulltext/2021/11000/a_rare_case_of_imm ature sacrococcygeal teratoma.38.aspx
- 28. Shatnawi NJ, Khammash MR, Omari AH. A giant sacrococcygeal teratoma in adult female: A case report. Int J Surg Case Rep [Internet]. 2019;54:47–50. Available from: https://www.sciencedirect.com/science/article/pii /S2210261218305479
- 29. Cui S, Han J, Khandakar B, Friedman B, Nunez D, Sara GA, et al. Recurrent Adult Sacrococcygeal Teratoma Developing Adenocarcinoma: A Case Report and Review of Literatures. Nagashima Y, editor. Case Rep Pathol [Internet]. 2021;2021:5045250. Available from: https://doi.org/10.1155/2021/5045250
- 30. Ali KM, Ali MA, Abbas R, Abdallah A. Case Report Disseminated Metastasis after Resection of Sacrococcygeal Teratoma with Mucinous Adenocarcinoma: A Case Report. 2023;
- 31. Zhang H, Ji L, Liu J, Li S, Chen T, Li J, et al. Case report: Resection of a massive primary sacrococcygeal mature teratoma in an adult using 3-dimensional reconstruction and mixed reality technology. Front Surg. 2022;9[September]:1–6.