



CODEN [USA]: IAJPBB

ISSN: 2349-7750

**INDO AMERICAN JOURNAL OF
PHARMACEUTICAL SCIENCES**Available online at: <http://www.iajps.com>

Research Article

**RESULT OF ANDROGEN DEPRIVATION AND RADIATION
TREATMENT ON MRI FIBER TRACTOGRAPHY IN
PROSTATE TUMOR****Dr Rana Muhammad Hamza, Dr Zaid Sami Ullah, Dr Rana Muhammad Qasim**
Jinnah Hospital Lahore**Article Received:** February 2020**Accepted:** March 2020**Published:** April 2020**Abstract:**

Objective: To assess quantitative variations in dispersion tensor magnetic character tractography in malignant prostate growth subsequent androgen treatment and radiation treatment.

Methods: Our current research was conducted at Services Hospital, Lahore from November 2017 to October 2018. Twenty-two cases through raised PSA who were biopsied for prostate carcinoma and underwent a 1.5 T MRI of the prostate with an endorectal loop remained involved. Set A) was examination group (n=11), members who had difficulty with androgens and who also underwent radiation therapy, and Group B) was the reference group coordinated by Gleason (n=12), members who did not undergo such treatment. Diffusion-subjective images were used to produce a three-dimensional (3D) guide of the fiber pathways from the DTI. 3-D loci of intrigue (ROI) were drawn on the tumour and solid prostate parenchyma in both gatherings to record the number and thickness of tracts. The densities of tumour districts and common parenchymal pathways within each cluster were analyzed.

Results: The mean tract thickness in the tumour district and the ordinary parenchymal tract was 2.4 and 4.4 in research set (tract facts: 116.7 and 170.2 separately) also 2.7 and 3.8 in reference set separately (tract numbers: 252.5 and 346.3 individually). The distinction among those qualities was actually enormous for reference set ($p = 0.0019$), but not for the study collection ($p = 0.11$). The distinction between the amounts of tumour in the tract and the typical parenchyma appears to limit subsequent healing.

Conclusion: The review showed the usefulness of by means of tractography as the biomarker in cases with malignant prostate tumour after healing.

Corresponding author:**Dr. Rana Muhammad Hamza,**
Jinnah Hospital Lahore

QR code



Please cite this article in press Rana Muhammad Hamza et al, **Result Of Androgen Deprivation And Radiation Treatment On MRI Fiber Tractography In Prostate Tumor.**, Indo Am. J. P. Sci, 2020; 07(04).

INTRODUCTION:

Healing decisions for limited malignant prostate growth are expanding through expansion of more modern treatment procedures, for example, radiation therapy, hormone therapy and immunotherapy. Those cure decisions are continually were enhanced to realize the greatest therapeutic profit whereas minimalizing dangers, counting fundamental injury, as well as damage to surrounding tissue [1]. One potential test being investigated by imagers is to study the response to treatment in these cases during post-treatment imaging. Although multiparametric MRI has advanced as an imaging device for the recognition, representation and organization of prostate disease, its presentation is inadequate in context of post-androgenic difficulties and radiation therapy treatments because there is unvarying reduction in sign of organ, posing problems in the representation of lesions [2]. There have been some investigations using spectroscopy, enhanced dynamic differentiation MRI (ICD-IRM) and dispersal-subjective imaging, endeavoring to measure changes initiated by treatment and to provide a biomarker in this way. However, the tendency of MRI to perform additional cross-examination of the prostate treated with radiation therapy and treatment of androgenic difficulties has not yet been fully investigated [3]. An ongoing small-scale study has shown the practicality of TTI of prostate and indicated that the thickness of the tract could speak to another biomarker to recognize the tumor from typical tissue. After treatment with androgens and radiation therapy, the prostate shrivels and develops fibrosis. This influences the qualities of ADCs and TTI records, e.g. fragment anisotropy and tract thickness, signifying that those limitations can be applied as non-invasive quantitative biomarkers for assessing response to treatment [4]. On this basis, our hypothesis was that tract thicknesses for tumour and ordinary parenchyma would be contrasted in the healing and control sets in addition that the distinction in average tract thickness amongst tumour and ordinary parenchyma remained expected and would be pragmatic to distinguish cases from non-cases [5].

METHODS AND MATERIALS:

Our current research was conducted at Services Hospital, Lahore from November 2017 to October 2018. Twenty-two cases through raised PSA who were biopsied for prostate carcinoma and underwent

a 1.5 T MRI of the prostate with an endorectal loop remained involved. Set A) was examination group (n=11), members who had difficulty with androgens and who also underwent radiation therapy, and Group B) was the reference group coordinated by Gleason (n=12), members who did not undergo such treatment. In the current HIPAA-compliant study, the HIPAA Board of Audit confirmed that 24 cases by raised PSA and biopsy-demonstrated prostate carcinoma remained comprised in current research. The review people was separated into two sets: (A) a study set (n = 11) composed of members who had experienced androgenic difficulties and, in addition, radiation treatment through proton rod/GnRH treatment and (B) a Gleason-coordinated reference group (n = 11) composed of members who had not undergone such treatment and who chose either dynamic recognition or a medical procedure as treatment. In the review group, 5 cases had infection limited to the prostate organ, 6 cases had extracapsular augmentation on MRI and 3 cases had evidence of underlying metastatic disease. In the reference set, 4 cases had disease limited to the prostate organ, 8 cases had extracapsular augmentation on MRI, and 14 cases had evidence of underlying metastatic disease. Two radiologists with 6 and 17 years of experience in prostate MRI evaluation reviewed the images on an Image Documenting and Correspondence Framework (PACS) workstation (Agfa, Form 5.3, Richmond, VA). The tumour was recognized just in case it met the following three criteria: A) unusual T2 hypodetection signal; B) limited tumor-related spread, as observed on the ADC images; and C) biopsy revealed prostate carcinoma in area of abnormalities of distinguished signs, as referenced in An and B. We presented mean pathway thickness as the quantitative limitation in our review, in the form of: average pathway number/V, where V=r³ is the standardized volume and r is return circle scan. Authors note that strategy described above is not limited to the circular ROI and could similarly remain applied to additional material geometries. Tumour localization and typical figures and densities of parenchymal pathways inside every cluster were analyzed in a factual manner by means of the two-tailed t-trial. A p-estimate of < 0.06 stayed measured to be enormous. Contrasts between tract statistics and thicknesses for tumour and ordinary parenchyma remained similarly determined for respondents and non-respondents.

Figure 1:

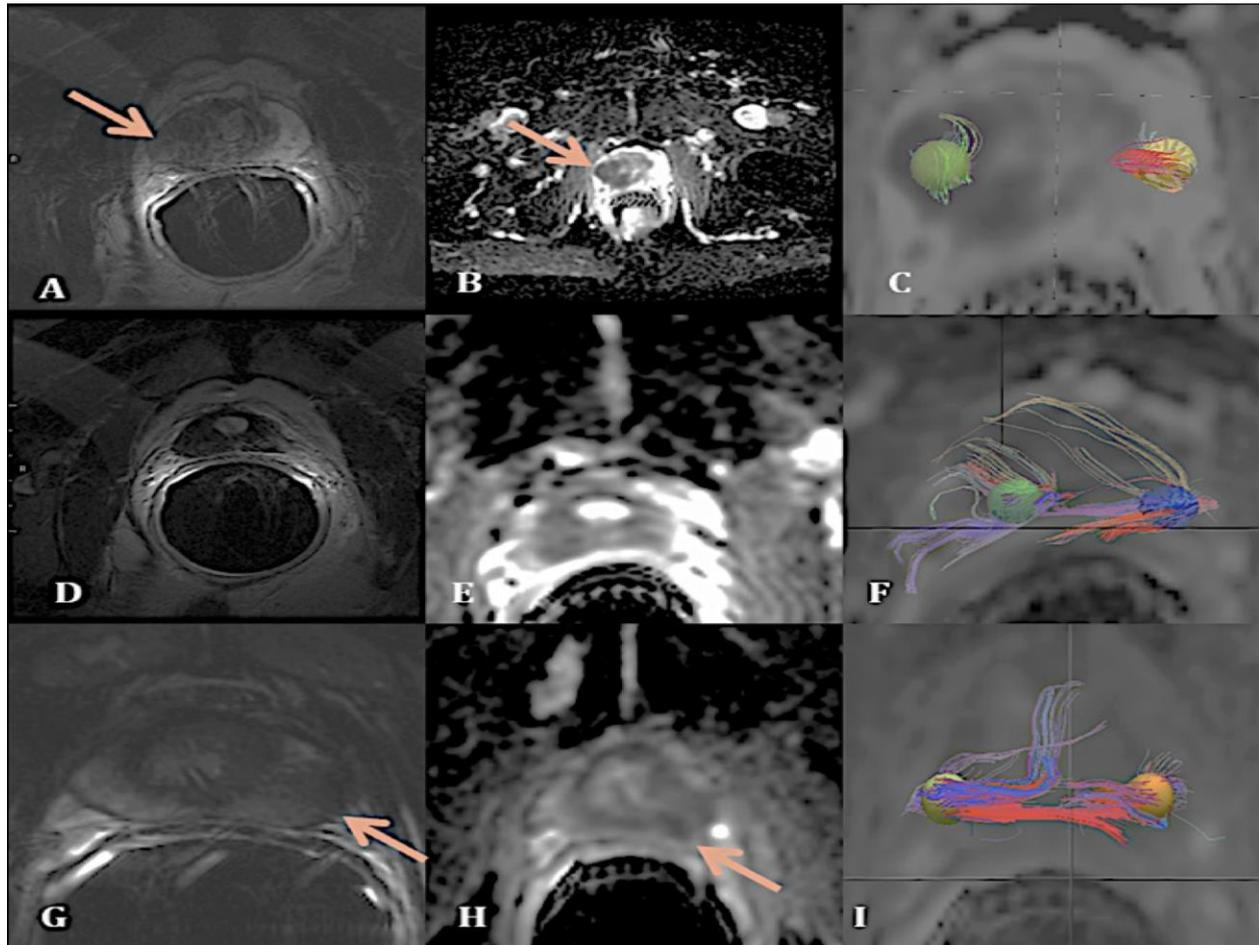

**RESULTS:**

At the time the treatment data were collected, the population examined had a mean period of 68.7 years and a mean (\pm standard deviation) PSA level of 4.3 ± 6.4 ng ml⁻¹. The reference population had a mean age of 67 years and a mean (\pm standard deviation) PSA of 13.4 ± 18.4 ng ml⁻¹. At examination, 9 cases responded to treatment and 3 did not respond (Figure 1). Product shading coding shows the right/left (red), front/back (green), previous/substandard (blue) paths as a function of eigenvector direction (Figure 1C,F,I). The mean thickness (\pm standard deviation) of the tracts in the tumour and ordinary parenchyma was 3.4 ± 2.7 and 3.3 ± 2.8 in the comparison group (tract numbers: 118.7 ± 76.4 and 171.3 ± 129.5 separately) and 1.7

± 0.7 and 3.8 ± 1.2 in the comparison group individually (tract numbers: 253.6 ± 29 and 347.4 ± 357.1 respectively) (Figure 2). The distinction between the number of tumours and the number of parenchymal pathways was actually large for the reference group ($p = 0.009$), but not for the review group ($p = 0.20$). Measurable contrasts were also noted between tumour and parenchymal densities in the reference group ($p = 0.002$) but not in the examination group ($p = 0.11$). The mean distinction between the densities of tumour pathways and regular parenchyma was 1.9 ± 3.4 for respondents (compared with 2.9 ± 2.8 for non-respondents). The mean contrast between the number of tracts for tumour and ordinary parenchyma was 53.4 for responders and 55.4 for non-responders (Figure 3).

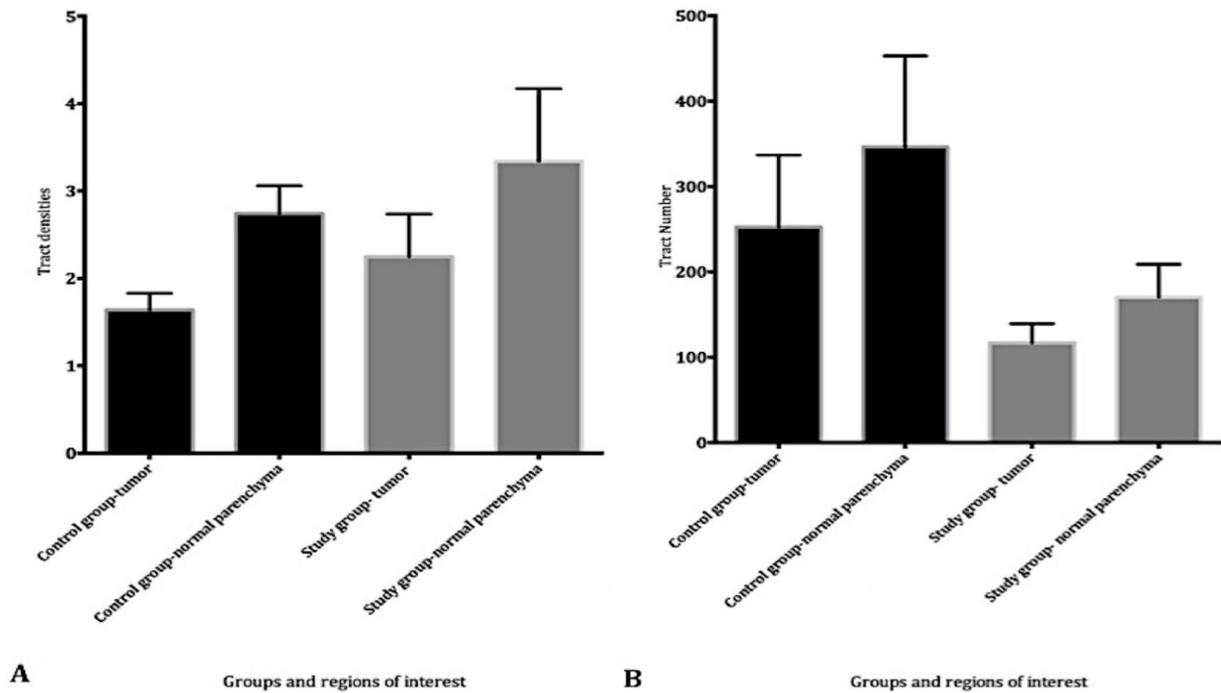

FIGURE 2:

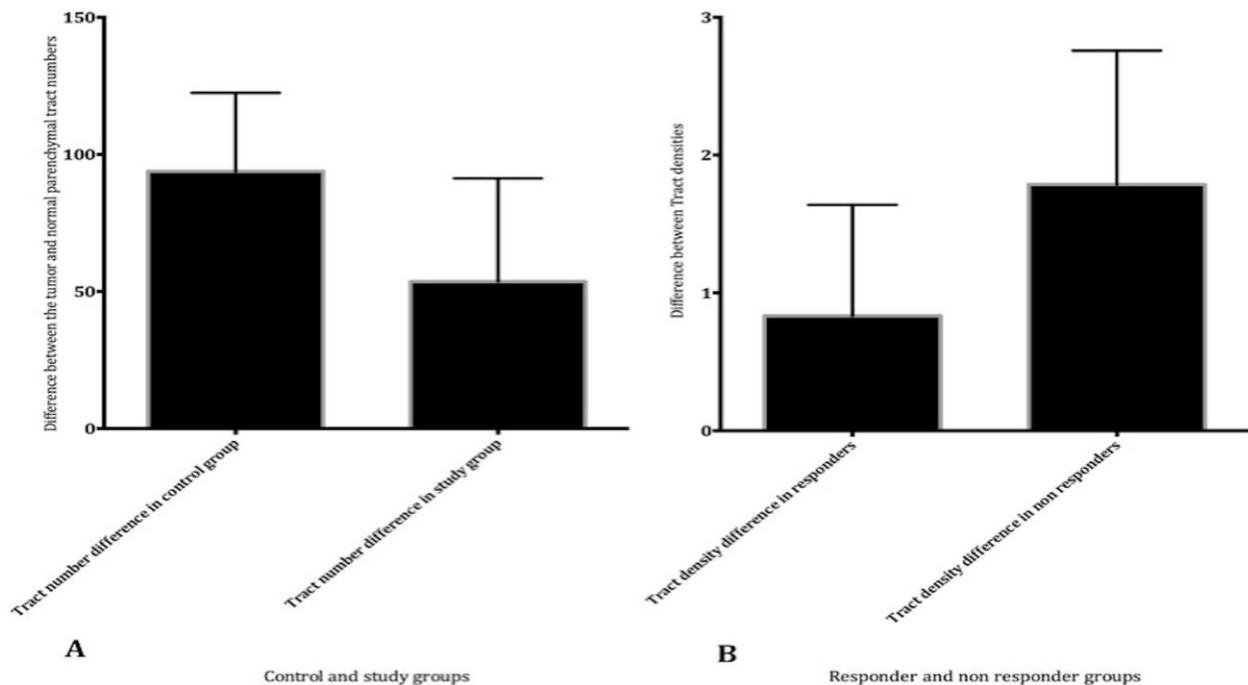

FIGURE 3:

DISCUSSION:

DTI recordings and fibre tractography have shown hopeful outcomes in evaluating response to cure in the field of nervous system science and neurosurgery. Authors had shown that zone thickness may remain applied as the biomarker to recognize a cancer from typical tissues in malignant prostate growth [6]. DTI for prostate parenchyma subsequent radiotherapy and treatment of androgenic difficulties has not been studied recently.

Up to 40.4% of cases with a malignant prostate choose external radiotherapy, brachytherapy or monotherapy for androgenic difficulties [7]. The prostate organ undergoes fibrosis, abandoning the collagen stroma, which remains hyalinized and sclerosed. The result is a loss of T2 signal and zonal separation, making it difficult to assess the response to treatment and to repeat it [8]. Unfortunately, average cure response standards applied for large cancers cannot remain pragmatic to malignant

prostate growth [9]. PSA levels stay less robust after irradiation, which is optional compared to the wonders of the PSA bob, giving an extension to the advancement of new imaging biomarkers for quantitative valuation of response to treatment [10].

CONCLUSION:

Dissemination tensor magnetic resonance tractography can meaning as the new quantitative device also sign of cure answer in the establishment of antiandrogen therapy and radiotherapy for prostate disease.

REFERENCES:

1. Michael Ohliger CVM, Westphalen A. Track density imaging for high resolution diffusion tractography in the prostate with and without tumor. *ISMRM* 2014: 1077.
2. Barajas RF, Hess CP, Phillips JJ, Von Morze CJ, Yu JP, Chang SM, et al. Super-resolution track density imaging of glioblastoma: histopathologic correlation. *AJNR Am J Neuroradiol* 2013; **34**: 1319–25. doi: <https://doi.org/10.3174/ajnr.A3400>
3. Calamante F, Oh SH, Tournier JD, Park SY, Son YD, Chung JY, et al. Super-resolution track-density imaging of thalamic substructures: comparison with high-resolution anatomical magnetic resonance imaging at 7.0T. *Hum Brain Mapp* 2013; **34**: 2538–48. doi: <https://doi.org/10.1002/hbm.22083>
4. Cooperberg MR, Broering JM, Carroll PR. Time trends and local variation in primary treatment of localized prostate cancer. *J Clin Oncol* 2010; **28**: 1117–23. doi: <https://doi.org/10.1200/JCO.2009.26.0133>
5. Petraki CD, Sfikas CP. Histopathological changes induced by therapies in the benign prostate and prostate adenocarcinoma. *Histol Histopathol* 2007; **22**: 107–18. doi: <https://doi.org/10.14670/HH-22.107>
6. Coakley FV, Teh HS, Qayyum A, Swanson MG, Lu Y, Roach M, et al. Endorectal MR imaging and MR spectroscopic imaging for locally recurrent prostate cancer after external beam radiation therapy: preliminary experience. *Radiology* 2004; **233**: 441–8. doi: <https://doi.org/10.1148/radiol.2332032086>
7. Hedgire S, Tonyushkin A, Kilcoyne A, Efstathiou JA, Hahn PF, Harisinghani M. Quantitative study of prostate cancer using three dimensional fiber tractography. *World J Radiol* 2016; **8**: 397–402. doi: <https://doi.org/10.4329/wjr.v8.i4.397>
8. Higano CS, Crawford ED. New and emerging agents for the treatment of castration-resistant prostate cancer. *Urol Oncol* 2011; **29**(6 Suppl): 1–8. doi: <https://doi.org/10.1016/j.urolonc.2011.08.013>
9. Chung PH, Gayed BA, Thoreson GR, Raj GV. Emerging drugs for prostate cancer. *Expert Opin Emerg Drugs* 2013; **18**: 533–50. doi: <https://doi.org/10.1517/14728214.2013.864635>.
10. Kim CK, Park BK, Lee HM. Prediction of locally recurrent prostate cancer after radiation therapy: incremental value of 3T diffusion-weighted MRI. *J Magn Reson Imaging* 2009; **29**: 391–7. doi: <https://doi.org/10.1002/jmri.21645>
- 11.