



REVIEW

Evaluation and treatment of Cushing's syndrome

Lynnette K. Nieman, MD, Ioannis Ilias, MD, DSc

Reproductive Biology and Medicine Branch, National Institute of Child Health and Human Development, National Institutes of Health, Bethesda, Md.

KEYWORDS:

Pituitary neoplasms;
Adrenal gland
neoplasms;
Cushing's syndrome

ABSTRACT: Cushing's syndrome results from sustained pathologic hypercortisolism caused by excessive corticotropin (ACTH) secretion by tumors in the pituitary gland (Cushing's disease, 70%) or elsewhere (15%), or by ACTH-independent cortisol secretion from adrenal tumors (15%). The clinical features are variable, and no single pattern is seen in all patients. Those features most specific for Cushing's syndrome include abnormal fat distribution, particularly in the supraclavicular and temporal fossae, proximal muscle weakness, wide purple striae, and decreased linear growth with continued weight gain in a child. Patients with characteristics of glucocorticoid excess should be screened with measurements of saliva or urine cortisol or dexamethasone suppression testing. The diagnosis of Cushing's syndrome should be followed by the measurement of plasma ACTH concentration to determine whether the hypercortisolism is ACTH-independent. In ACTH-dependent patients, bilateral inferior petrosal sinus sampling with measurement of ACTH before and after administration of ACTH-releasing hormone most accurately distinguishes pituitary from ectopic ACTH secretion. Surgical resection of tumor is the optimal treatment for all forms of Cushing's syndrome; bilateral adrenalectomy, medical treatment, or radiotherapy are sought in inoperable or recurrent cases. The medical treatment of choice is ketoconazole. The prognosis is better for Cushing's disease and benign adrenal causes of Cushing's syndrome than adrenocortical cancer and malignant ACTH-producing tumors.

© 2005 Elsevier Inc. All rights reserved.

Cushing's syndrome results from sustained pathologic hypercortisolism. It is caused by excessive cortisol secretion by adrenal tumors (15%) or by excessive corticotropin (ACTH) secretion from pituitary (Cushing's disease, 70%) or nonpituitary tumors (ectopic ACTH secretion, 15%), which increases cortisol production. It is a rare disorder, with an annual incidence of 2.5 cases per million inhabitants in Denmark.¹

Requests for reprints should be addressed to Lynnette K. Nieman, MD, Building 10, CRC, 1 East, Rm 1-3140, 10 Center Dr, MSC 1109, Bethesda MD 20892-1109.

E-mail address: NiemanL@nih.gov.

Establishing the diagnosis of Cushing's syndrome

Clinical features

The diagnosis of Cushing's syndrome often cannot be made on clinical grounds, because no single pattern of symptoms is seen in all patients (Table 1). The most characteristic features (increased supraclavicular fat, proximal muscle weakness, and purple striae wider than 1 cm) occur in a minority.

Clinical and laboratory features of Cushing's syndrome overlap with those of common entities that comprise pseudo-Cushing states including alcoholism, anxiety, depression, inadequately controlled diabetes, and morbid obesity. The dilemma is to identify patients most likely to have Cushing's

Table 1 Frequency of clinical signs and symptoms of Cushing's syndrome*

Sign	Percentage of individuals
Decreased libido	91%-100%
Facial rounding ("moon faces")	
Obesity	
Impaired glucose tolerance/diabetes	
Menstrual changes	
Hirsutism	
Striae	
Muscle weakness	
Osteopenia/osteoporosis/fractures	
Psychiatric disturbances (especially lethargy, depression)	
Atherosclerosis	51%-70%
Easy bruising	
Impaired wound healing	
Headaches	
Backache	
Recurrent infections	
Edema	
Hypokalemic alkalosis	
Acne	
Hair loss	

*Modified from: Nieman LK. Diagnostic tests for Cushing's syndrome. *Ann N Y Acad Sci.* 2002;970:112-118, with permission.

syndrome. Screening is appropriate in hirsute women and poorly controlled diabetic patients, because up to 2% of these populations have Cushing's syndrome.²⁻⁴ It is reasonable to screen patients with unusual features for their age (eg, non-traumatic fracture, hypertension, or cutaneous atrophy in young individuals), as well as patients who accrue additional Cushingoid features over time.

Screening tests

Measurement of 24-hour urine cortisol (urinary free cortisol) with high-performance liquid chromatography, gas chromatography coupled with mass spectrometry, or tandem mass spectrometry is currently the gold standard for verification of sustained endogenous hypercortisolemia (Figure 1). To exclude periodic hypercortisolism, 3 or more samples should be obtained, with creatinine measurement to assess completeness of the collection. Approximately 100% of patients with Cushing's syndrome have elevated values.⁵⁻⁸ False-negative results occur in periodic Cushing's syndrome and with glomerular filtration rates less than 30 mL/min.⁹ The specificity of the test is as low as 81% in healthy persons.⁵⁻⁸ False-positive results occur in pseudo-Cushing states, sleep apnea, polycystic ovary syndrome, familial glucocorticoid resistance, and hyperthyroidism.^{6,10,11}

Increased midnight plasma and salivary cortisol concentrations distinguish pseudo-Cushing states from Cushing's syndrome with 95% diagnostic accuracy.^{5,8,12-15} Salivary cortisol is simpler to obtain,^{5,12-15} but needs additional validation of

diagnostic criteria. Both tests may have falsely abnormal results in those who do not usually sleep at night.

The 1-mg overnight dexamethasone suppression test (DST) exploits loss of sensitivity to glucocorticoid feedback.¹⁰ With a cutoff point for cortisol suppression of less than 5 $\mu\text{g/dL}$, the sensitivity was 95% to 98%.^{16,17} However, reports that 7 of 104 patients with Cushing's disease suppressed less than 2.0 $\mu\text{g/dL}$ ^{16,18} suggests that Cushing's syndrome cannot be excluded by "complete" suppression. In healthy subjects, the specificity was 87%.^{16,17} False-positive results occur in 30% to 58% of patients with depression, schizophrenia, Alzheimer's dementia, obsessive compulsive disorder, or alcoholism (during acute alcohol withdrawal)¹⁹ and are seen in the context of old age, weight loss, sleep deprivation, malabsorption, elevated corticosteroid-binding globulin, or medications that enhance dexamethasone clearance. Thus, Cushing's syndrome may be diagnosed with certainty only when DST cortisol values are greater than 14.3 $\mu\text{g/dL}$ (395 nmol/L).²⁰ The 2-mg 2-day DST has better diagnostic accuracy than the 1-mg test (~98%), but only if serum cortisol end points are used.¹⁰

The dexamethasone-corticotropin-releasing hormone (CRH) stimulation test distinguishes pseudo-Cushing syndrome from Cushing's syndrome with approximately 100% diagnostic accuracy,²¹ but it is expensive and cumbersome.

Differential diagnosis of Cushing's syndrome

Identifying ACTH-dependent versus ACTH-independent hypercortisolism

Hypercortisolism suppresses normal corticotrope ACTH secretion so that plasma ACTH levels are low (<5 pg/mL; 1.1

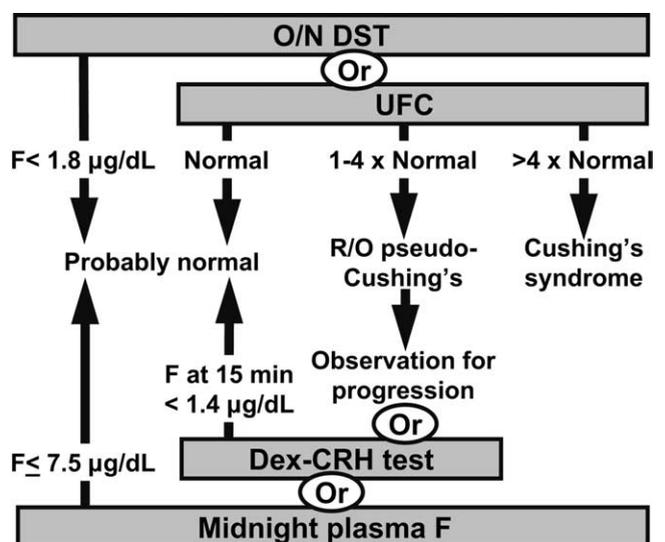

Figure 1 An algorithm for establishing the diagnosis of Cushing's syndrome. To calculate values in SI units (nmol/L) multiply by 27.59. O/N DST = overnight 1-mg dexamethasone suppression test; UFC = urinary free cortisol; F = cortisol; R/O = rule out; Dex-CRH = dexamethasone-corticotropin-releasing hormone test.

Table 2 Imaging modalities used in patients with Cushing's syndrome

	CT	MRI	Scintigraphy
Adrenal glands	Best modality Primary adrenal disorders: Inhomogeneous mass >10 HU with atrophic adjacent and contralateral tissue suggests functioning tumor; bilateral disorders show small (PPNAD) or large (MMAD) nodules ± hyperplasia. ACTH excess causes hyperplasia, superimposed nodules in 10%-15% of patients with Cushing's disease.	Adjunctive use for distinguishing adrenal adenoma from nonfunctioning or metastatic tumors.	[¹³¹ I]-6-iodomethyl norcholesterol (NP-59): Unilateral uptake indicates functioning adenoma; bilateral uptake indicates hyperplasia; no uptake indicates nonfunctional tumor or carcinoma.
Pituitary gland	CT not indicated	T1-weighted spin echo with gadolinium contrast is best modality. Spoiled gradient recalled acquisition technique improves sensitivity (40%-80%). Hypointense intrasellar masses <6 mm are present in 10% of healthy individuals. Microadenomas (<1 cm) are more common than macroadenomas (>1 cm).	Not indicated
Ectopic ACTH-secreting tumor	Indicated in all patients High resolution CT of chest (1- to 3-mm sections) and 1-cm sections in abdomen and neck may identify tumor.	Indicated in all patients Neuroendocrine tumors have high signal intensity on T2-weighted images.	[¹¹¹ In]-pentetreotide (OctreoScan) is a useful adjunctive modality and may prompt additional review of conventional CT and MRI.

CT = computed tomography; MRI = magnetic resonance imaging; PPNAD = primary pigmented nodular adrenocortical disease; MMAD = massive macronodular adrenocortical disease; ACTH = corticotropin.

pmol/L) in patients with primary adrenal disorders and are inappropriately normal or high (>10 pg/mL) in patients with tumoral ACTH production, using a sensitive immunoradiometric assay with a detection limit of 2 to 5 pg/mL. There is very little overlap.²²

Patients with primary adrenal disorders proceed to adrenal imaging. Computed tomography (CT) is the best modality because of its high structural resolution and the information derived from Hounsfield unit density measurements (Table 2). Unilateral tumors are most common and are equally likely to be benign or malignant; larger size, androgen and/or estrogen secretion,²³ aneuploidy, frequent mitoses, venous invasion, and abnormal gene expression suggest malignancy.²⁴

Rare bilateral adrenocortical diseases include primary pigmented nodular adrenocortical disease (PPNAD) and massive macronodular adrenocortical disease (MMAD).²⁵ PPNAD is associated with Carney's complex and protein kinase A germline mutations.²⁶ The adrenal glands contain multiple pigmented cortical nodules (<1 cm) with atrophic internodular cortex.²⁷ MMAD affects older adults and is

associated with the illicit expression of various G protein-coupled receptors.²⁸

Distinguishing causes of ACTH-dependent Cushing's syndrome

Plasma ACTH levels overlap significantly in ectopic ACTH secretion and Cushing's disease,^{22,29} and other tests are used to distinguish them (Figure 2).³⁰⁻³⁴ Pituitary magnetic resonance imaging (MRI) with administration of gadolinium contrast detects approximately 40% to 52% of corticotrope tumors.³⁵ It should be performed before bilateral inferior petrosal sinuses sampling (IPSS), which is not necessary if MRI and noninvasive tests indicate Cushing's disease. Cushing's disease is suggested when 8 mg of dexamethasone suppresses cortisol, when corticotropin-releasing hormone increases plasma cortisol or ACTH levels,^{30,31,36,37} or (for IPSS) when a sinus-to-peripheral vein plasma ACTH ratio is 2.0 or more before, or 3.0 or more after corticotropin-releasing hormone.^{32-34,38,39}

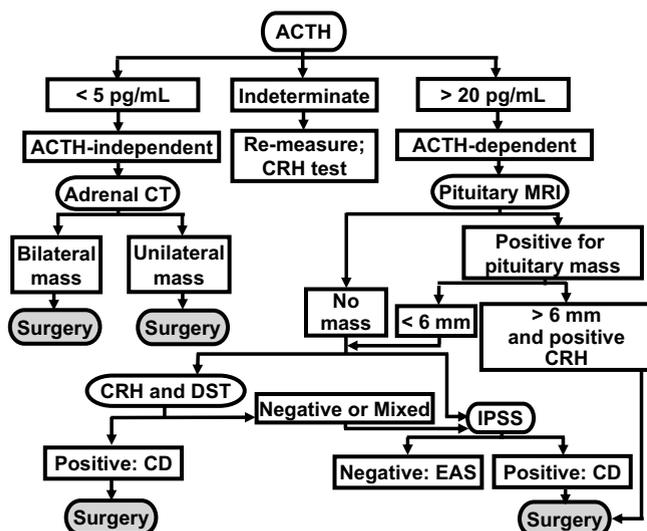

Figure 2 An algorithm for the differential diagnosis of Cushing's syndrome. ACTH = corticotropin; CT = computed tomography; CRH = corticotropin-releasing hormone; MRI = magnetic resonance imaging; NP-59 = [¹³¹I]-6-iodomethyl norcholesterol scintigraphy; DST = 8-mg dexamethasone suppression test; IPSS = bilateral inferior petrosal sampling; CD = Cushing's disease; EAS = ectopic ACTH secretion.

The best test, IPSS, has a sensitivity and specificity for Cushing's disease of approximately 94%.^{22,33,34,40-43} Its use is limited by the expertise necessary to perform it, the cost, and rare neurologic and thromboembolic complications. The sensitivity of the 8-mg DST for Cushing's disease is 81% to 82%, and the specificity is 67% to 79%,^{44,45} whereas the corticotropin-releasing hormone test has a sensitivity of 70% to 93% and a specificity of 88% to 100%.^{31,46,47}

Decision analysis showed that the 8-mg DST followed in selected cases by IPSS was a cost-effective approach.⁴⁸ However, the poor specificity of the 8-mg DST suggests that a corticotropin-releasing hormone test also should be performed. In 4 series, 98% of patients with positive results on both tests had Cushing's disease. However, 18% to 65% of patients with Cushing's disease lacked a response to one or both tests.^{30,36,40,49,50} Patients with any negative response would require IPSS.

CT and MRI of the neck, chest, and abdomen are the primary imaging studies to localize tumors that produce ACTH ectopically,⁵¹ including foregut carcinoids (pulmonary, thymus, pancreas), pheochromocytoma, poorly differentiated neuroendocrine tumors, small-cell lung cancer, and medullary thyroid cancer.⁵² Scintigraphy with [¹¹¹In]-pentetretotide (OctreoScan; Mallinckrodt, St. Louis, MO) is a useful confirmatory modality^{53,54} (Table 2).

Surgical treatment of Cushing's syndrome

Selective surgical excision of tumors producing ACTH or cortisol is the optimal treatment of Cushing's syndrome

because it spares normal adjacent structures, and effects immediate remission and eventual recovery of normal adrenal function.

Worldwide, transsphenoidal resection for Cushing's disease has immediate postoperative cure rates of 78% to 97%,⁵⁵⁻⁵⁹ with the best results obtained for microadenomas that are visualized by experienced neurosurgeons. Because macroadenomas may invade dura or bone, remission rates are lower, 50% to 80%.⁶⁰

Unilateral resection is indicated for adrenal adenomas, whereas bilateral resection is needed for PPNAD or MMAD. Laparoscopic adrenalectomy, the procedure of choice for benign tumors, has less morbidity than laparotomy.^{61,62}

Complete surgical resection of adrenal carcinoma may be achieved, but metastases to lymph nodes (68%), lungs (71%), liver (42%), and/or bone (26%) are common^{63,64}; gross resection is possible in less than half.⁶⁵⁻⁶⁹ Despite this, tumor debulking should be performed by staging laparotomy.^{70,71} The effectiveness of adjuvant therapy is not established.

Resection of nonpituitary ACTH-secreting tumors should be attempted using a cancer-staging procedure.⁷² Bilateral adrenalectomy is useful if medical treatment fails.

Postoperative considerations

Successful surgery results in hypocortisolism because the normal corticotrope is suppressed. Postoperative morning plasma cortisol levels, urinary free cortisol, the cortisol response to the 1-mg DST or the ACTH, and/or cortisol response to corticotropin-releasing hormone evaluate remission and may predict recurrence.^{59,73-80} Although there is no consensus on criteria, curative surgery is most likely with lowest cortisol and urinary free cortisol values.^{59,74-76,80} An abnormal postoperative 1-mg DST result may identify residual tumor.^{73,81} Remission nearly always persists after resection of benign adrenal tumor(s), but not with other causes of Cushing's syndrome.

After adrenal-sparing curative surgery, glucocorticoid replacement is required (we recommend hydrocortisone at 12-15 mg/m²) until pituitary-adrenal function recovers. This may take 2 years,⁷⁵ especially after resection of adrenal adenomas. Basal and ACTH-stimulated cortisol values gauge whether glucocorticoid replacement can be discontinued. Patients with bilateral adrenalectomy require lifelong glucocorticoid and mineralocorticoid (fludrocortisone, 0.5-0.2 mg daily) replacement. All patients need education regarding modification of glucocorticoid doses during illness and physiologic stressors.

Other treatment modalities for Cushing's disease

External beam radiotherapy to a pituitary tumor can be given either in conventional fractionated doses (with Co-

balt-60- or linear accelerator-based units) or with stereotactic modalities (radiosurgery/radiotherapy, with linear accelerator-based or gamma-knife units) that accurately deliver higher doses of radiation in one or a few settings.⁸² The latter techniques may have fewer complications of panhypopituitarism and visual loss, although more experience is needed to ascertain this.⁸³ When used as initial treatment in children the remission rate was 85%.⁸⁴ Radiotherapy provides remission in 45% to 100% of patients with persistent hypercortisolism after transsphenoidal resection.^{83,85-89}

Bilateral adrenalectomy provides immediate control of hypercortisolism but carries up to 47% risk of Nelson's syndrome.⁹⁰

Medical treatment of Cushing's syndrome

Although the primary therapy for Cushing's syndrome is surgical, medical treatment often is required preoperatively or if surgery is not feasible. It should be considered before bilateral adrenalectomy for severe Cushing's syndrome to improve tissue healing and is used after radiotherapy until hypercortisolism remits. Medical agents include glucocorticoid receptor antagonists and compounds that modulate ACTH release or inhibit steroidogenesis. Ketoconazole is used most commonly because of its effectiveness as monotherapy and favorable side-effect profile. Serum hepatic aminotransferase levels increase in 5% to 10% of patients, and serious hepatic impairment occurs in 1 of 15 000 patients.⁹¹ The side effects and therapeutic strategies for other agents, including metyrapone (currently difficult to obtain), aminoglutethimide, and mitotane, have been reviewed recently.⁹²

Prognosis and survival

Hypercortisolism engenders visceral obesity, insulin resistance, and dyslipidemia.⁸⁷ Hypertension, hypercoagulability, and ventricular morphologic and functional abnormalities increase cardiovascular risk, and persist up to 5 years after resolution of hypercortisolism.^{74,93,94} These complications should be treated aggressively. Treatment should be considered also for osteoporosis, psychiatric disease, growth hormone deficiency, hypogonadism, and hypothyroidism.⁷⁴

Worldwide, the standardized mortality ratio of Cushing's disease and adrenal adenoma ranges from 0.98 to 3.80.^{1,59,95,96} Cardiovascular disease is mainly responsible for increased mortality (standardized mortality ratio = 3.95-5.00).^{1,96} Patients with adrenal cancer have a 5-year survival rate of 20% to 58%.⁹⁷⁻⁹⁹

The prognosis of patients with ectopic ACTH secretion depends on the underlying tumor. Nonpulmonary neuroendocrine tumors or small-cell lung cancer carry an ominous

prognosis,^{22,100} whereas pulmonary carcinoids have a better prognosis.⁷²

References

1. Lindholm J, Juul S, Jorgensen JO, et al. Incidence and late prognosis of Cushing's syndrome: a population-based study. *J Clin Endocrinol Metab.* 2001;86:117-123.
2. Catargi B, Rigalleau V, Poussin A, et al. Occult Cushing's syndrome in type-2 diabetes. *J Clin Endocrinol Metab.* 2003;88:5808-5813.
3. Glinborg D, Henriksen JE, Andersen M, et al. The prevalence of endocrine diseases and abnormal glucose tolerance tests in 340 Caucasian, premenopausal women with hirsutism as referral diagnosis. Presented at: ENDO 2004; June 16-19, 2004; New Orleans, LA.
4. Bals-Pratsch M, Hanker JP, Hellhammer DH, Ludecke DK, Schlegel W, Schneider HP. Intermittent Cushing's disease in hirsute women. *Horm Metab Res.* 1996;28:105-110.
5. Putignano P, Toja P, Dubini A, Giraldi FP, Corsello SM, Cavagnini F. Midnight salivary cortisol versus urinary free and midnight serum cortisol as screening tests for Cushing's syndrome. *J Clin Endocrinol Metab.* 2003;88:4153-4157.
6. Boscaro M, Barzon L, Sonino N. The diagnosis of Cushing's syndrome: atypical presentations and laboratory shortcomings. *Arch Intern Med.* 2000;160:3045-3053.
7. Corcuff JB, Tabarin A, Rashed M, Duclos M, Roger P, Ducassou D. Overnight urinary free cortisol determination: a screening test for the diagnosis of Cushing's syndrome. *Clin Endocrinol.* 1998;48:503-508.
8. Papanicolaou DA, Yanovski JA, Cutler GBJ, Chrousos GP, Nieman LK. A single midnight serum cortisol measurement distinguishes Cushing's syndrome from pseudo-Cushing states. *J Clin Endocrinol Metab.* 1998;83:1163-1167.
9. Ayala AR, Ilias I, Nieman LK. The spectrum effect in the evaluation of Cushing syndrome. *Curr Opin Endocrinol Diab.* 2003;10:272-276.
10. Newell-Price J, Trainer P, Besser M, Grossman A. The diagnosis and differential diagnosis of Cushing's syndrome and pseudo-Cushing's states. *Endocr Rev.* 1998;19:647-672.
11. Nieman LK. Diagnostic tests for Cushing's syndrome. *Ann N Y Acad Sci.* 2002;970:112-118.
12. Papanicolaou DA, Mullen N, Kyrou I, Nieman LK. Nighttime salivary cortisol: a useful test for the diagnosis of Cushing's syndrome. *J Clin Endocrinol Metab.* 2002;87:4515-4521.
13. Castro M, Elias PC, Martinelli CE Jr., Antonini SR, Santiago L, Moreira AC. Salivary cortisol as a tool for physiological studies and diagnostic strategies. *Braz J Med Biol Res.* 2000;33:1171-1175.
14. Martinelli CE Jr., Sader SL, Oliveira EB, Daneluzzi JC, Moreira AC. Salivary cortisol for screening of Cushing's syndrome in children. *Clin Endocrinol (Oxf).* 1999;51:67-71.
15. Raff H, Raff JL, Findling JW. Late-night salivary cortisol as a screening test for Cushing's syndrome. *J Clin Endocrinol Metab.* 1998;83:2681-2686.
16. Wood PJ, Barth JH, Freedman DB, Perry L, Sheridan B. Evidence for the low dose dexamethasone suppression test to screen for Cushing's syndrome—recommendations for a protocol for biochemistry laboratories. *Ann Clin Biochem.* 1997;34(Pt 3):222-229.
17. Barrou Z, Guiban D, Maroufi A, et al. Overnight dexamethasone suppression test: comparison of plasma and salivary cortisol measurement for the screening of Cushing's syndrome. *Eur J Endocrinol.* 1996;134:93-96.
18. Findling JW, Raff H, Aron DC. The low-dose dexamethasone suppression test: a reevaluation in patients with Cushing's syndrome. *J Clin Endocrinol Metab.* 2004;89:1222-1226.
19. Nierenberg AA, Feinstein AR. How to evaluate a diagnostic marker test. Lessons from the rise and fall of dexamethasone suppression test. *JAMA.* 1988;259:1699-1702.

20. Gorges R, Knappe G, Gerl H, Ventz M, Stahl F. Diagnosis of Cushing's syndrome: re-evaluation of midnight plasma cortisol vs urinary free cortisol and low-dose dexamethasone suppression test in a large patient group. *J Endocrinol Invest.* 1999;22:241-249.
21. Yanovski JA, Cutler GBJ, Chrousos GP, Nieman LK. Corticotropin-releasing hormone stimulation following low-dose dexamethasone administration: a new test to distinguish Cushing's syndrome from pseudo-Cushing's states. *JAMA.* 1993;269:2232-2238.
22. Invitti C, Giraldi FP, de Martin M, Cavagnini F. Diagnosis and management of Cushing's syndrome: results of an Italian multicentre study. Study Group of the Italian Society of Endocrinology on the Pathophysiology of the Hypothalamic-Pituitary-Adrenal Axis. *J Clin Endocrinol Metab.* 1999;84:440-448.
23. Go H, Takeda M, Imai T, Komeyama T, Nishiyama T, Morishita H. Laparoscopic adrenalectomy for Cushing's syndrome: comparison with primary aldosteronism. *Surgery.* 1995;117:11-17.
24. Kanauchi H, Wada N, Ginzinger DG, et al. Diagnostic and prognostic value of fas and telomeric-repeat binding factor-1 genes in adrenal tumors. *J Clin Endocrinol Metab.* 2003;88:3690-3693.
25. Stratakis CA, Kirschner LS. Clinical and genetic analysis of primary bilateral adrenal diseases (micro- and macronodular disease) leading to Cushing syndrome. *Horm Metab Res.* 1998;30:456-463.
26. Stergiopoulos SG, Stratakis CA. Human tumors associated with Carney complex and germline PRKAR1A mutations: a protein kinase A disease! *FEBS Lett.* 2003;546:59-64.
27. Travis WD, Tsokos M, Doppman JL, et al. Primary pigmented nodular adrenocortical disease. A light and electron microscopic study of eight cases. *Am J Surg Pathol.* 1989;13:921-930.
28. Bourdeau I, Stratakis CA. Cyclic AMP-dependent signaling aberrations in macronodular adrenal disease. *Ann N Y Acad Sci.* 2002;968:240-255.
29. Magiakou MA, Mastorakos G, Oldfield EH, et al. Cushing's syndrome in children and adolescents—presentation, diagnosis, and therapy. *N Engl J Med.* 1994;331:629-636.
30. Hermus AR, Pieters GF, Pesman GJ, Smals AG, Benraad TJ, Kloppenborg PW. The corticotropin-releasing-hormone test versus the high-dose dexamethasone test in the differential diagnosis of Cushing's syndrome. *Lancet.* 1986;2:540-544.
31. Nieman LK, Oldfield EH, Wesley R, Chrousos GP, Loriaux DL, Cutler GB Jr. A simplified morning ovine corticotropin-releasing hormone stimulation test for the differential diagnosis of adrenocorticotropin-dependent Cushing's syndrome. *J Clin Endocrinol Metab.* 1993;77:1308-1312.
32. Colao A, Faggiano A, Pivonello R, Giraldi FP, Cavagnini F, Lombardi G. Inferior petrosal sinus sampling in the differential diagnosis of Cushing's syndrome: results of an Italian multicenter study. *Eur J Endocrinol.* 2001;144:499-507.
33. Kaltsas GA, Giannulis MG, Newell-Price JD, et al. A critical analysis of the value of simultaneous inferior petrosal sinus sampling in Cushing's disease and the occult ectopic adrenocorticotropin syndrome. *J Clin Endocrinol Metab.* 1999;84:487-492.
34. Findling JW, Kehoe ME, Shaker JL, Raff H. Routine inferior petrosal sinus sampling in the differential diagnosis of adrenocorticotropin (ACTH)-dependent Cushing's syndrome: early recognition of the occult ectopic ACTH syndrome. *J Clin Endocrinol Metab.* 1991;73:408-413.
35. Buchfelder M, Nistor R, Fahlbusch R, Huk WJ. The accuracy of CT and MR evaluation of the sella turcica for detection of adrenocorticotropin hormone-secreting adenomas in Cushing disease. *AJNR Am J Neuroradiol.* 1993;14:1183-1190.
36. Reimondo G, Paccotti P, Minetto M, et al. The corticotrophin-releasing hormone test is the most reliable noninvasive method to differentiate pituitary from ectopic ACTH secretion in Cushing's syndrome. *Clin Endocrinol (Oxf).* 2003;58:718-724.
37. Giraldi FP, Invitti C, Cavagnini F. The corticotropin-releasing hormone test in the diagnosis of ACTH-dependent Cushing's syndrome: a reappraisal. *Clin Endocrinol (Oxf).* 2001;54:601-607.
38. Doppman JL, Oldfield E, Krudy AG, et al. Petrosal sinus sampling for Cushing syndrome: anatomical and technical considerations. Work in progress. *Radiology.* 1984;150:99-103.
39. Oldfield EH, Doppman JL, Nieman LK, et al. Petrosal sinus sampling with and without corticotropin-releasing hormone for the differential diagnosis of Cushing's syndrome. *N Engl J Med.* 1991;325:897-905.
40. Wiggam MI, Heaney AP, McIlrath EM, et al. Bilateral inferior petrosal sinus sampling in the differential diagnosis of adrenocorticotropin-dependent Cushing's syndrome: a comparison with other diagnostic tests. *J Clin Endocrinol Metab.* 2000;85:1525-1532.
41. Doppman JL, Chang R, Oldfield EH, Chrousos G, Stratakis CA, Nieman LK. The hypoplastic inferior petrosal sinus: a potential source of false-negative results in petrosal sampling for Cushing's disease. *J Clin Endocrinol Metab.* 1999;84:533-540.
42. Lopez J, Barcelo B, Lucas T, et al. Petrosal sinus sampling for diagnosis of Cushing's disease: evidence of false negative results. *Clin Endocrinol (Oxf).* 1996;45:147-156.
43. Findling JW, Raff H. Diagnosis and differential diagnosis of Cushing's syndrome. *Endocrinol Metab Clin North Am.* 2001;30:729-747.
44. Isidori AM, Kaltsas G, Mohammed S, et al. Discriminatory value of the low-dose dexamethasone suppression test in establishing the diagnosis and differential diagnosis of Cushing's syndrome. *J Clin Endocrinol Metab.* 2003;88:5299-5306.
45. Aron DC, Raff H, Findling JW. Effectiveness versus efficacy: the limited value in clinical practice of high dose dexamethasone suppression testing in the differential diagnosis of adrenocorticotropin-dependent Cushing's syndrome. *J Clin Endocrinol Metab.* 1997;82:1780-1785.
46. Dickstein G, DeBold CR, Gaitan D, et al. Plasma corticotropin and cortisol responses to ovine corticotropin-releasing hormone (CRH), arginine vasopressin (AVP), CRH plus AVP, and CRH plus metyrapone in patients with Cushing's disease. *J Clin Endocrinol Metab.* 1996;81:2934-2941.
47. Newell-Price J, Morris DG, Drake WM, et al. Optimal response criteria for the human CRH test in the differential diagnosis of ACTH-dependent Cushing's syndrome. *J Clin Endocrinol Metab.* 2002;87:1640-1645.
48. Midgette AS, Aron DC. High-dose dexamethasone suppression testing versus inferior petrosal sinus sampling in the differential diagnosis of adrenocorticotropin-dependent Cushing's syndrome: a decision analysis. *Am J Med Sci.* 1995;309:162-170.
49. Nieman LK, Chrousos GP, Oldfield EH, Avgerinos PC, Cutler GBJ, Loriaux DL. The ovine corticotropin-releasing hormone stimulation test and the dexamethasone suppression test in the differential diagnosis of Cushing's syndrome. *Ann Intern Med.* 1986;105:862-867.
50. Tabarin A, San Galli F, Dezou S, et al. The corticotropin-releasing factor test in the differential diagnosis of Cushing's syndrome: a comparison with the lysine-vasopressin test. *Acta Endocrinol (Copenh).* 1990;123:331-338.
51. Doppman JL, Nieman L, Miller DL, et al. Ectopic adrenocorticotropin hormone syndrome: localization studies in 28 patients. *Radiology.* 1989;172:115-124.
52. Boscaro M, Barzon L, Fallo F, Sonino N. Cushing's syndrome. *Lancet.* 2001;357:783-791.
53. Torpy DJ, Chen CC, Mullen N, et al. Lack of utility of (111)In-pentetreotide scintigraphy in localizing ectopic ACTH producing tumors: follow-up of 18 patients. *J Clin Endocrinol Metab.* 1999;84:1186-1192.
54. Tabarin A, Valli N, Chanson P, et al. Usefulness of somatostatin receptor scintigraphy in patients with occult ectopic adrenocorticotropin syndrome. *J Clin Endocrinol Metab.* 1999;84:1193-1202.
55. Hoybye C, Grenback E, Thoren M, et al. Transsphenoidal surgery in Cushing disease: 10 years of experience in 34 consecutive cases. *J Neurosurg.* 2004;100:634-638.
56. Inder WJ, Espiner EA, MacFarlane MR. Outcome from surgical management of secretory pituitary adenomas in Christchurch, New Zealand. *Intern Med J.* 2003;33:168-173.

57. Shimon I, Ram Z, Cohen ZR, Hadani M. Transsphenoidal surgery for Cushing's disease: endocrinological follow-up monitoring of 82 patients. *Neurosurgery*. 2002;51:57-61.
58. Chee GH, Mathias DB, James RA, Kendall-Taylor P. Transsphenoidal pituitary surgery in Cushing's disease: can we predict outcome? *Clin Endocrinol (Oxf)*. 2001;54:617-626.
59. Swearingen B, Biller BM, Barker FGN, et al. Long-term mortality after transsphenoidal surgery for Cushing disease. *Ann Intern Med*. 1999;130:821-824.
60. Norton JA, Li M, Gillary J, Le HN. Cushing's syndrome. *Curr Probl Surg*. 2001;38:488-545.
61. Michel LA, deCanniere L, Hamoir E, Hubens G, Meurisse M, Squiflet JP. Asymptomatic adrenal tumours criteria for endoscopic removal. *Eur J Surg*. 1999;165:767-771.
62. Wells SA Jr. The role of laparoscopic surgery in adrenal disease. *J Clin Endocrinol Metab*. 1998;83:3041-3043.
63. Ribeiro RC, Sandrini Neto R, Schell MJ, Lacerda L, Sambaio GA, Cat I. Adrenocortical carcinoma in children: a study of 40 cases. *J Clin Oncol*. 1990;8:67-74.
64. Kasperlik-Zaluska AA, Migdalska BM, Zgliczynski S, Makowska AM. Adrenal carcinoma: a clinical study and treatment results of 52 patients. *Cancer*. 1995;75:2587-2591.
65. Pommier RF, Brennan MF. An eleven-year experience with adrenocortical carcinoma. *Surgery*. 1992;112:963-970.
66. Schulick RD, Brennan MF. Long-term survival after complete resection and repeat resection in patients with adrenocortical carcinoma. *Ann Surg Oncol*. 1999;6:719-726.
67. Favia G, Lumachi F, D'Amico DF. Adrenocortical carcinoma: is prognosis different in nonfunctioning tumors? Results of surgical treatment in 31 patients. *World J Surg*. 2001;25:735-738.
68. Ahlman H, Jansson S, Wangberg B, et al. Adrenocortical carcinoma—diagnostic and therapeutical implications. *Eur J Surg*. 1993;159:149-158.
69. Cohn K, Gottesman L, Brennan M. Adrenocortical carcinoma. *Surgery*. 1986;100:1170-1177.
70. Jensen JC, Pass HI, Sindelar WF, Norton JA. Recurrent or metastatic disease in select patients with adrenocortical carcinoma. *Arch Surg*. 1991;126:457-461.
71. Allolio B, Hahner S, Weismann D, Fassnacht M. Management of adrenocortical carcinoma. *Clin Endocrinol*. 2004;60:273-287.
72. Aniszewski JP, Young WJ, Thompson GB, Grant CS, van Heerden JA. Cushing syndrome due to ectopic adrenocorticotrophic hormone secretion. *World J Surg*. 2001;25:934-940.
73. Chen JCT, Amar AP, Choi SH, Singer P, Couldwell WT, Weiss MH. Transsphenoidal microsurgical treatment of Cushing disease: postoperative assessment of surgical efficacy by application of an overnight low-dose dexamethasone suppression test. *J Neurosurg*. 2003;98:967-973.
74. Arnaldi G, Angeli A, Atkinson AB, et al. Diagnosis and complications of Cushing's syndrome: a consensus statement. *J Clin Endocrinol Metab*. 2003;88:5593-5602.
75. Rollin GA, Ferreira NP, Junges M, Gross JL, Czepielewski MA. Dynamics of serum cortisol levels after transsphenoidal surgery in a cohort of patients with Cushing's disease. *J Clin Endocrinol Metab*. 2004;89:1131-1139.
76. Simmons NE, Alden TD, Thorner MO, Laws ERJ. Serum cortisol response to transsphenoidal surgery for Cushing disease. *J Neurosurg*. 2001;95:1-8.
77. Sonino N, Zielesny M, Fava GA, Fallo F, Boscaro M. Risk factors and long-term outcome in pituitary-dependent Cushing's disease. *J Clin Endocrinol Metab*. 1996;81:2647-2652.
78. Yap LB, Turner HE, Adams CB, Wass JA. Undetectable postoperative cortisol does not always predict long-term remission in Cushing's disease: a single centre audit. *Clin Endocrinol (Oxf)*. 2002;56:25-31.
79. Barbetta L, Dall'Asta C, Tomei G, Locatelli M, Giovanelli M, Ambrosi B. Assessment of cure and recurrence after pituitary surgery for Cushing's disease. *Acta Neurochir (Wien)*. 2001;143:477-481.
80. Pereira AM, van Aken MO, van Dulken H, et al. Long-term predictive value of postsurgical cortisol concentrations for cure and risk of recurrence in Cushing's disease. *J Clin Endocrinol Metab*. 2003;88:5858-5864.
81. Oldfeld EH. Cushing disease. *J Neurosurg*. 2003;98:948-951; discussion 951.
82. Petrovich Z, Jozsef G, Yu C, Apuzzo ML. Radiotherapy and stereotactic radiosurgery for pituitary tumors. *Neurosurg Clin N Am*. 2003;14:147-166.
83. Hentschel SJ, McCutcheon IE. Stereotactic radiosurgery for Cushing disease. *Neurosurg Focus*. 2004;16:E5.
84. Sharpe GF, Kendall-Taylor P, Prescott RW, et al. Pituitary function following megavoltage therapy for Cushing's disease: long term follow up. *Clin Endocrinol (Oxf)*. 1985;22:169-177.
85. Howlett TA, Plowman PN, Wass JA, Rees LH, Jones AE, Besser GM. Megavoltage pituitary irradiation in the management of Cushing's disease and Nelson's syndrome: long-term follow-up. *Clin Endocrinol (Oxf)*. 1989;31:309-323.
86. Miller JW, Crapo L. The medical treatment of Cushing's syndrome. *Endocr Rev*. 1993;14:443-458.
87. Estrada J, Boronat M, Mielgo M, et al. The long-term outcome of pituitary irradiation after unsuccessful transsphenoidal surgery in Cushing's disease. *N Engl J Med*. 1997;336:172-177.
88. Storr HL, Isidori AM, Grossman AB, Savage MO. Prepubertal Cushing's disease is more common in males, with female predominance occurring after puberty. Presented at: ENDO 2003: 85th Annual Meeting of the American Endocrine Society, June 19-22, 2003; Philadelphia, PA. Abstract P2-384.
89. Sheehan JM, Vance ML, Sheehan JP, Ellegala DB, Laws ER. Radiosurgery for Cushing's disease after failed transsphenoidal surgery. *J Neurosurg*. 2000;93:738-742.
90. Pereira MA, Halpern A, Salgado LR, et al. A study of patients with Nelson's syndrome. *Clin Endocrinol (Oxf)*. 1998;49:533-539.
91. Lewis JH, Zimmerman HJ, Benson GD, Ishak KG. Hepatic injury associated with ketoconazole therapy: analysis of 33 cases. *Gastroenterology*. 1984;86:503-513.
92. Nieman LK. Medical therapy of Cushing's disease. *Pituitary*. 2002;5:77-82.
93. Muiesan ML, Lupia M, Salvetti M, et al. Left ventricular structural and functional characteristics in Cushing's syndrome. *J Am Coll Cardiol*. 2003;41:2275-2279.
94. Whitworth JA, Mangos GJ, Kelly JJ. Cushing, cortisol, and cardiovascular disease. *Hypertension*. 2000;36:912-916.
95. Pikkarainen L, Sane T, Reunanen A. The survival and well-being of patients treated for Cushing's syndrome. *J Intern Med*. 1999;245:463-468.
96. Etxabe J, Vazques JA. Morbidity and mortality in Cushing's syndrome: an epidemiologic approach. *Clin Endocrinol (Oxf)*. 1994;40:479-484.
97. Demeure MJ, Somberg LB. Functioning and nonfunctioning adrenocortical carcinoma: clinical presentation and therapeutic strategies. *Surg Clin North Am*. 1998;7:791-805.
98. Crucitti F, Bellantone R, Ferrante A, Boscherini M, Crucitti P. The Italian Registry for Adrenal Cortical Carcinoma: analysis of a multi-institutional series of 129 patients. The ACC Italian Registry Study Group. *Surgery*. 1996;119:161-170.
99. Khorram-Manesh A, Ahlman H, Jansson S, et al. Adrenocortical carcinoma: surgery and mitotane for treatment and steroid profiles for follow-up. *World J Surg*. 1998;22:605-611.
100. Jex RK, van Heerden JA, Carpenter PC, Grant CS. Ectopic ACTH syndrome. Diagnostic and therapeutic aspects. *Am J Surg*. 1985;149:276-282.